LOGIQ Fortis™ Demo Disc Guide

EXAM	IMAGE DESCRIPTION	IMAGE
Abdomen	C1-6-D B-Mode liver nodule image with Advanced SRI CINE	 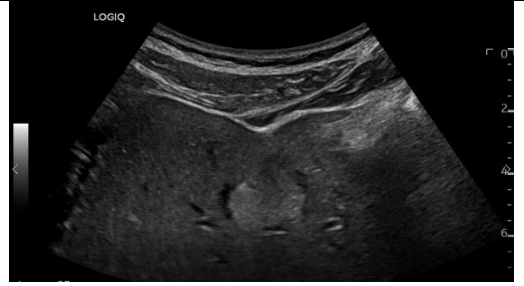 A B-mode ultrasound image of a liver nodule. The image shows a dark, irregularly shaped area within the liver parenchyma. The text "LOGIQ" is visible in the top left corner of the image area.
Abdomen	C1-6-D B-Mode with Advanced SRI image of the liver using CTO	 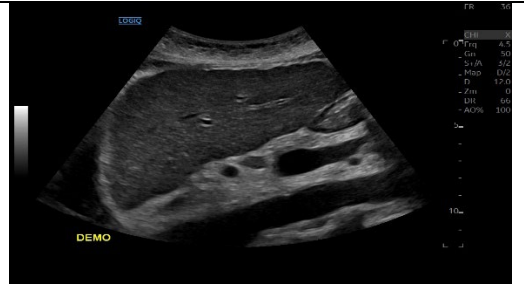 A B-mode ultrasound image of the liver. The image shows a large, dark, irregularly shaped area within the liver parenchyma. The text "LOGIQ" is visible in the top left corner of the image area, and "DEMO" is visible in the bottom left corner.
Abdomen	C3-10-D B-Mode with Advanced SRI image of the left kidney	 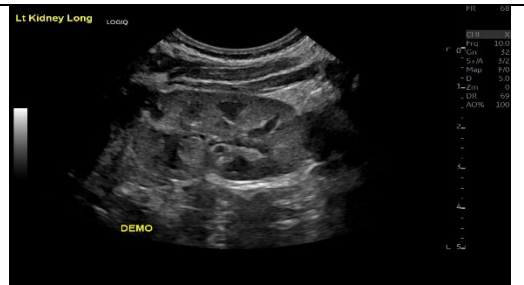 A B-mode ultrasound image of the left kidney. The image shows a dark, irregularly shaped area within the kidney parenchyma. The text "L1 Kidney Long" is visible in the top left corner of the image area, and "DEMO" is visible in the bottom left corner.
Abdomen	L2-9-D B-Mode with Advanced SRI CINE image of bowel	 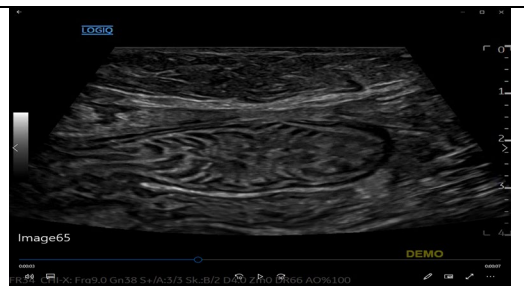 A B-mode ultrasound image of the bowel. The image shows a dark, irregularly shaped area within the bowel lumen. The text "Image65" is visible in the bottom left corner of the image area, and "DEMO" is visible in the bottom right corner.

LOGIQ Fortis, cSound and Radiantflow are registered Trademarks of the General Electric Company. The LOGIQ Fortis is designed for compatibility with most commercially available Ultrasound contrast agents. Availability of these agents is subject to government regulation and approval. Contrast imaging should be performed within the approved indications for use of the contrast.

JB19029XX

LOGIQ Fortis™ Demo Disc Guide

Abdomen	C2-9-D B-Mode Dual image of pancreas with and without Advanced SRI	
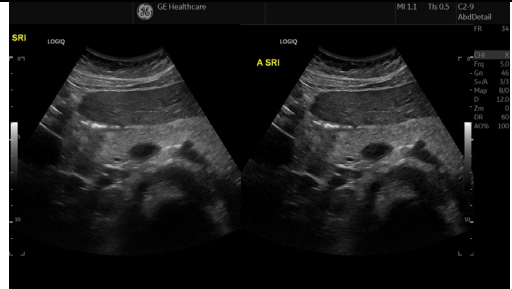

Abdomen	C2-9-D B-Mode CINE image of pancreas	
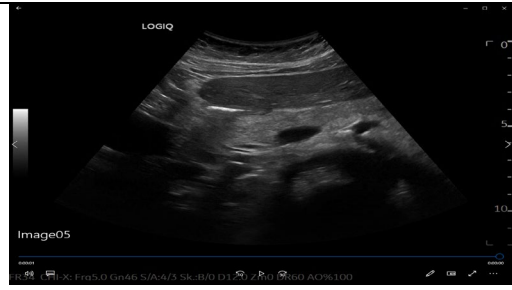

Abdomen	C1-6-D B-Flow with Advanced SRI Dual view CINE of Celiac trunk, Hepatic and Splenic arteries	
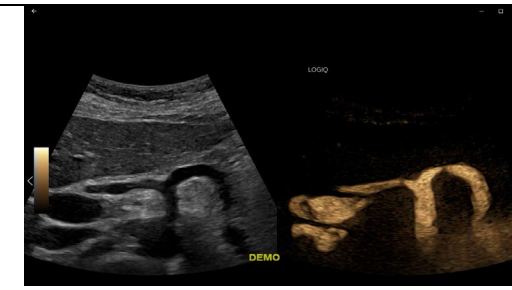

Abdomen	C2-9-D B-Mode with Advanced SRI CINE image of liver lesion and ascites	
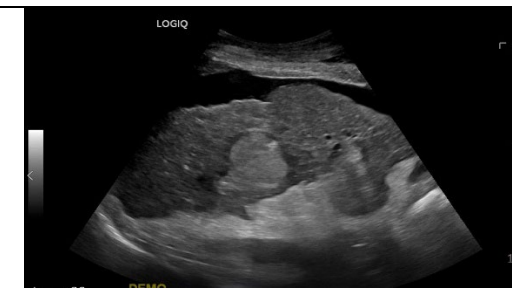

Abdomen	C1-6-D Hepatic Assistant image in simple Dual view visualization	

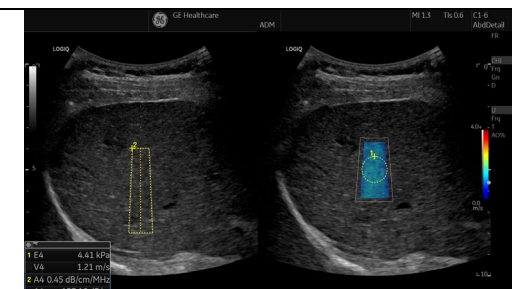

LOGIQ Fortis, cSound and Radiantflow are registered Trademarks of the General Electric Company
The LOGIQ Fortis is designed for compatibility with most commercially available Ultrasound contrast agents. Availability of these agents is subject to government regulation and approval. Contrast imaging should be performed within the approved indications for use of the contrast.
JB19029XX

LOGIQ Fortis™ Demo Disc Guide

Abdomen	C1-6-D B-Mode with Advanced SRI image of the liver using CTO	
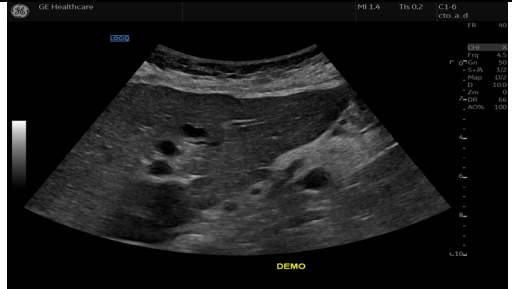

Abdomen	C3-10-D B-Mode with Advanced SRI image of the left kidney	
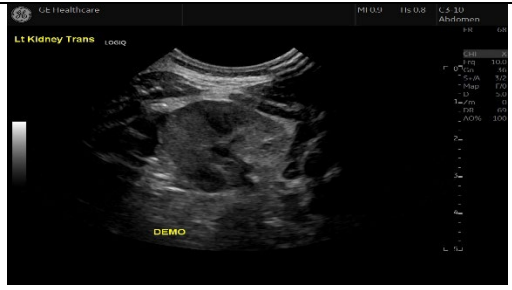

Abdomen	C1-6-D B-Mode with Advanced SRI liver with lesion	
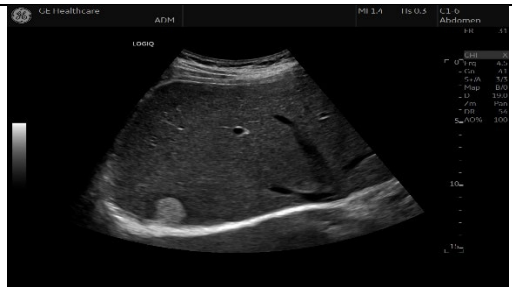

Abdomen	C2-9-D B-Mode with Advanced SRI CINE of Pancreas	
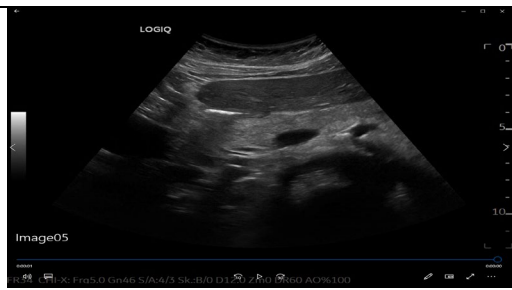

Abdomen	C1-6-D Dual view B-Flow with Advanced SRI CINE of Aorta	

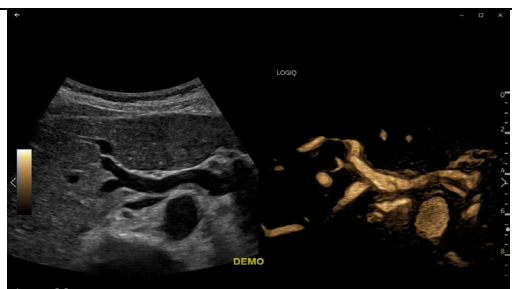

LOGIQ Fortis, cSound and Radiantflow are registered Trademarks of the General Electric Company. The LOGIQ Fortis is designed for compatibility with most commercially available Ultrasound contrast agents. Availability of these agents is subject to government regulation and approval. Contrast imaging should be performed within the approved indications for use of the contrast.
JB19029XX

LOGIQ Fortis™ Demo Disc Guide

Abdomen	C2-9-D liver lesion with Color Flow CINE	
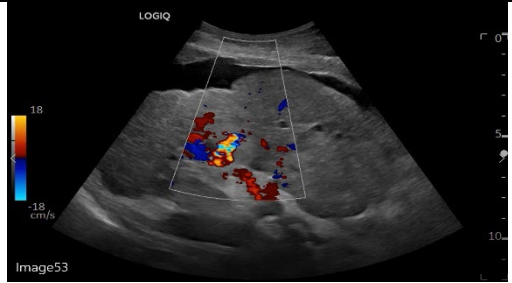

Abdomen	C1-6-D B-Mode liver Transjugular Intrahepatic Portosystemic Shunt (TIPS) CINE with CTO active	
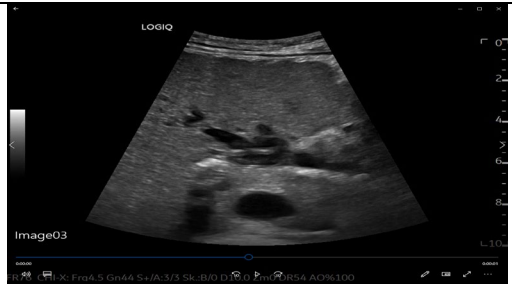

Abdomen	C1-6-D liver PW Doppler of TIPS	
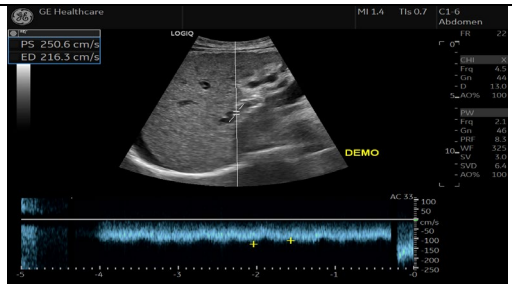

Abdomen	C3-10-D B-Mode with Advanced SRI kidney	
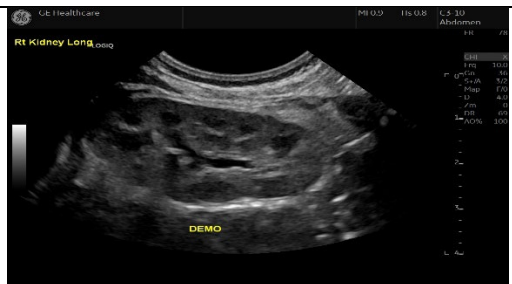

Abdomen	C2-9-D B-Mode with Advanced SRI left inferior abdomen with free fluid	

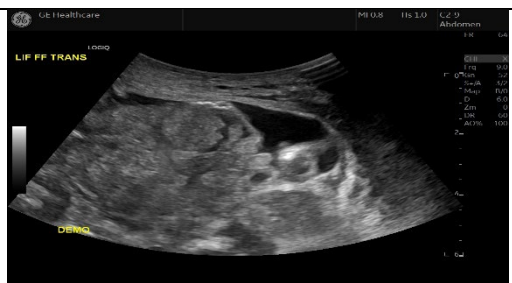

LOGIQ Fortis, cSound and Radiantflow are registered Trademarks of the General Electric Company. The LOGIQ Fortis is designed for compatibility with most commercially available Ultrasound contrast agents. Availability of these agents is subject to government regulation and approval. Contrast imaging should be performed within the approved indications for use of the contrast.
JB19029XX

LOGIQ Fortis™ Demo Disc Guide

Abdomen	C1-6-D B-Mode with Advanced SRI large Spleen using CTO	
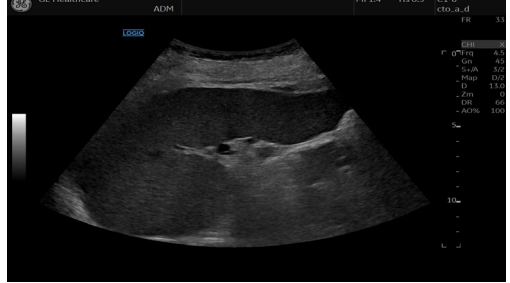

Abdomen	C1-6-D B-Mode with Advanced SRI CINE of the liver and gallbladder with ascites	
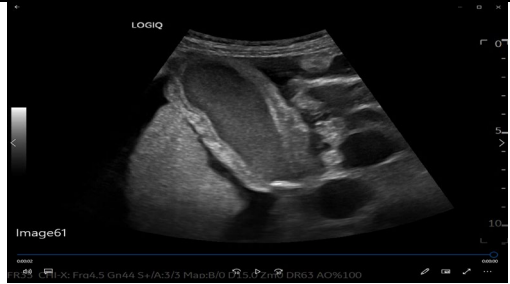

Abdomen	C1-6-D B-Flow with Advanced SRI CINE of Celiac Artery Trunk	
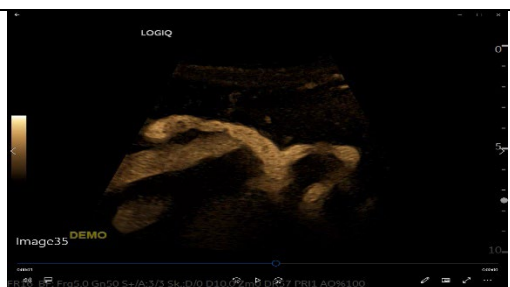

Abdomen	C3-10-D B-Mode with Advanced SRI of right kidney	
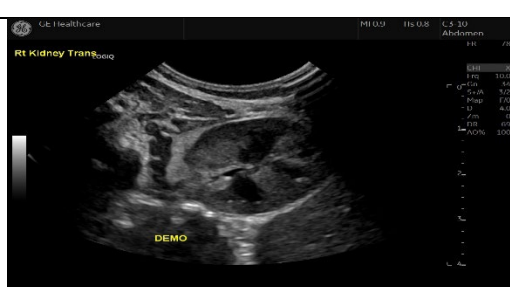

Abdomen	C1-6-D B-Mode CINE liver	

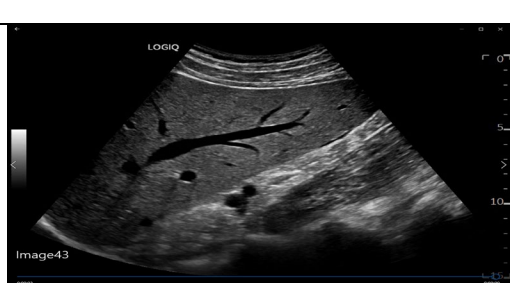

LOGIQ Fortis, cSound and Radiant^{flow} are registered Trademarks of the General Electric Company
The LOGIQ Fortis is designed for compatibility with most commercially available Ultrasound contrast
agents. Availability of these agents is subject to government regulation and approval. Contrast
imaging should be performed within the approved indications for use of the contrast.
JB19029XX

LOGIQ Fortis™ Demo Disc Guide

Abdomen	C2-9-D Hybrid B-Flow with Advanced SRI CINE of right kidney	
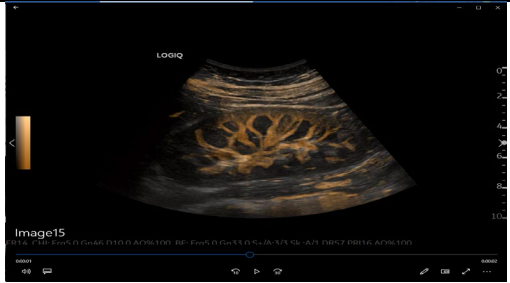

Abdomen	C2-9-D B-Mode with Advanced SRI CINE of gallbladder stones with CTO active	
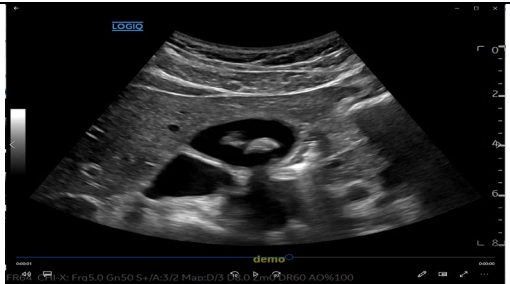

Abdomen	C1-6-D B-Mode liver, Inferior vena cava and aorta	
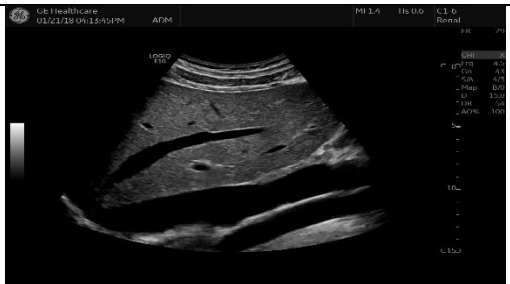

Abdomen	C2-9-D Hybrid B-Flow with Advanced SRI CINE capture of right kidney	
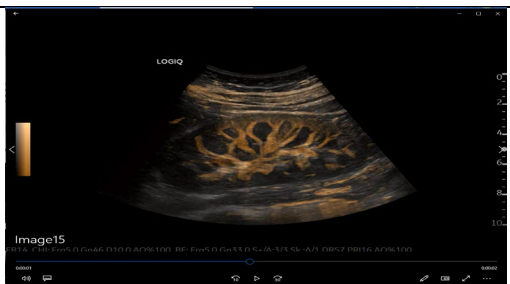

Abdomen	C1-6-D B-Mode with Advanced CINE of liver TIPS	

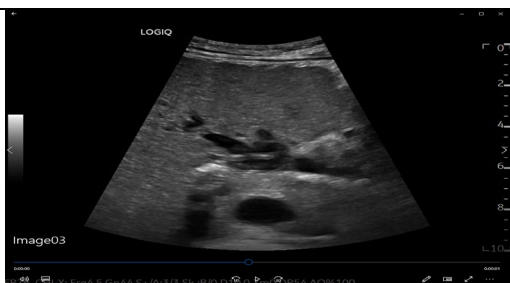

LOGIQ Fortis, cSound and Radiantflow are registered Trademarks of the General Electric Company. The LOGIQ Fortis is designed for compatibility with most commercially available Ultrasound contrast agents. Availability of these agents is subject to government regulation and approval. Contrast imaging should be performed within the approved indications for use of the contrast.
JB19029XX

LOGIQ Fortis™ Demo Disc Guide

Abdomen	C2-9-D B-Mode with Advanced SRI CINE of spleen	
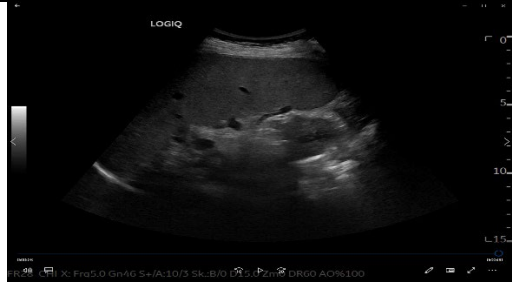

Abdomen	C2-9-D B-Mode CINE of spleen and left kidney demonstrating cSound™ architecture	
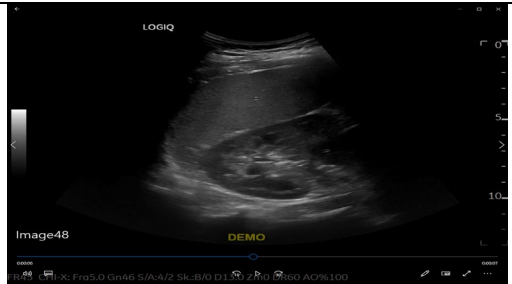

Abdomen	L2-9-D B-Mode with Advanced SRI CINE of bowel	
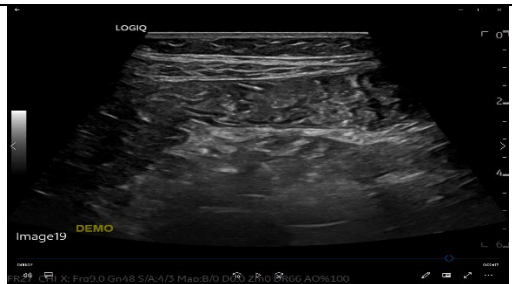

Abdomen	C1-6-D Microvascular Imaging (MVI) with Radiantflow™ of liver lesion	
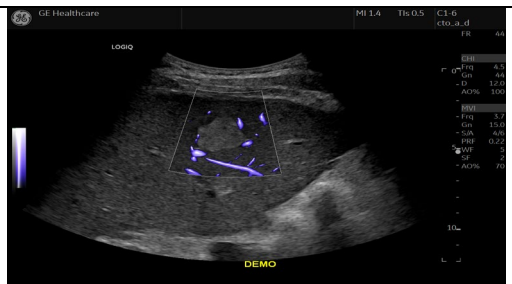

Abdomen	Bowel B-Mode CINE image L2-9-D	

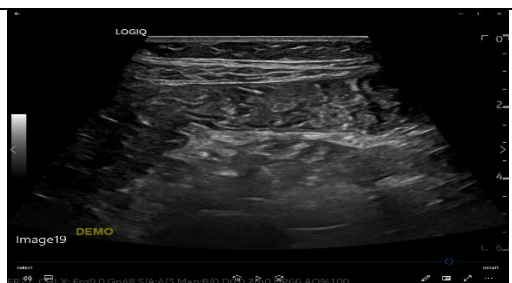

LOGIQ Fortis, cSound and Radiantflow are registered Trademarks of the General Electric Company. The LOGIQ Fortis is designed for compatibility with most commercially available Ultrasound contrast agents. Availability of these agents is subject to government regulation and approval. Contrast imaging should be performed within the approved indications for use of the contrast.
JB19029XX

LOGIQ Fortis™ Demo Disc Guide

Abdomen	C1-6-D B-Mode with Advanced SRI enlarged liver using 6Mhz showing image uniformity and penetration with cSound architecture	
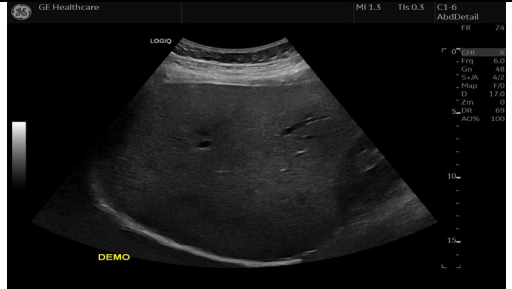

Abdomen	L2-9-D B-Mode image with Advanced SRI bowel with CTO active	
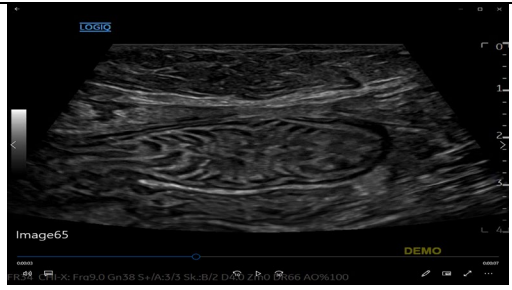

Abdomen	C2-9-D B-Flow with Advanced SRI CINE of Spleen	
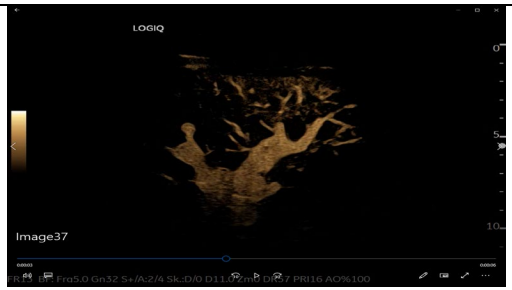

Abdomen	C2-9-D B-Flow with Advanced SRI CINE capture of Spleen	
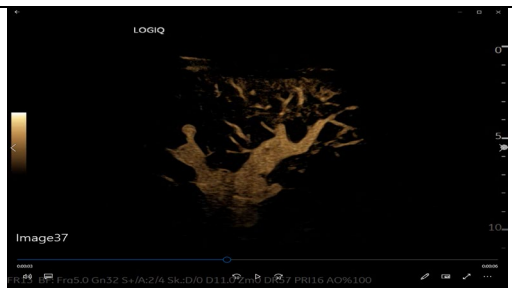

Abdomen	C2-9-D B-Flow with Advanced SRI CINE of Spleen	

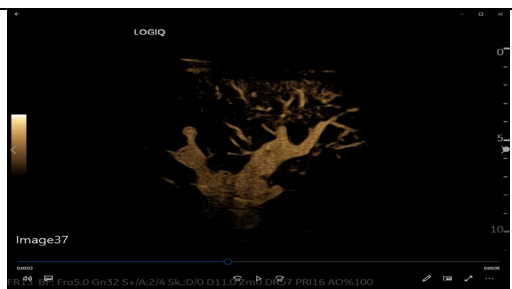

LOGIQ Fortis, cSound and Radiantflow are registered Trademarks of the General Electric Company. The LOGIQ Fortis is designed for compatibility with most commercially available Ultrasound contrast agents. Availability of these agents is subject to government regulation and approval. Contrast imaging should be performed within the approved indications for use of the contrast.
JB19029XX

LOGIQ Fortis™ Demo Disc Guide

Abdomen	C2-9-D B-Mode with Advanced SRI CINE in liver with CTO active	
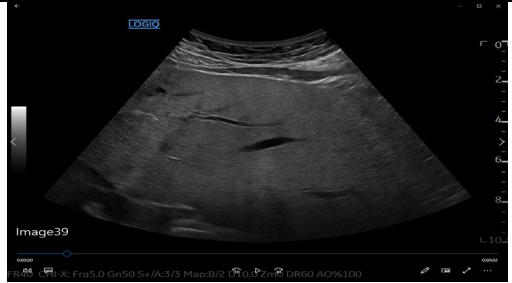

Abdomen	L2-9-D B-Mode with Advanced SRI CINE image of bowel with CTO active	
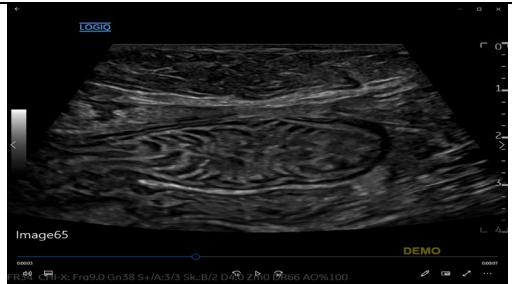

Abdomen	C2-9-D B-Mode with of Pancreas with Advanced SRI	
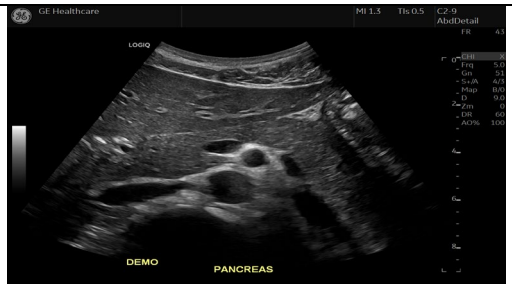

Abdomen	C1-6-D B-Flow with Advanced SRI Dual visualization of spleen CINE image	
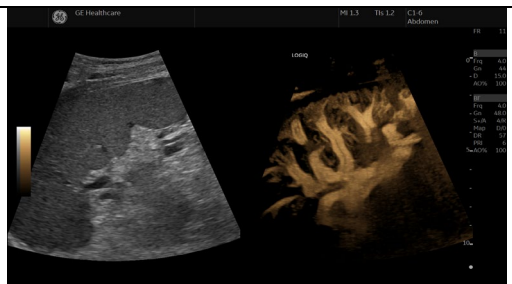

Abdomen	C1-6-D liver lesion B-Mode image with Advanced SRI	

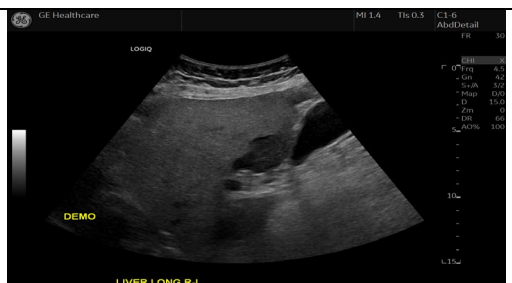

LOGIQ Fortis, cSound and Radiantflow are registered Trademarks of the General Electric Company. The LOGIQ Fortis is designed for compatibility with most commercially available Ultrasound contrast agents. Availability of these agents is subject to government regulation and approval. Contrast imaging should be performed within the approved indications for use of the contrast.
JB19029XX

LOGIQ Fortis™ Demo Disc Guide

Abdomen	C1-6-D B-Flow Dual visualization with Advanced SRI and CINE capture	
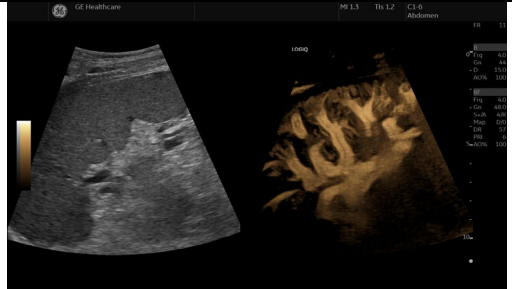

Abdomen	C2-9-D B-Mode CINE of liver using Advanced SRI and CTO active	
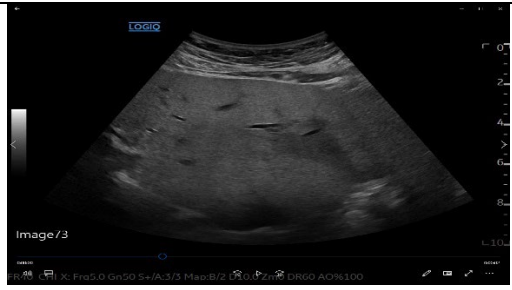

Abdomen	C2-9-D B-Mode with Advanced SRI aorta and left lobe of liver with CTO active	
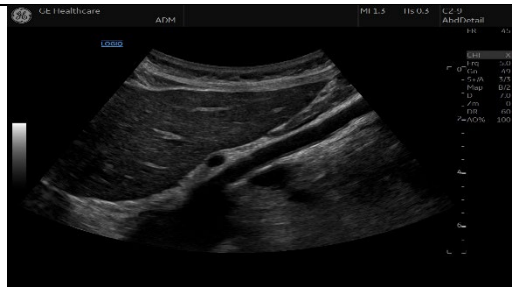

Abdomen	C1-6-D B-Flow with Advanced SRI Dual visualization Capture Recon of spleen	
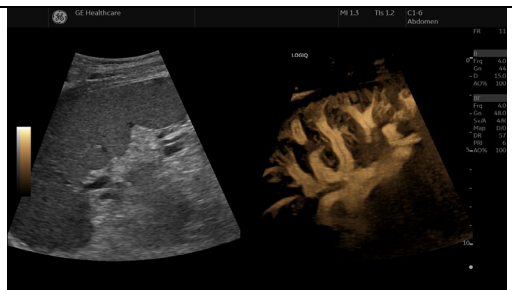

Abdomen	L2-9-D B-Mode virtual convex gallbladder	

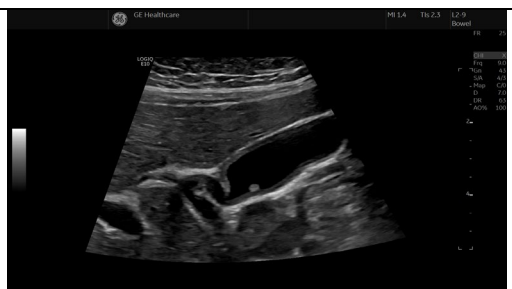

LOGIQ Fortis, cSound and Radiantflow are registered Trademarks of the General Electric Company. The LOGIQ Fortis is designed for compatibility with most commercially available Ultrasound contrast agents. Availability of these agents is subject to government regulation and approval. Contrast imaging should be performed within the approved indications for use of the contrast.

JB19029XX

LOGIQ Fortis™ Demo Disc Guide

Abdomen	C1-6-D B-Mode CINE gallbladder with sludge and ascites with Advanced SRI	
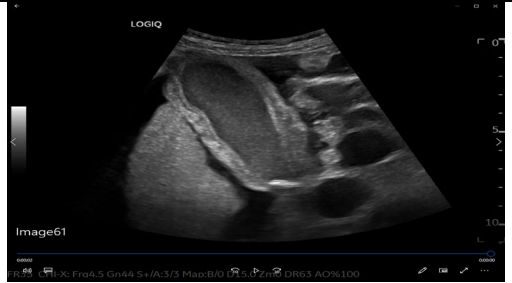

Abdomen	C2-9-D B-Mode with Advanced SRI CINE liver and IVC with CTO active	
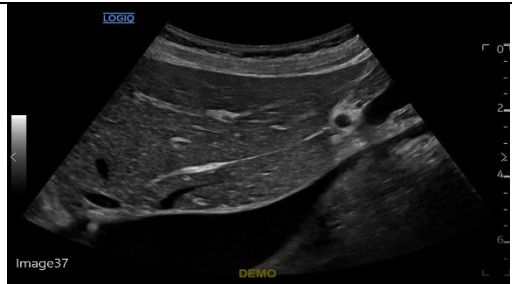

Abdomen	C1-6-D B-Mode with Advanced SRI of liver	
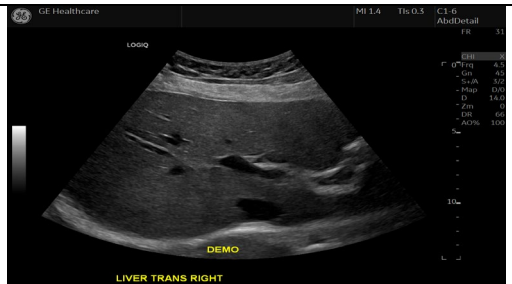

Abdomen	C2-9-D B-Mode with Advanced SRI of liver with Ascites	
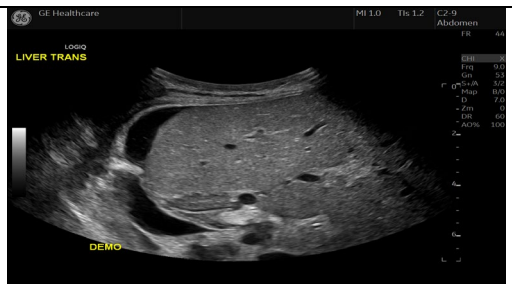

Abdomen	C1-6-D B-Mode with Advanced SRI of liver	

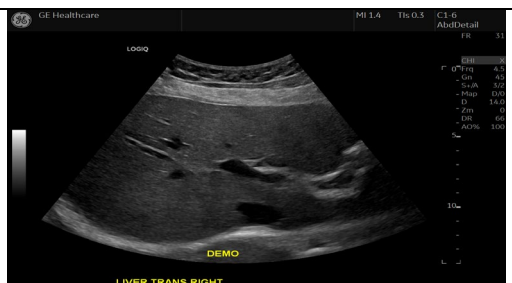

LOGIQ Fortis, cSound and Radiantflow are registered Trademarks of the General Electric Company. The LOGIQ Fortis is designed for compatibility with most commercially available Ultrasound contrast agents. Availability of these agents is subject to government regulation and approval. Contrast imaging should be performed within the approved indications for use of the contrast.

JB19029XX

LOGIQ Fortis™ Demo Disc Guide

Abdomen	C1-6-D bladder jets with Color Flow and Radiantflow™	
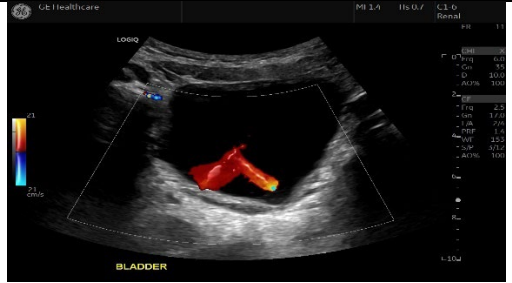

Abdomen	C1-6-D hepatic vein with Color Flow using Radiantflow and PW Doppler	
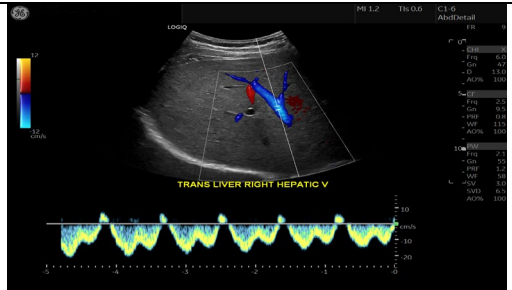

Abdomen	C1-6-D B-Mode liver hepatic veins with Advanced SRI	
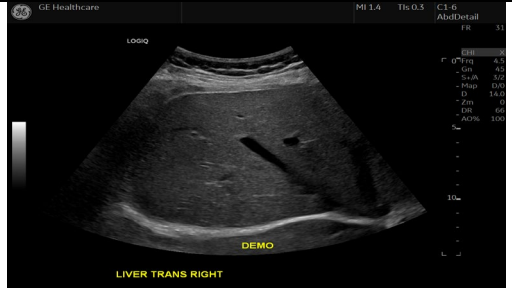

Abdomen	C1-6-D liver Ultrasound Guided Attenuation Parameter (UGAP) measurement in Dual visualization with Quality indicator map and Attenuation map	
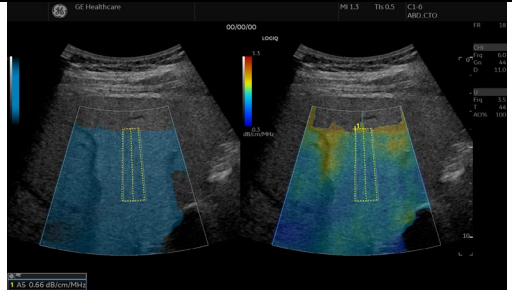

Abdomen	C1-6-D 2D Shear Wave measurement of liver in Dual view	

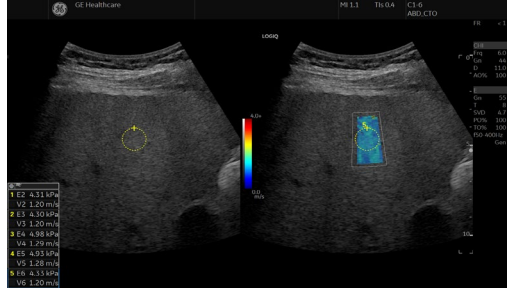

LOGIQ Fortis, cSound and Radiantflow are registered Trademarks of the General Electric Company. The LOGIQ Fortis is designed for compatibility with most commercially available Ultrasound contrast agents. Availability of these agents is subject to government regulation and approval. Contrast imaging should be performed within the approved indications for use of the contrast.

JB19029XX

LOGIQ Fortis™ Demo Disc Guide

Abdomen	C2-9-D B-Mode CINE with Advanced SRI liver/kidney interface	
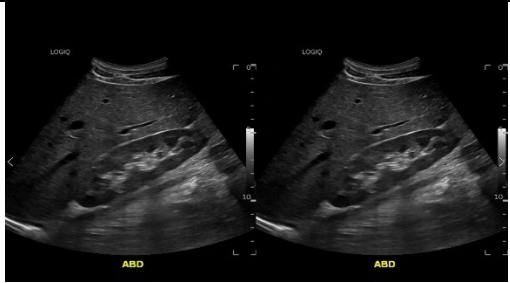

Abdomen	C1-6-D B-Mode with Advanced SRI urine filled bladder	
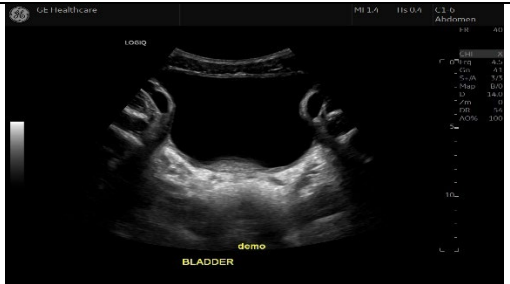

Abdomen	C2-9-D B-Mode with Advanced SRI liver	
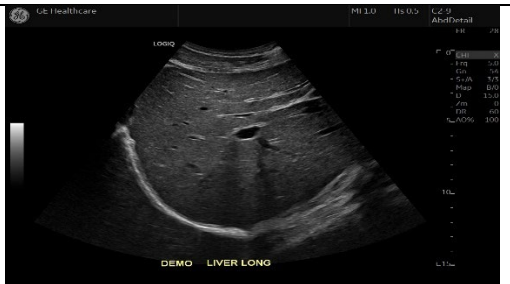

Abdomen	C1-6-D B-Mode with Advanced SRI gallbladder stone	
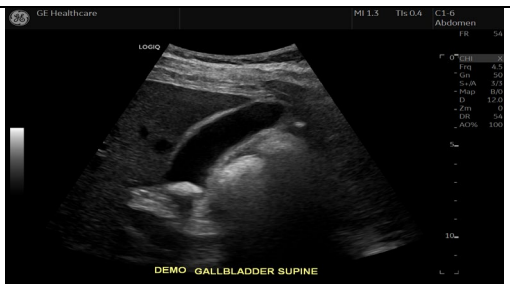

Abdomen	C2-9-D B-Mode with Advanced SRI gallbladder	

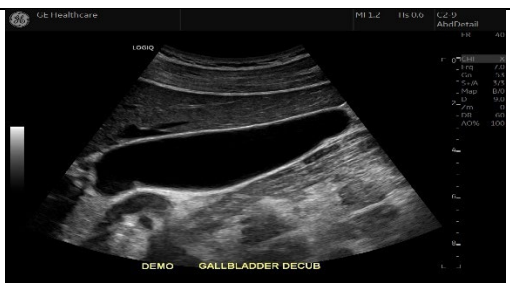

LOGIQ Fortis, cSound and Radiantflow are registered Trademarks of the General Electric Company. The LOGIQ Fortis is designed for compatibility with most commercially available Ultrasound contrast agents. Availability of these agents is subject to government regulation and approval. Contrast imaging should be performed within the approved indications for use of the contrast.
JB19029XX

LOGIQ Fortis™ Demo Disc Guide

Abdomen	C2-9-D B-Mode with Color Flow using Radiantflow Common Bile Duct	
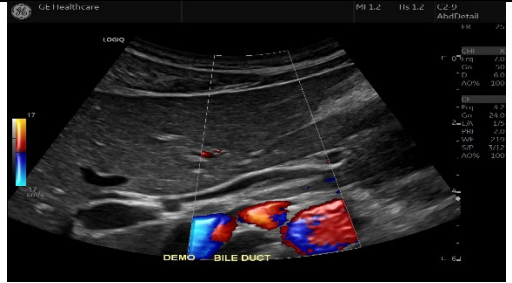

Abdomen	C1-6-D Color Flow CINE of liver TIPS	
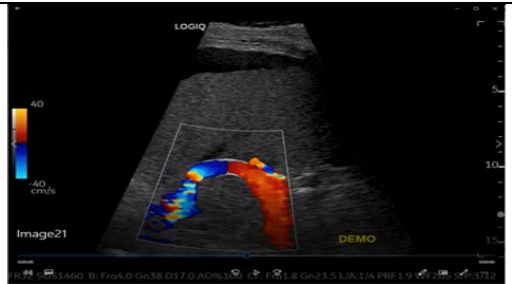

Abdomen	C1-6-D B-Flow with Advanced SRI CINE of liver TIPS	
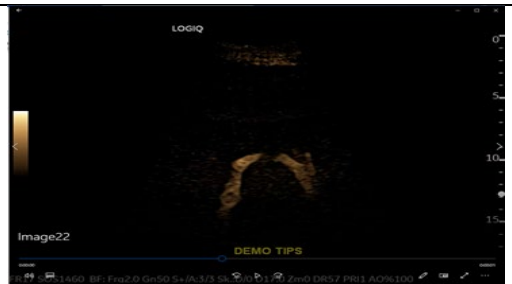

Abdomen	C1-6-D B-Flow with Advanced SRI CINE of liver TIPS	
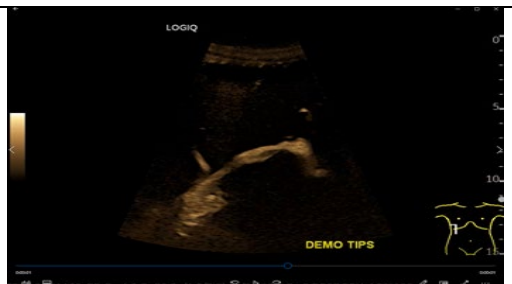

Abdomen	C1-6-D B-Flow with Advanced SRI Dual visualization CINE of liver TIPS	

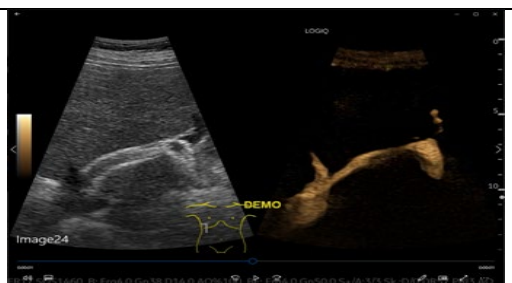

LOGIQ Fortis, cSound and Radiantflow are registered Trademarks of the General Electric Company. The LOGIQ Fortis is designed for compatibility with most commercially available Ultrasound contrast agents. Availability of these agents is subject to government regulation and approval. Contrast imaging should be performed within the approved indications for use of the contrast.
JB19029XX

LOGIQ Fortis™ Demo Disc Guide

Abdomen	CT liver image	
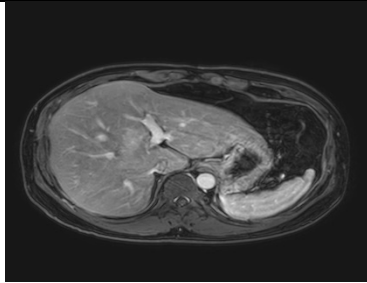

Abdomen	CT kidneys image	
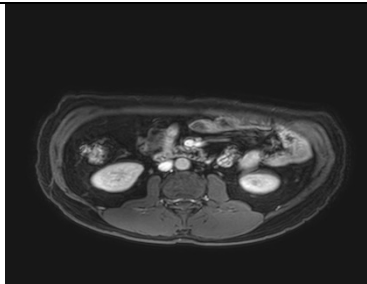

Abdomen	CT liver image	
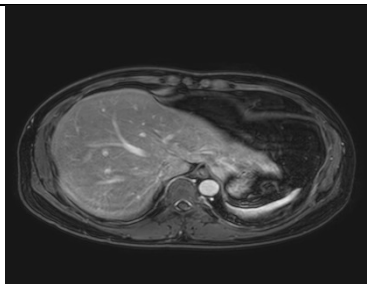

Abdomen	C1-6-D liver lesion with CTO active Volume Navigation fusion with CT image	
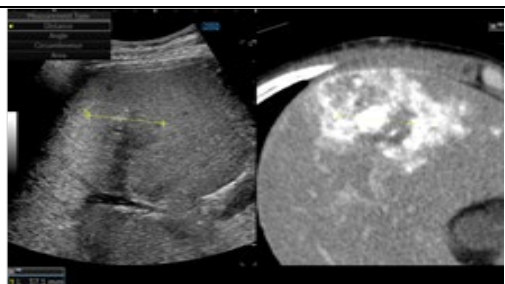

Abdomen	L2-9-D liver lesion with CTO active Volume Navigation with Ultrasound image	

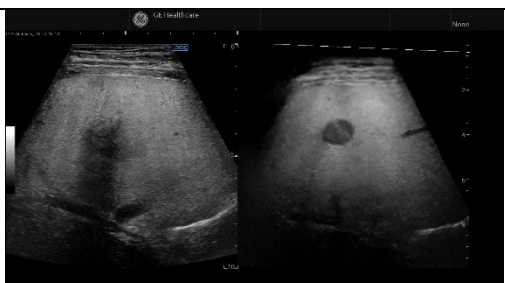

LOGIQ Fortis, cSound and Radiantflow are registered Trademarks of the General Electric Company. The LOGIQ Fortis is designed for compatibility with most commercially available Ultrasound contrast agents. Availability of these agents is subject to government regulation and approval. Contrast imaging should be performed within the approved indications for use of the contrast.
JB19029XX

LOGIQ Fortis™ Demo Disc Guide

Abdomen	L2-9-D liver lesion measurement with CTO active Volume Navigation with Ultrasound image	
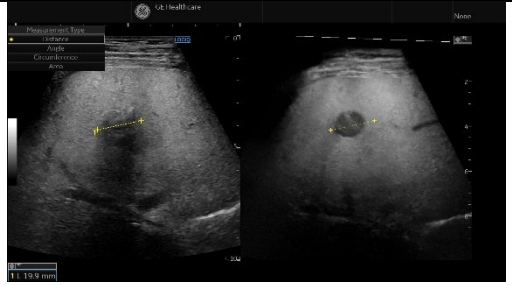

Abdomen	C1-6-D liver lesion with CTO active Volume Navigation fusion with CT image	
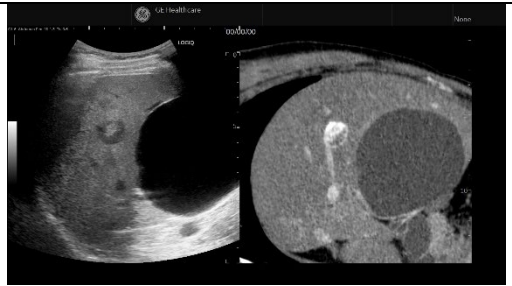

Abdomen	C2-7-D liver lesion with CTO active Volume Navigation with Ultrasound CINE and 3D GPS with biopsy guide displayed	
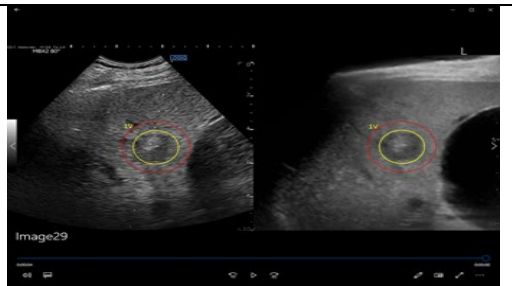

Abdomen	C2-7-D B-Mode CINE of liver lesion with CTO active and biopsy guide displayed	
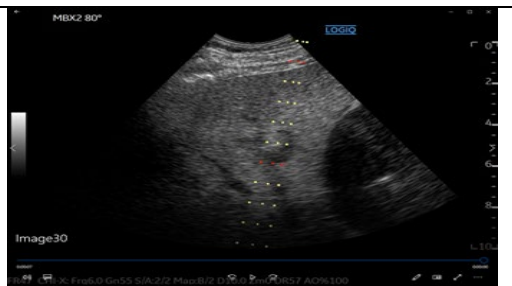

Abdomen	C1-6-D B-Mode liver lesion	

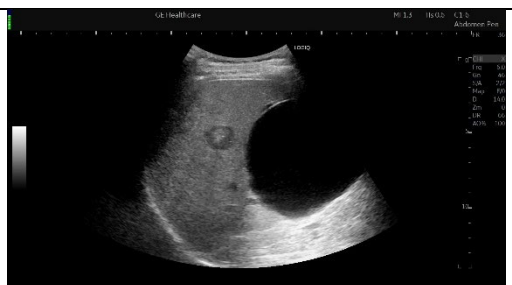

LOGIQ Fortis, cSound and Radiantflow are registered Trademarks of the General Electric Company
The LOGIQ Fortis is designed for compatibility with most commercially available Ultrasound contrast agents. Availability of these agents is subject to government regulation and approval. Contrast imaging should be performed within the approved indications for use of the contrast.
JB19029XX

LOGIQ Fortis™ Demo Disc Guide

Abdomen	C1-6-D liver lesion Volume Navigation fusion with CT image	
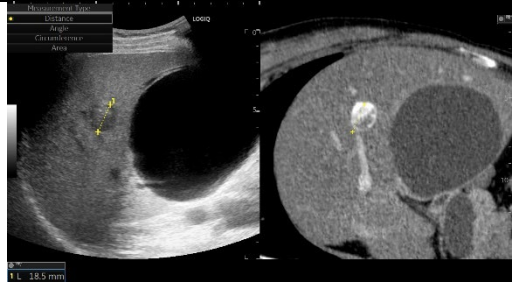

Abdomen	C1-6-D B-Mode CINE liver lesion Volume Navigation fusion with CT image	
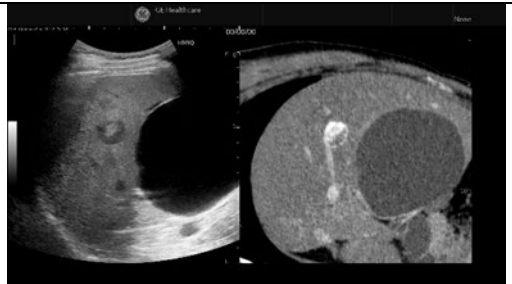

Abdomen	C2-9-D B-Flow with Advanced SRI CINE of kidney	
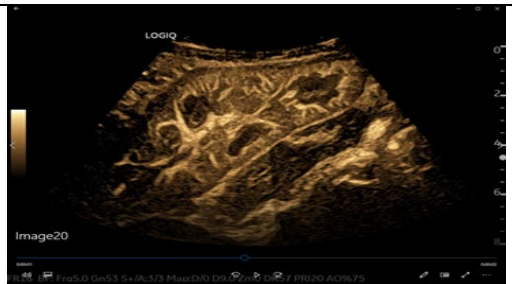

Abdomen	C2-9-D B-Flow with Advanced SRI in Dual visualization of kidney	

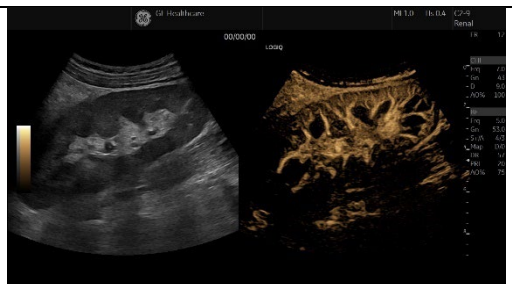

LOGIQ Fortis, cSound and Radiantflow are registered Trademarks of the General Electric Company. The LOGIQ Fortis is designed for compatibility with most commercially available Ultrasound contrast agents. Availability of these agents is subject to government regulation and approval. Contrast imaging should be performed within the approved indications for use of the contrast.

JB19029XX

LOGIQ Fortis™ Demo Disc Guide

EXAM	IMAGE DESCRIPTION	IMAGE
CEUS	Contrast Enhanced Ultrasound (CEUS) arterial phase liver lesion CINE L2-9-D	
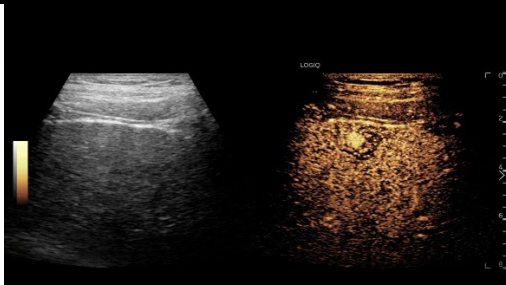

CEUS	CEUS late arterial to early portal-venous phase CINE L2-9-D	
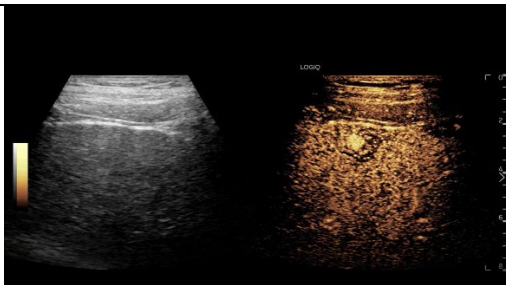

CEUS	CEUS late phase liver lesion CINE C1-6-D	
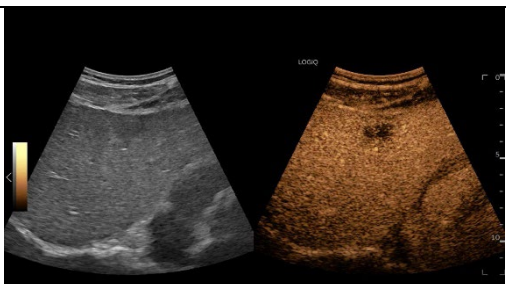

CEUS	C1-6-D B-Mode with Advanced SRI liver lesion with CTO active	

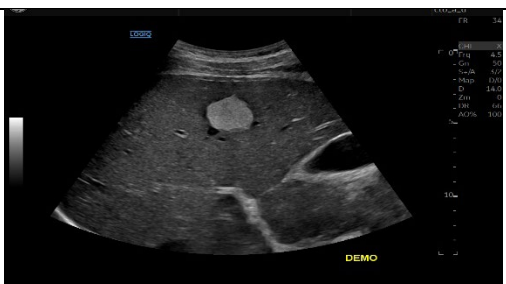

LOGIQ Fortis, cSound and Radiantflow are registered Trademarks of the General Electric Company. The LOGIQ Fortis is designed for compatibility with most commercially available Ultrasound contrast agents. Availability of these agents is subject to government regulation and approval. Contrast imaging should be performed within the approved indications for use of the contrast.

JB19029XX

LOGIQ Fortis™ Demo Disc Guide

CEUS	C1-6-D B-Flow with Advanced SRI Dual visualization liver lesion	
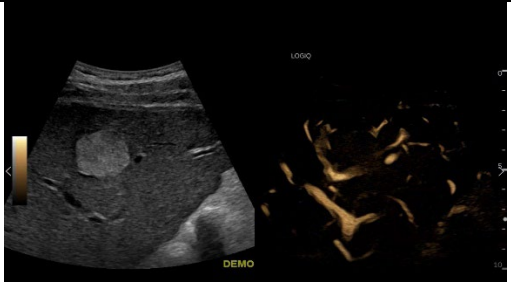

CEUS	CEUS Portal Venous phase liver lesion L2-9-D	
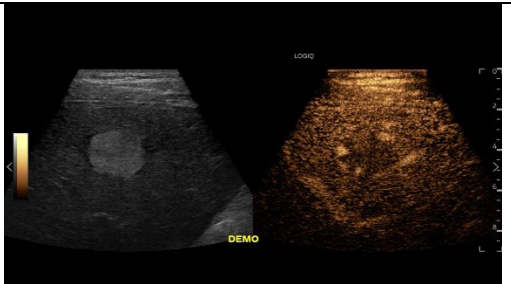

CEUS	CEUS beginning late phase CINE liver lesion L2-9-D	
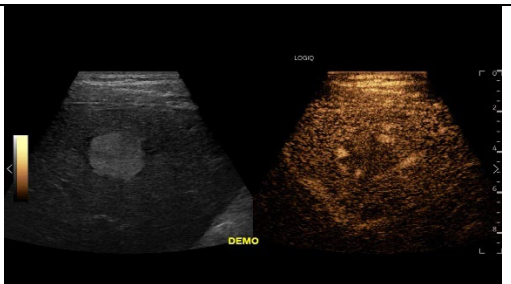

CEUS	CEUS late phase CINE liver lesion C2-9-D	
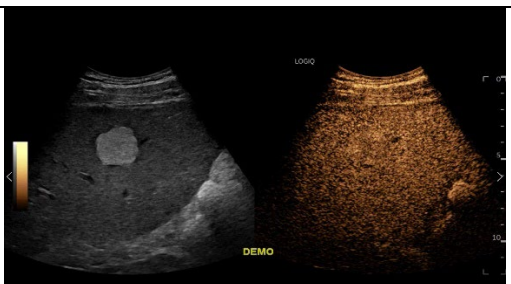

CEUS	CEUS late phase CINE liver lesion C2-9-D	

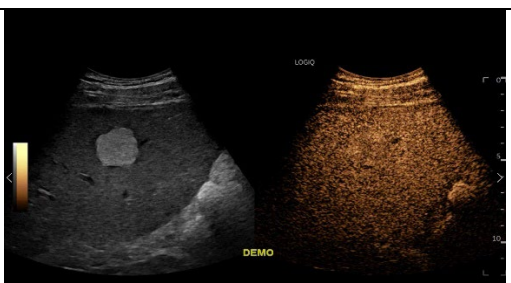

LOGIQ Fortis, cSound and Radiantflow are registered Trademarks of the General Electric Company
The LOGIQ Fortis is designed for compatibility with most commercially available Ultrasound contrast agents. Availability of these agents is subject to government regulation and approval. Contrast imaging should be performed within the approved indications for use of the contrast.
JB19029XX

LOGIQ Fortis™ Demo Disc Guide

CEUS	L2-9-D Seven minutes post CEUS CINE MVI with Radiantflow of liver lesion	
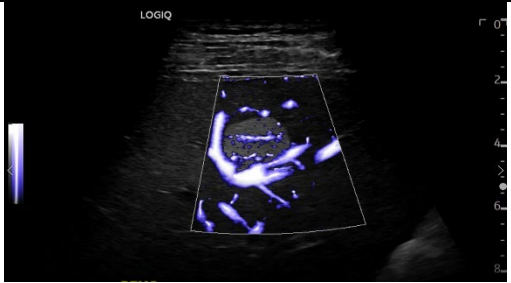

CEUS	C2-9-D B-Mode CINE liver lesion	
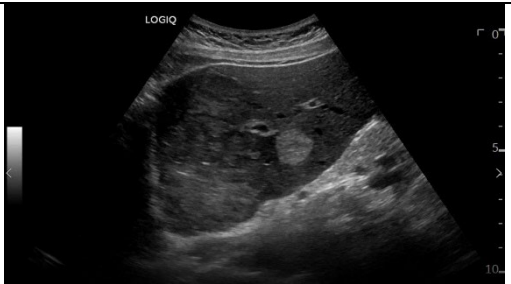

CEUS	CEUS late phase liver lesion CINE C2-9-D	
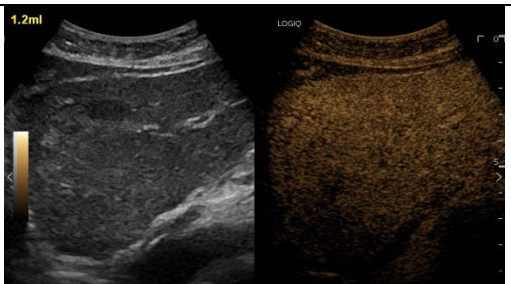

CEUS	C1-6-D B-Mode with Advanced SRI liver lesion with CTO	
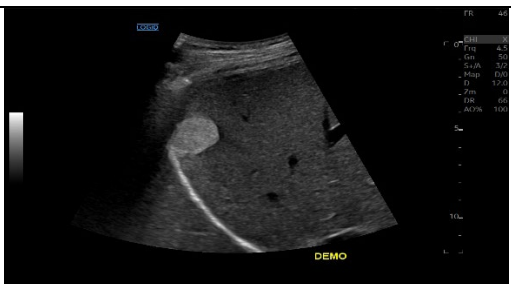

CEUS	CEUS arterial phase Hybrid Visualization CINE liver lesion C1-6-D	

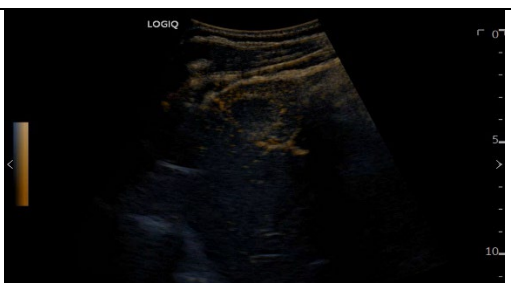

LOGIQ Fortis, cSound and Radiantflow are registered Trademarks of the General Electric Company. The LOGIQ Fortis is designed for compatibility with most commercially available Ultrasound contrast agents. Availability of these agents is subject to government regulation and approval. Contrast imaging should be performed within the approved indications for use of the contrast.
JB19029XX

LOGIQ Fortis™ Demo Disc Guide

CEUS	CEUS late arterial phase Hybrid Visualization CINE liver lesion C1-6-D	
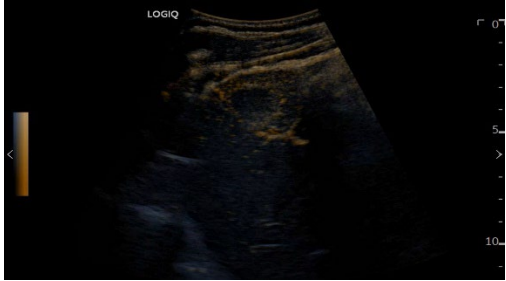

CEUS	CEUS late phase CINE liver lesion L2-9-D	

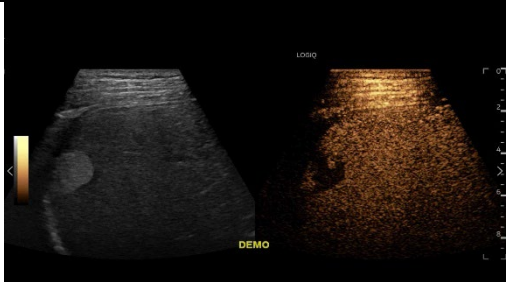

EXAM	IMAGE DESCRIPTION	IMAGE
Vascular	L2-9-D B-Mode with Advanced SRI Common Carotid artery bifurcation	
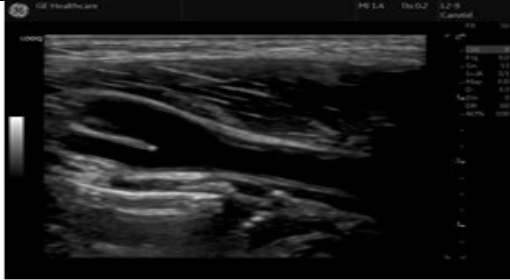

Vascular	L2-9-D Carotid artery with Color Flow CINE demonstrating Auto Doppler Assist	

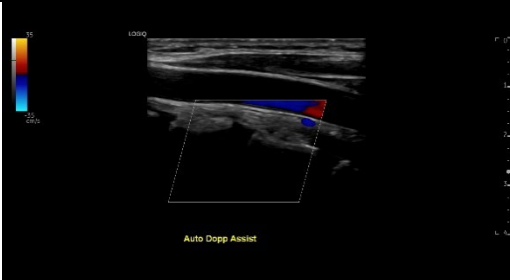

LOGIQ Fortis, cSound and Radiantflow are registered Trademarks of the General Electric Company. The LOGIQ Fortis is designed for compatibility with most commercially available Ultrasound contrast agents. Availability of these agents is subject to government regulation and approval. Contrast imaging should be performed within the approved indications for use of the contrast.
JB19029XX

LOGIQ Fortis™ Demo Disc Guide

Vascular	L2-9-D Carotid artery with Color Flow CINE	
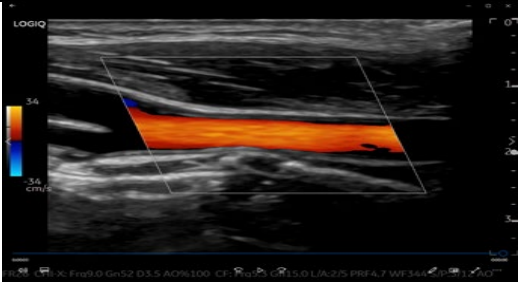

Vascular	L2-9-D Carotid artery bifurcation with Color Flow Cine	
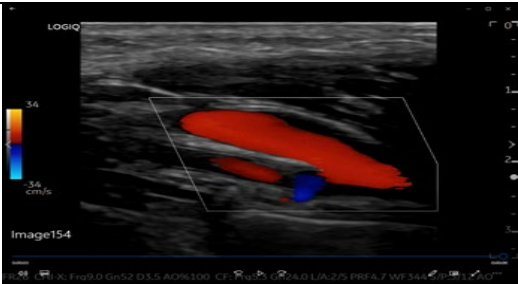

Vascular	L2-9-D B-Flow with Advanced SRI Hybrid visualization Carotid artery bifurcation CINE	
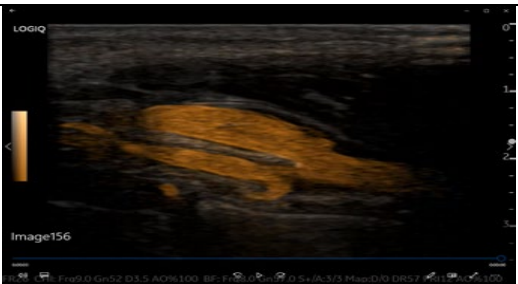

Vascular	L2-9-D Internal Carotid artery with Color Flow and PW Doppler	
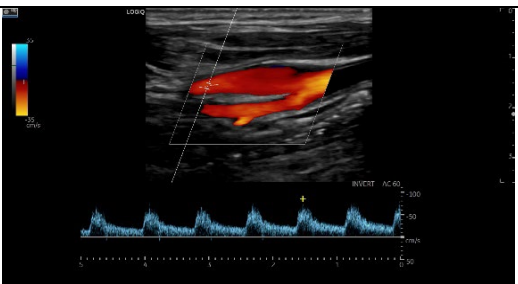

Vascular	L2-9-D Vertebral artery with Color Flow CINE	

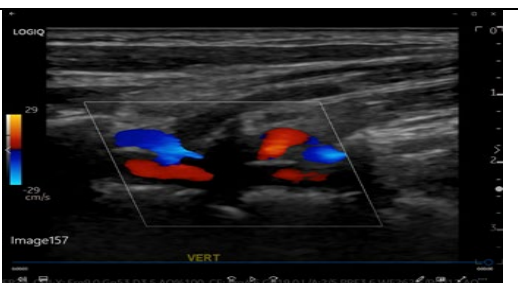

LOGIQ Fortis, cSound and Radiantflow are registered Trademarks of the General Electric Company. The LOGIQ Fortis is designed for compatibility with most commercially available Ultrasound contrast agents. Availability of these agents is subject to government regulation and approval. Contrast imaging should be performed within the approved indications for use of the contrast.

JB19029XX

LOGIQ Fortis™ Demo Disc Guide

Vascular	L8-18i-D B-Mode with Advanced SRI CINE of Jugular vein	
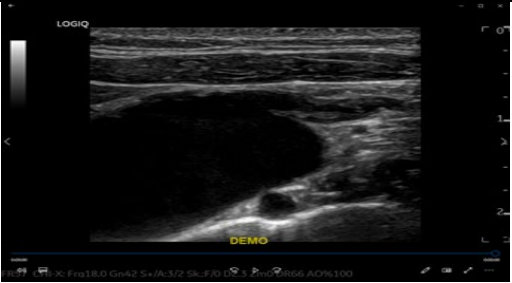

Vascular	C1-6-D Iliac artery Color Flow and PW Doppler	
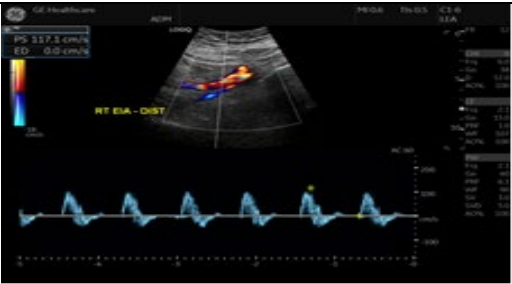

Vascular	L2-9-D Femoral artery Color Flow with Radiantflow and PW Doppler	
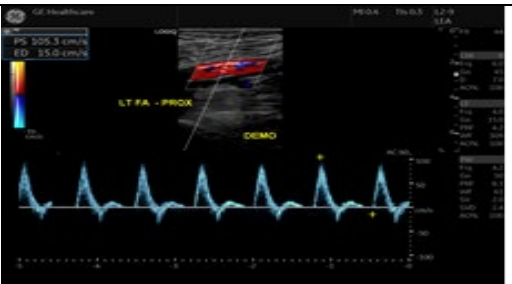

Vascular	L2-9-D Anterior Tibial artery Color Flow with Radiantflow and PW Doppler	
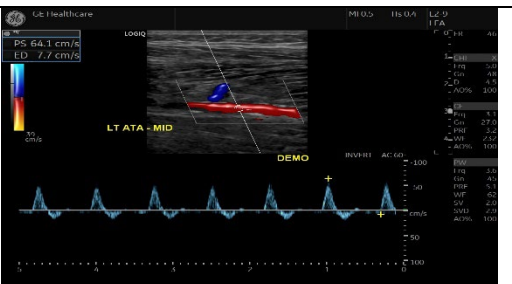

Vascular	L2-9-D Anterior Tibial artery Color Flow with Radiantflow and PW Doppler	

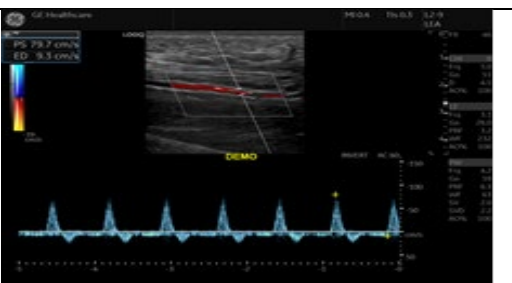

LOGIQ Fortis, cSound and Radiantflow are registered Trademarks of the General Electric Company. The LOGIQ Fortis is designed for compatibility with most commercially available Ultrasound contrast agents. Availability of these agents is subject to government regulation and approval. Contrast imaging should be performed within the approved indications for use of the contrast.

JB19029XX

LOGIQ Fortis™ Demo Disc Guide

Vascular	L3-12-D B-Mode with Advanced SRI in lower extremity venous Dual view	
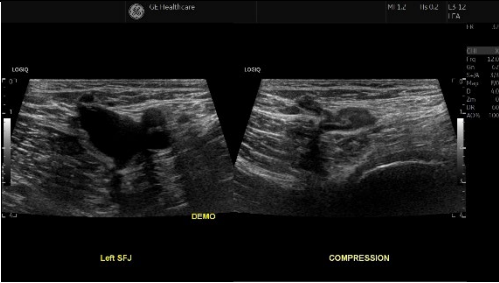

Vascular	L3-12-D B-Mode with Advanced SRI greater saphenous vein	
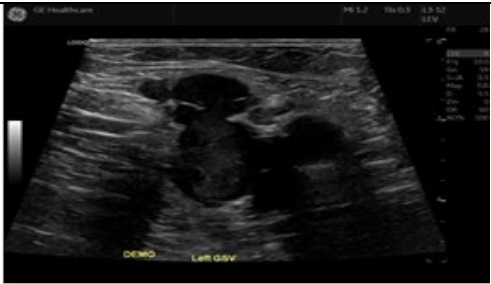

Vascular	L3-12-D B-Mode with Advanced SRI in Virtual Convex of superficial vein	
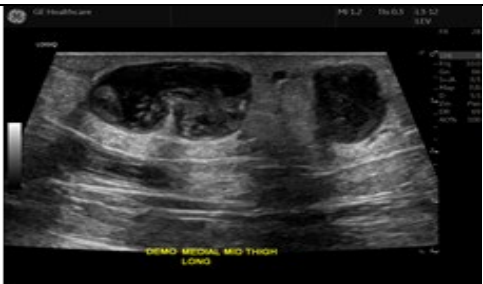

Vascular	L3-12-D MVI CINE of superficial vein	
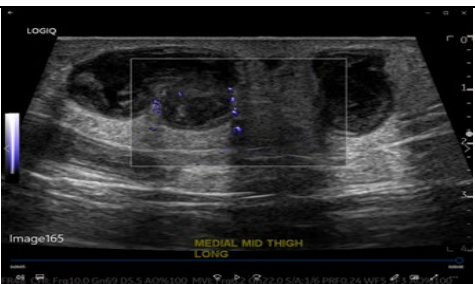

Vascular	L6-24-D B-Mode CINE of superficial vein lower extremity	

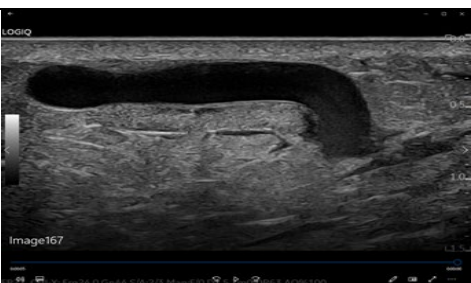

LOGIQ Fortis, cSound and Radiantflow are registered Trademarks of the General Electric Company. The LOGIQ Fortis is designed for compatibility with most commercially available Ultrasound contrast agents. Availability of these agents is subject to government regulation and approval. Contrast imaging should be performed within the approved indications for use of the contrast.
JB19029XX

LOGIQ Fortis™ Demo Disc Guide

Vascular	L6-24-D B-Mode CINE of superficial vein lower extremity	
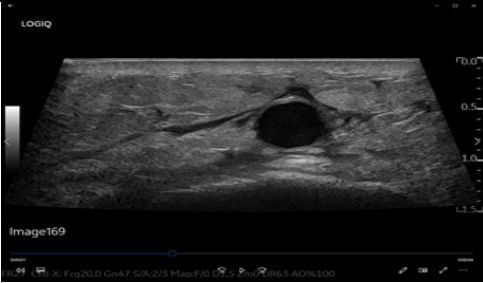

Vascular	L6-24-D MVI with Radiantflow CINE of superficial vein lower extremity	

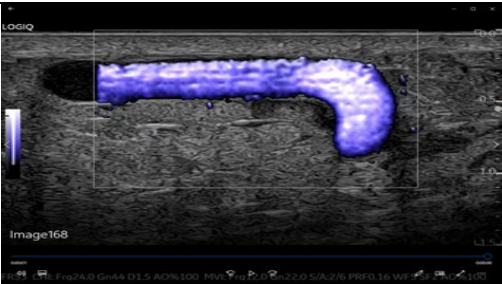

EXAM	IMAGE DESCRIPTION	IMAGE
OB	C1-6-D B-Mode with Advanced SRI Type 1 OB first trimester Cervix	
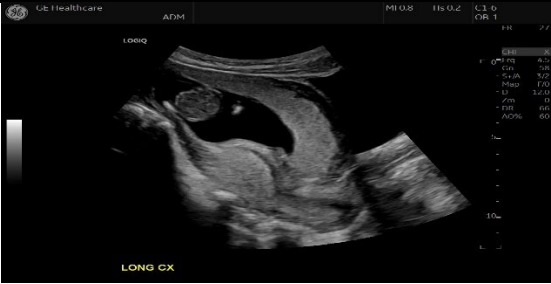

OB	C2-9-D Fetal profile first trimester OB B-Mode with SRI HD Type 2	

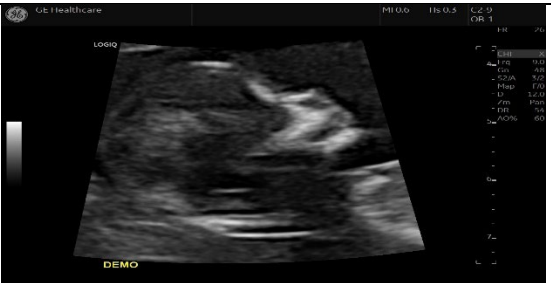

LOGIQ Fortis, cSound and Radiantflow are registered Trademarks of the General Electric Company. The LOGIQ Fortis is designed for compatibility with most commercially available Ultrasound contrast agents. Availability of these agents is subject to government regulation and approval. Contrast imaging should be performed within the approved indications for use of the contrast.

JB19029XX

LOGIQ Fortis™ Demo Disc Guide

OB	C2-9-D Fetal Nuchal translucency first trimester OB B-Mode with SRI HD Type 2	
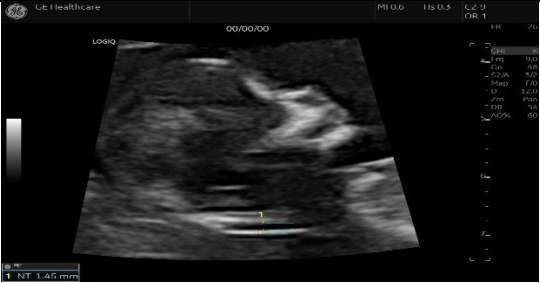

OB	C2-9-D Fetal Intracranial translucency first trimester OB B-Mode with SRI HD Type 2	
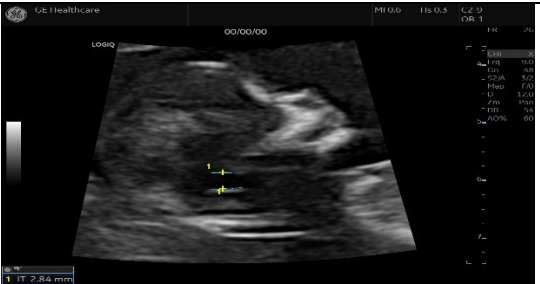

OB	C2-9-D Fetal profile first trimester OB B-Mode with SRI HD Type 2	
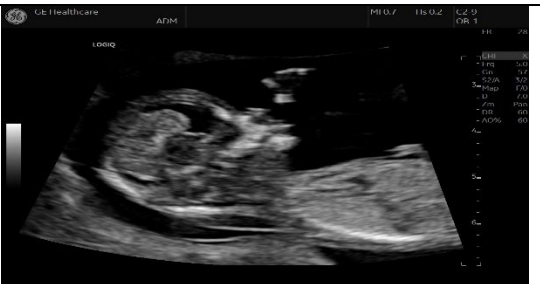

OB	L2-9-D Fetal abdomen first trimester OB B-Mode with Advanced SRI Type 1	
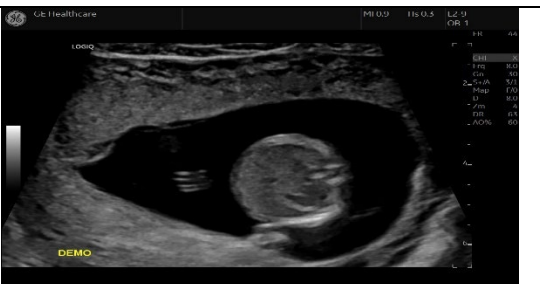

OB	C2-9-D Fetal profile first trimester B-Mode with Advanced SRI Type 2	

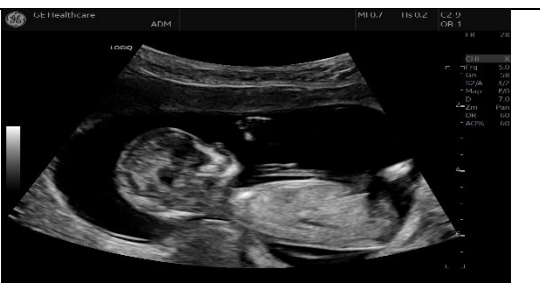

LOGIQ Fortis, cSound and Radiantflow are registered Trademarks of the General Electric Company. The LOGIQ Fortis is designed for compatibility with most commercially available Ultrasound contrast agents. Availability of these agents is subject to government regulation and approval. Contrast imaging should be performed within the approved indications for use of the contrast.

JB19029XX

LOGIQ Fortis™ Demo Disc Guide

OB	C2-9-D Fetal femur for measurement B-Mode with Advanced SRI Type 2	
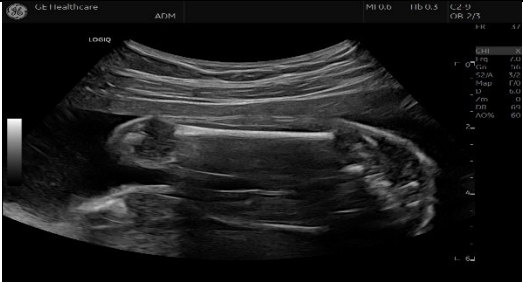

OB	C2-9-D Fetal Echo 3 vessel view B-Mode with Advanced SRI Type 2	
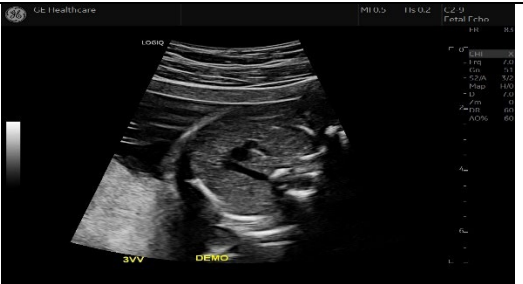

OB	C2-9-D Fetal Echo Right Ventricular Outflow Tract view B-Mode with Advanced SRI Type 2	
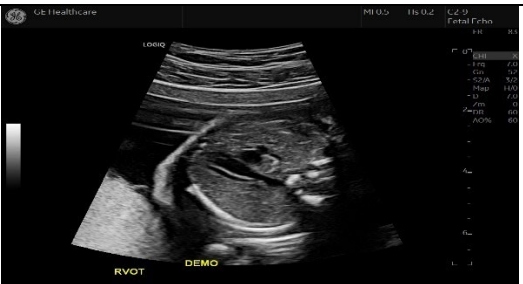

OB	C1-6-D first trimester OB Tricuspid Valve PW Doppler	
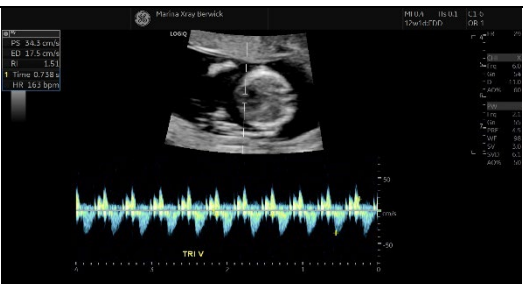

OB	C2-9-D Fetal Echo Left Ventricular Outflow Tract view B-Mode with Advanced SRI Type 2	

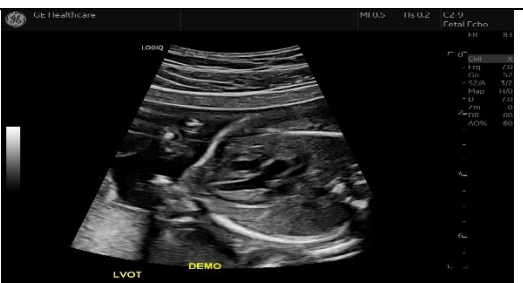

LOGIQ Fortis, cSound and Radiantflow are registered Trademarks of the General Electric Company. The LOGIQ Fortis is designed for compatibility with most commercially available Ultrasound contrast agents. Availability of these agents is subject to government regulation and approval. Contrast imaging should be performed within the approved indications for use of the contrast.
JB19029XX

LOGIQ Fortis™ Demo Disc Guide

OB	C2-9-D Fetal Echo B-Mode with Advanced SRI Type 2 CINE through heart to stomach	
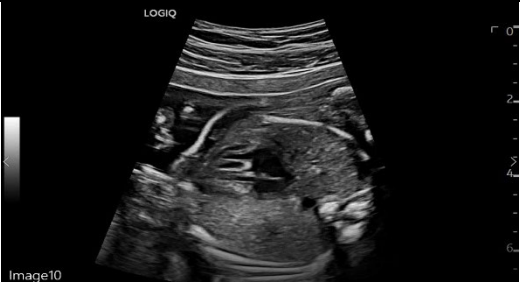

OB	L2-9-D first trimester Heart Color Flow with Radiantflow	
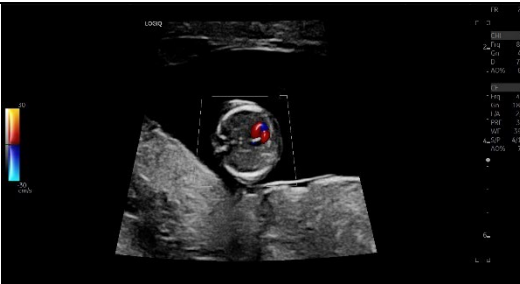

OB	C2-9-D Fetal Echo four chamber Heart B-Mode with Advanced SRI Type 2	
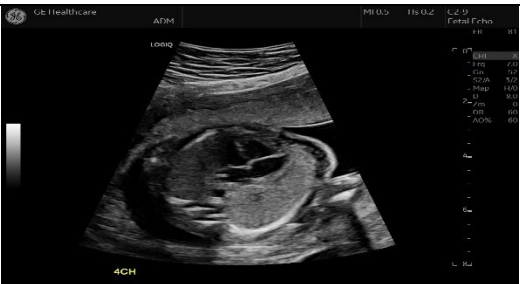

OB	C2-9-D B-Mode with Advanced SRI Type 2 Fetal humerus for measurement	
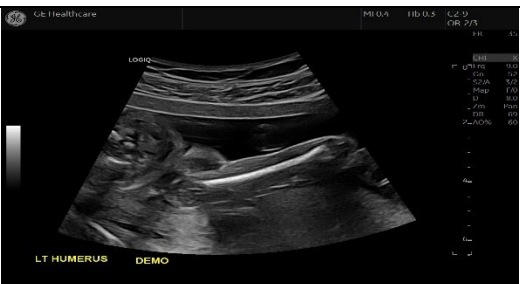

OB	C2-9-D Fetal Echo four chamber Heart B-Mode with Advanced SRI Type 2 CINE	

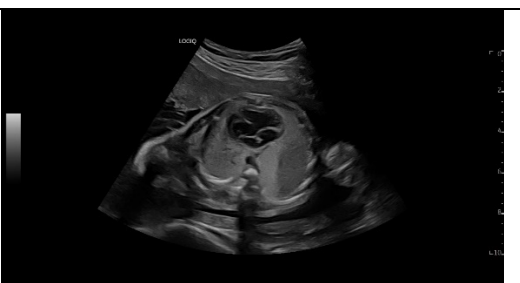

LOGIQ Fortis, cSound and Radiantflow are registered Trademarks of the General Electric Company. The LOGIQ Fortis is designed for compatibility with most commercially available Ultrasound contrast agents. Availability of these agents is subject to government regulation and approval. Contrast imaging should be performed within the approved indications for use of the contrast.
JB19029XX

LOGIQ Fortis™ Demo Disc Guide

OB	C2-9-D B-Mode with Advanced SRI Type 2 fetal profile for NT measurement	
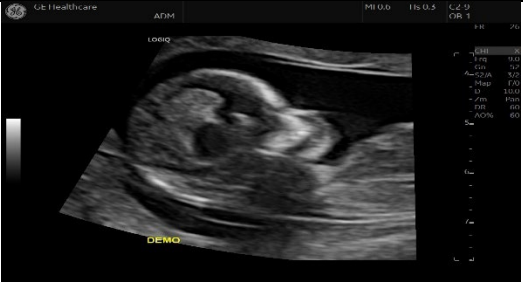

OB	C2-9-D Fetal Echo Aortic Arch view with Color Flow with Radiantflow	
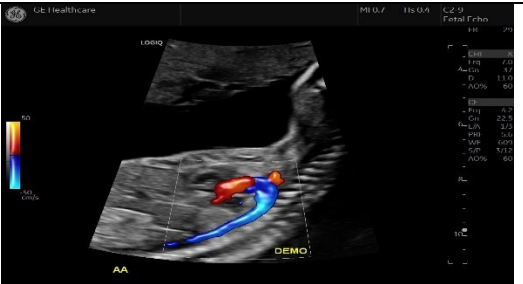

OB	C2-9-D B-Mode with Advanced SRI Type 2 first trimester fetal profile CINE	
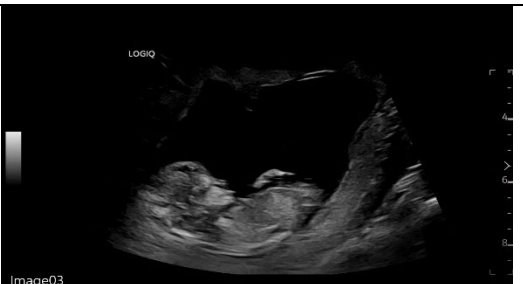

OB	C2-9-D B-Mode with Advanced SRI Type 1 fetal Heart CINE	

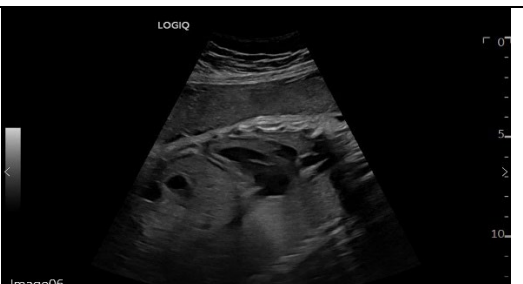

LOGIQ Fortis, cSound and Radiantflow are registered Trademarks of the General Electric Company. The LOGIQ Fortis is designed for compatibility with most commercially available Ultrasound contrast agents. Availability of these agents is subject to government regulation and approval. Contrast imaging should be performed within the approved indications for use of the contrast.

JB19029XX

LOGIQ Fortis™ Demo Disc Guide

EXAM	IMAGE DESCRIPTION	IMAGE
GYN	C1-6-D B-Mode with Advanced SRI Type 2 Uterus and full bladder	
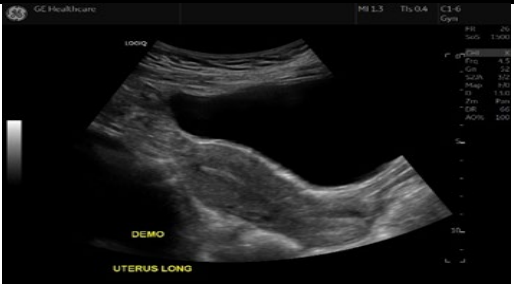

GYN	C1-6-D B-Mode with Advanced SRI Type 2 Uterus and full bladder	
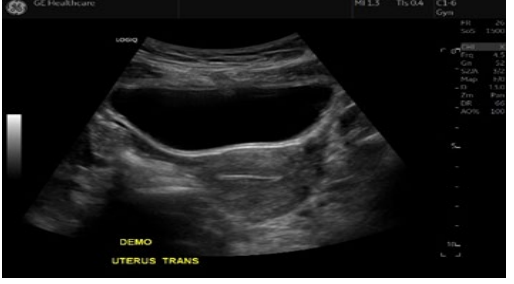

GYN	RIC5-9-D B-Mode with Advanced SRI Type 2 Uterus Endometrium	
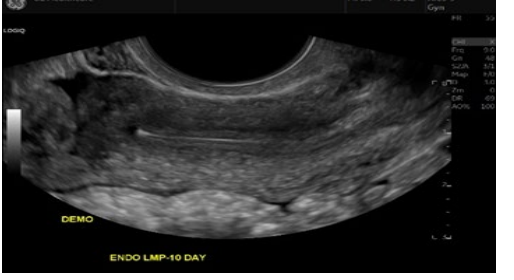

GYN	RIC5-9-D B-Mode with Advanced SRI Type 1 Uterus and Endometrium	

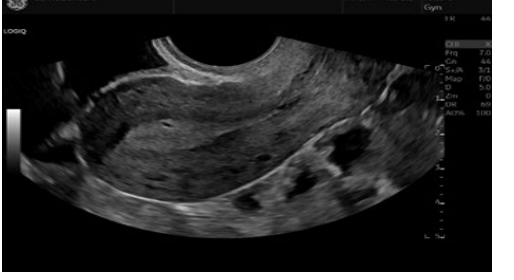

LOGIQ Fortis, cSound and Radiantflow are registered Trademarks of the General Electric Company. The LOGIQ Fortis is designed for compatibility with most commercially available Ultrasound contrast agents. Availability of these agents is subject to government regulation and approval. Contrast imaging should be performed within the approved indications for use of the contrast.

JB19029XX

LOGIQ Fortis™ Demo Disc Guide

GYN	RIC5-9-D B-Mode with Advanced SRI Type 2 Uterus	
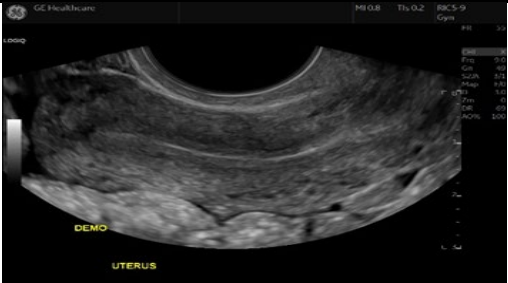

GYN	RIC5-9-D B-Mode with Advanced SRI Type 1 Uterus	
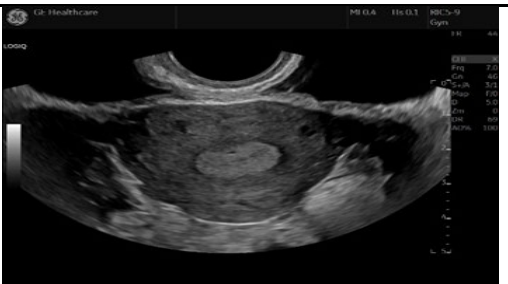

GYN	3D VCI Omniview Uterus RIC5-9-D	
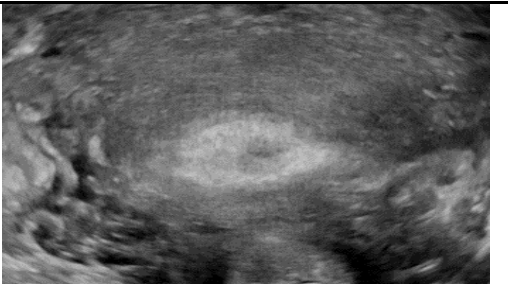

GYN	RIC5-9-D B-Mode with Advanced SRI Type 2 Uterus CINE	
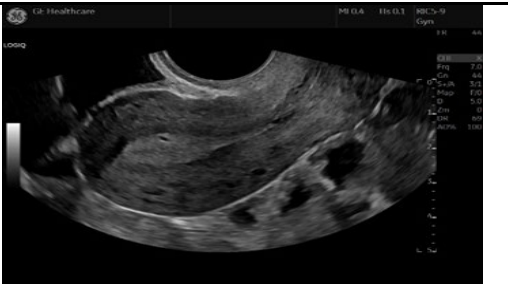

GYN	RIC5-9-D B-Mode with Advanced SRI Type 2 left ovary mass	

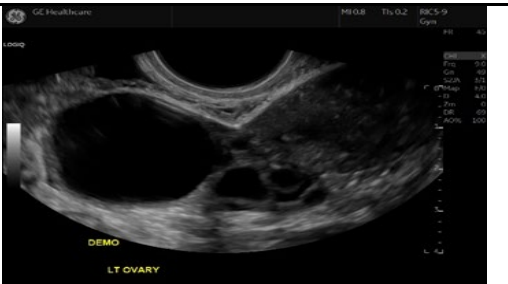

LOGIQ Fortis, cSound and Radiantflow are registered Trademarks of the General Electric Company. The LOGIQ Fortis is designed for compatibility with most commercially available Ultrasound contrast agents. Availability of these agents is subject to government regulation and approval. Contrast imaging should be performed within the approved indications for use of the contrast.
JB19029XX

LOGIQ Fortis™ Demo Disc Guide

GYN	RIC5-9-D B-Mode with Advanced SRI Type 2 left Adnexa	
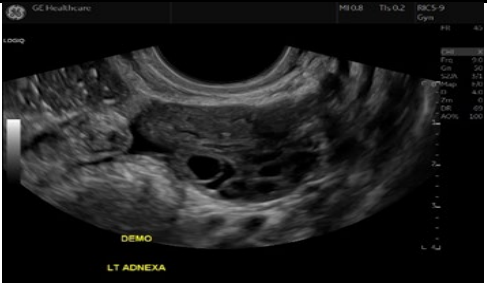

------------	--	--

EXAM	IMAGE DESCRIPTION	IMAGE
Breast	ML6-15-D B-Mode with Advanced SRI dense breast	
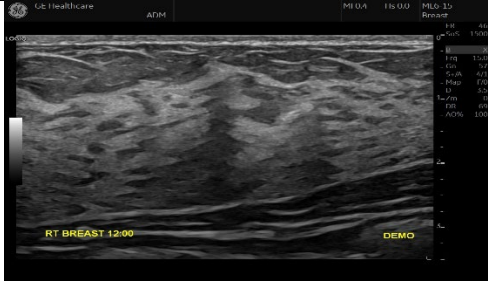

Breast	ML6-15-D B-Mode with Advanced SRI breast lesion	

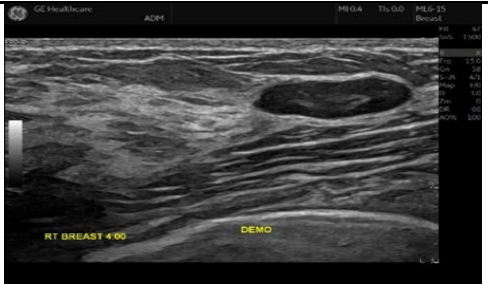

LOGIQ Fortis, cSound and Radiantflow are registered Trademarks of the General Electric Company. The LOGIQ Fortis is designed for compatibility with most commercially available Ultrasound contrast agents. Availability of these agents is subject to government regulation and approval. Contrast imaging should be performed within the approved indications for use of the contrast.

JB19029XX

LOGIQ Fortis™ Demo Disc Guide

Breast	ML6-15-D B-Mode with Advanced SRI axillary lymph node	
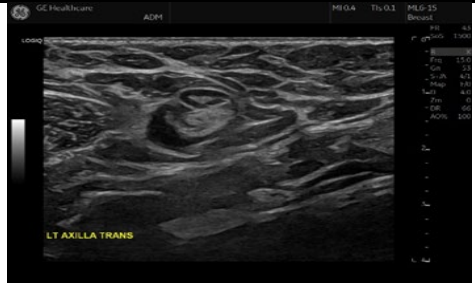

Breast	ML6-15-D Color Flow with Radiantflow axillary lymph node	
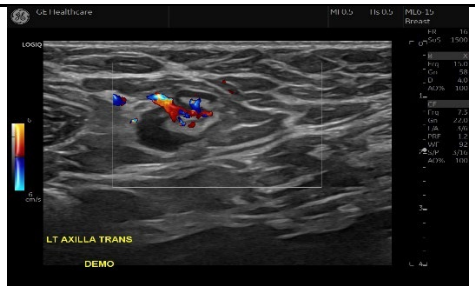

Breast	ML6-15-D B-Mode with Advanced SRI breast lesion longitudinal view	
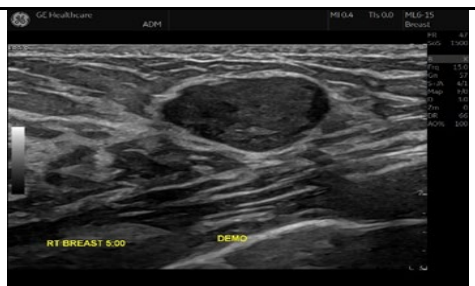

Breast	ML6-15-D B-Mode with Advanced SRI breast lesion transverse view	
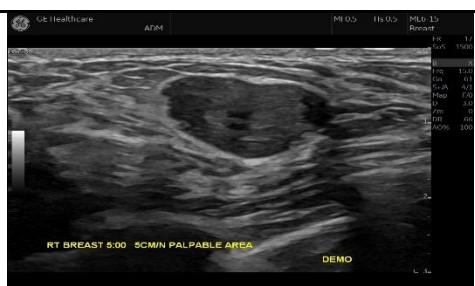

Breast	ML6-15-D B-Mode with Advanced SRI breast lesion Dual view Radial and Anti-Radial	

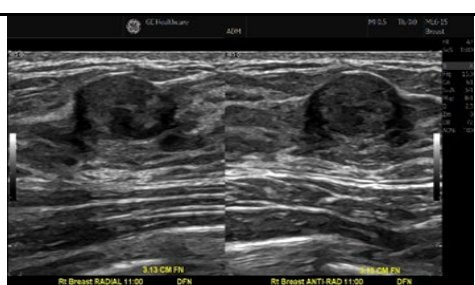

LOGIQ Fortis, cSound and Radiantflow are registered Trademarks of the General Electric Company. The LOGIQ Fortis is designed for compatibility with most commercially available Ultrasound contrast agents. Availability of these agents is subject to government regulation and approval. Contrast imaging should be performed within the approved indications for use of the contrast.
JB19029XX

LOGIQ Fortis™ Demo Disc Guide

Breast	L3-12-D B-Mode CINE breast lesion in dense tissue	
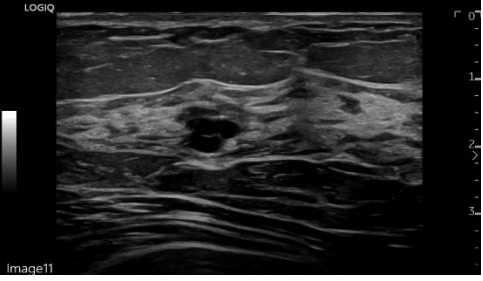

Breast	Breast lesion LOGIQView ML6-15-D	
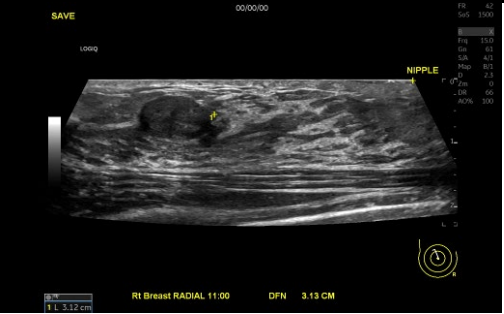

Breast	ML6-15-D B-Mode image breast lesion	
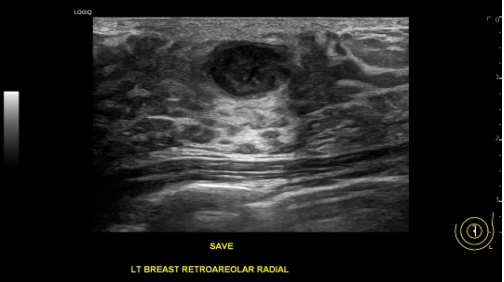

Breast	ML6-15-D B-Mode with Advanced SRI breast lesion	
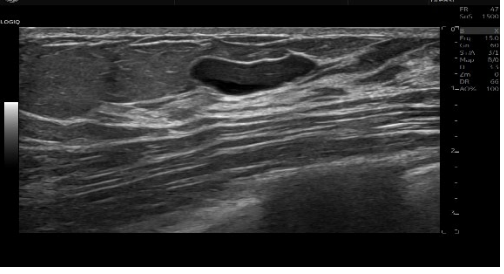

Breast	ML6-15-D B-Mode with Advanced SRI breast lesion CINE	

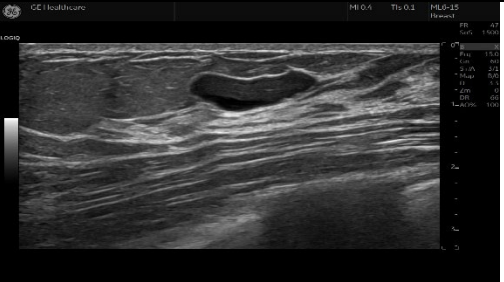

LOGIQ Fortis, cSound and Radiant^{flow} are registered Trademarks of the General Electric Company
The LOGIQ Fortis is designed for compatibility with most commercially available Ultrasound contrast
agents. Availability of these agents is subject to government regulation and approval. Contrast
imaging should be performed within the approved indications for use of the contrast.
JB19029XX

LOGIQ Fortis™ Demo Disc Guide

Breast	ML6-15-D B-Mode dense breast tissue	
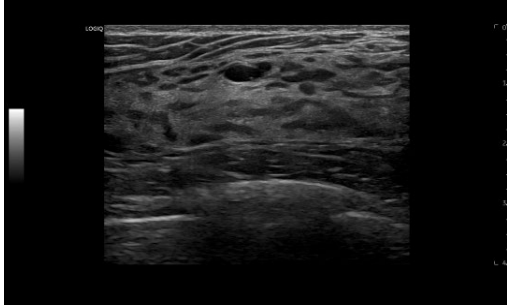

Breast	ML6-15-D B-Mode with Advanced SRI breast nipple view	
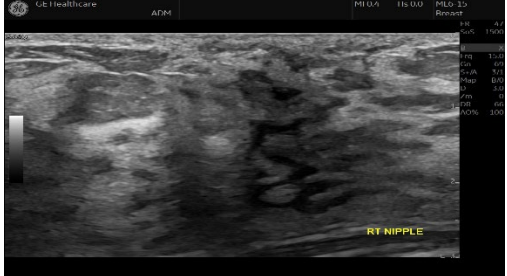

Breast	ML6-15-D B-Mode breast lymph node view	
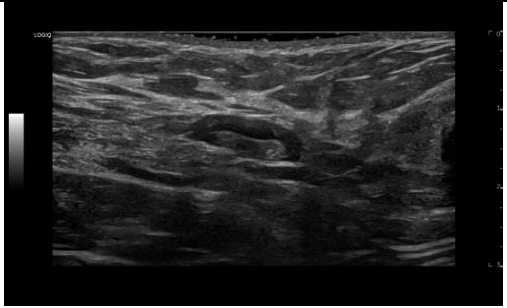

Breast	ML6-15-D Color Flow with Radiantflow in breast lesion	
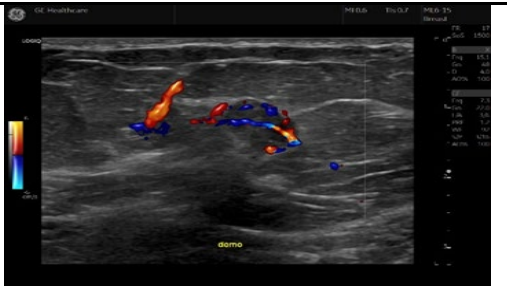

Breast	ML6-15-D MVI with Radiantflow in breast lesion	

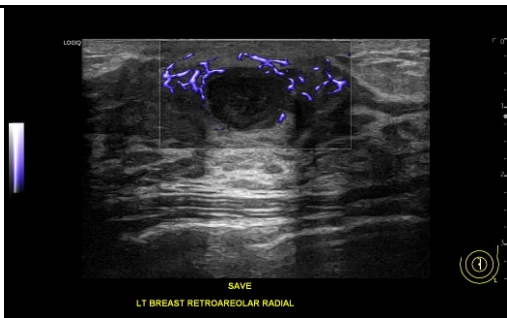

LOGIQ Fortis, cSound and Radiantflow are registered Trademarks of the General Electric Company. The LOGIQ Fortis is designed for compatibility with most commercially available Ultrasound contrast agents. Availability of these agents is subject to government regulation and approval. Contrast imaging should be performed within the approved indications for use of the contrast.

JB19029XX

LOGIQ Fortis™ Demo Disc Guide

Breast	ML6-15-D B-Mode with Advanced SRI breast lesion	
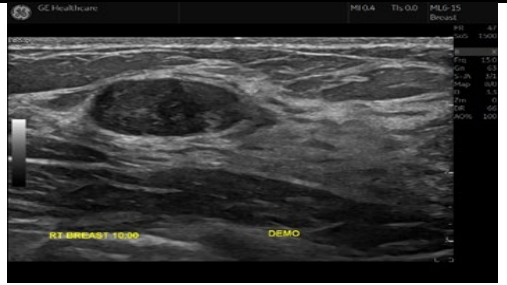

Breast	ML6-15-D B-Mode with Advanced SRI Dual view of breast lesion in longitudinal and transverse views	
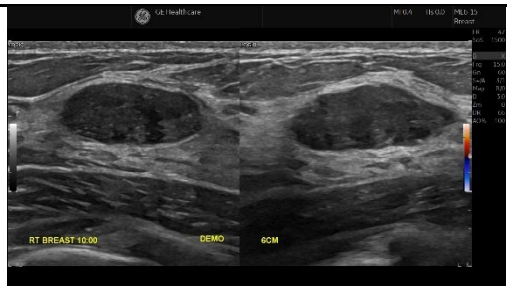

Breast	ML6-15-D B-Mode with Advanced SRI breast nipple view	
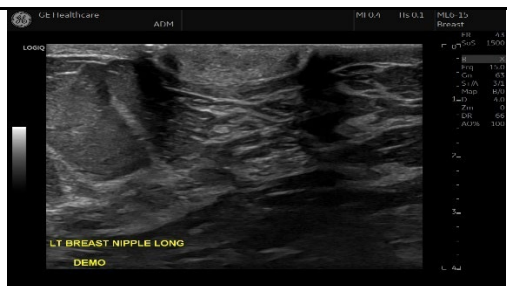

Breast	ML6-15-D PDI in Dual view with Digital mammogram	

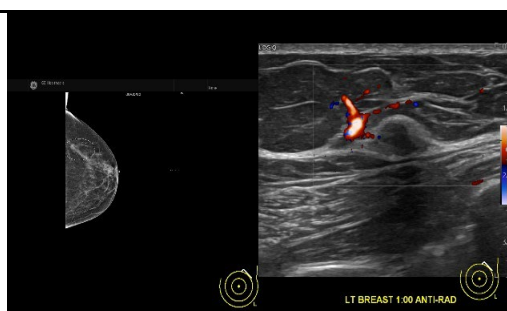

LOGIQ Fortis, cSound and Radiantflow are registered Trademarks of the General Electric Company. The LOGIQ Fortis is designed for compatibility with most commercially available Ultrasound contrast agents. Availability of these agents is subject to government regulation and approval. Contrast imaging should be performed within the approved indications for use of the contrast.

JB19029XX

LOGIQ Fortis™ Demo Disc Guide

EXAM	IMAGE DESCRIPTION	IMAGE
MSK	L3-12-D B-Mode with Advanced SRI CINE Shoulder abduction	
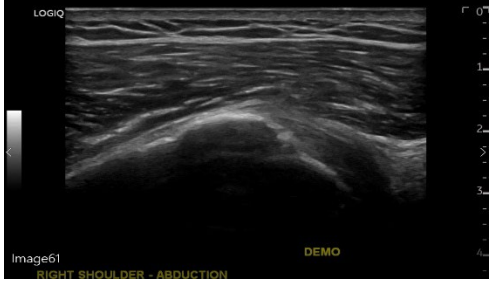

MSK	ML6-15-D B-Mode with Advanced SRI Shoulder Biceps tendon	
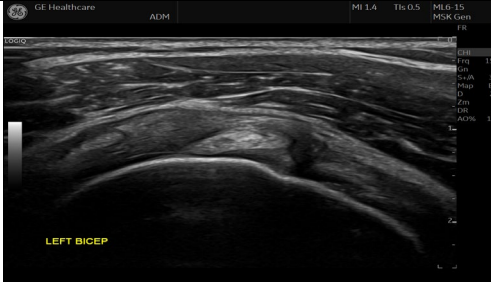

MSK	L3-12-D B-Mode with Advanced SRI Shoulder Subscapular view	
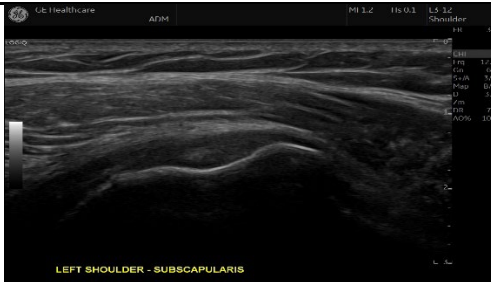

MSK	L3-12-D B-Mode with Advanced SRI Shoulder Long Head of Biceps rupture	

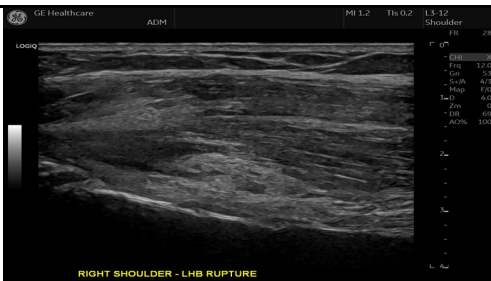

LOGIQ Fortis, cSound and Radiantflow are registered Trademarks of the General Electric Company. The LOGIQ Fortis is designed for compatibility with most commercially available Ultrasound contrast agents. Availability of these agents is subject to government regulation and approval. Contrast imaging should be performed within the approved indications for use of the contrast.

JB19029XX

LOGIQ Fortis™ Demo Disc Guide

MSK	ML6-15-D B-Mode Shoulder Subscapular view	
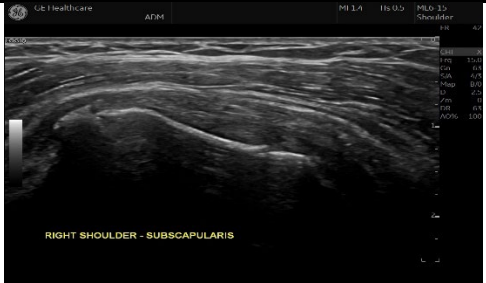

MSK	L3-12-D B-Mode with Advanced SRI Shoulder Supraspinatus view	
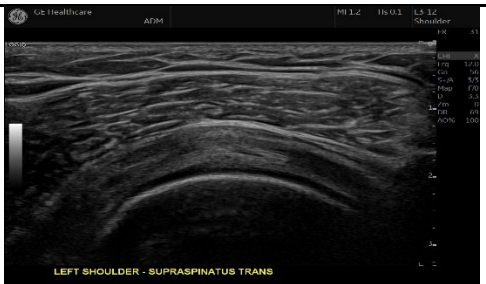

MSK	L3-12-D B-Mode with Advanced SRI shoulder Long Head of the Biceps	
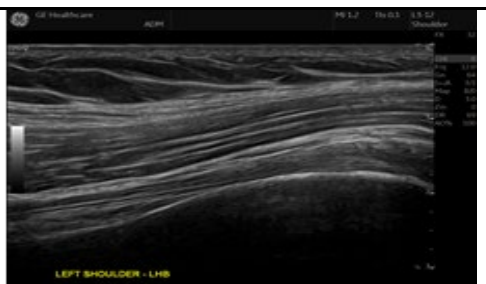

MSK	L3-12-D B-Mode with Advanced SRI shoulder Supraspinatus view	
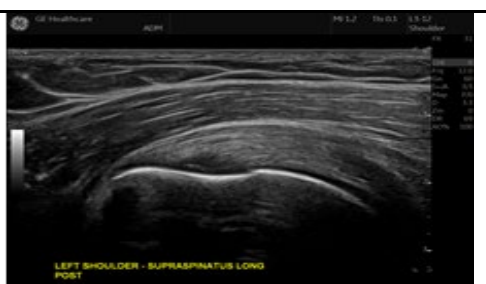

MSK	L3-12-D B-Mode with Advanced SRI shoulder Supraspinatus view	

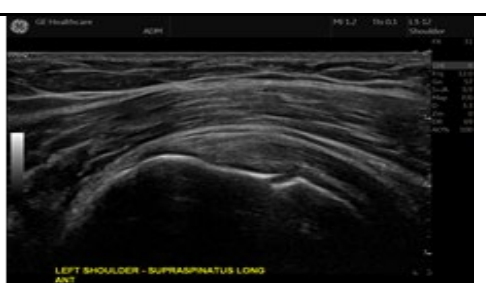

LOGIQ Fortis, cSound and Radiantflow are registered Trademarks of the General Electric Company. The LOGIQ Fortis is designed for compatibility with most commercially available Ultrasound contrast agents. Availability of these agents is subject to government regulation and approval. Contrast imaging should be performed within the approved indications for use of the contrast.
JB19029XX

LOGIQ Fortis™ Demo Disc Guide

MSK	ML6-15-D B-Mode Shoulder Subscapularis view	
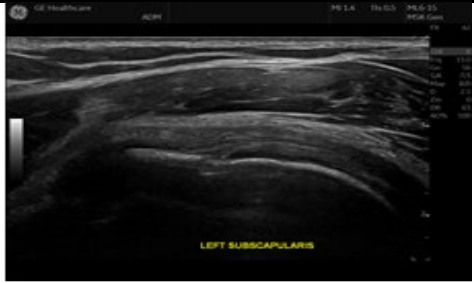

MSK	L3-12-D B-Mode Shoulder Supraspinatus view	
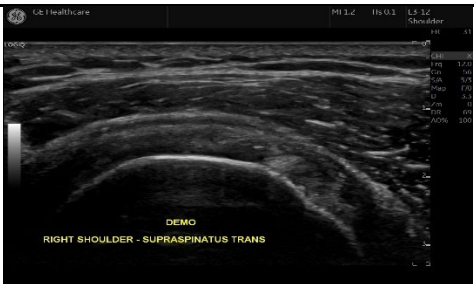

MSK	ML6-15-D B-Mode Shoulder Supraspinatus view	
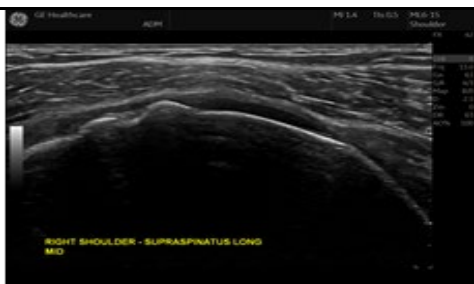

MSK	ML6-15-D B-Mode Shoulder Supraspinatus view	
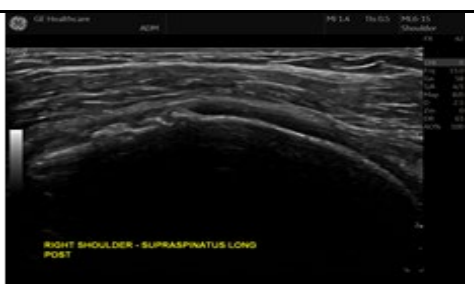

MSK	ML6-15-D B-Mode Shoulder Bicep view	

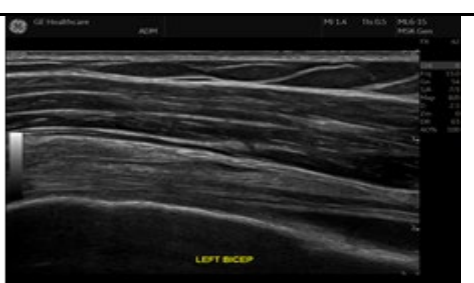

LOGIQ Fortis, cSound and Radiantflow are registered Trademarks of the General Electric Company. The LOGIQ Fortis is designed for compatibility with most commercially available Ultrasound contrast agents. Availability of these agents is subject to government regulation and approval. Contrast imaging should be performed within the approved indications for use of the contrast.
JB19029XX

LOGIQ Fortis™ Demo Disc Guide

MSK	L3-12-D B-Mode Shoulder Bursa	
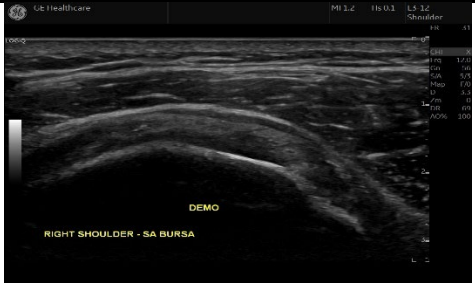

MSK	L3-12-D B-Mode Shoulder Supraspinatus	
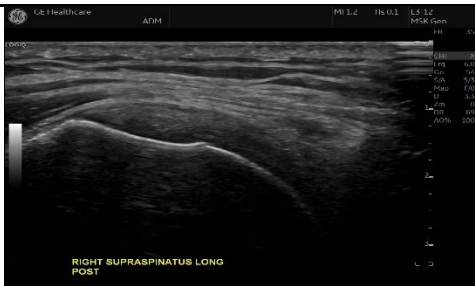

MSK	ML6-15-D B-Mode Shoulder Subscapularis	
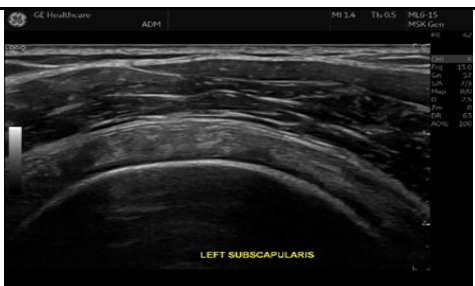

MSK	ML6-15-D B-Mode with Advanced SRI CINE Shoulder Supraspinatus view	
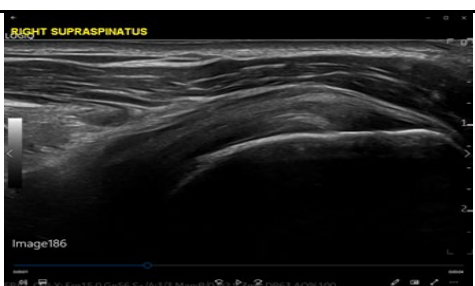

MSK	L3-12-D B-Mode CINE Shoulder Abduction	

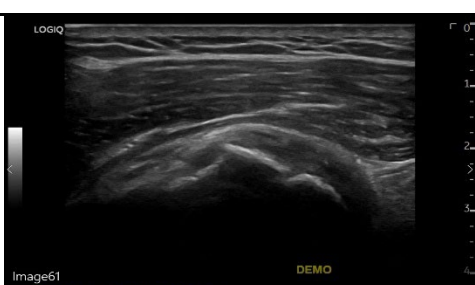

LOGIQ Fortis, cSound and Radiantflow are registered Trademarks of the General Electric Company. The LOGIQ Fortis is designed for compatibility with most commercially available Ultrasound contrast agents. Availability of these agents is subject to government regulation and approval. Contrast imaging should be performed within the approved indications for use of the contrast.

JB19029XX

LOGIQ Fortis™ Demo Disc Guide

MSK	ML6-15-D B-Mode Shoulder Supraspinatus	
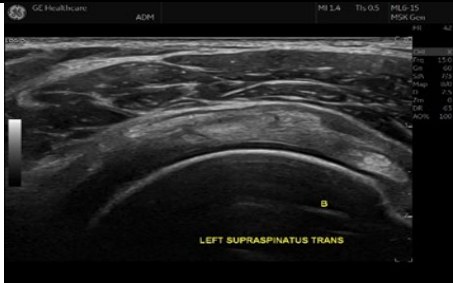

MSK	L3-12-D B-Mode Shoulder Supraspinatus Anterior	
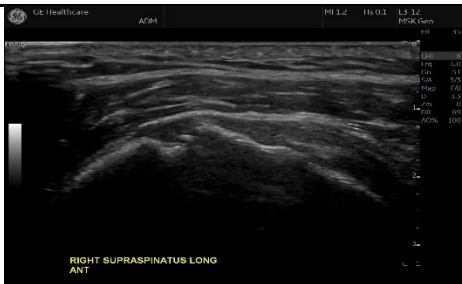

MSK	ML6-15-D B-Mode Shoulder Supraspinatus absent	
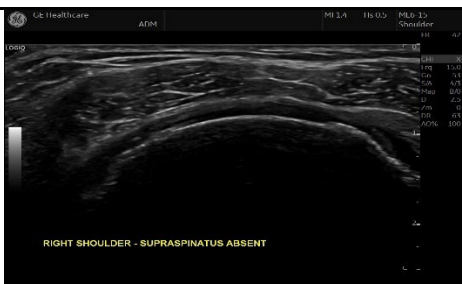

MSK	ML6-15-D B-Mode Shoulder Cuff	
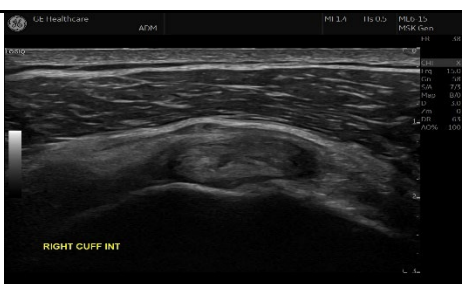

MSK	ML6-15-D B-Mode Shoulder Supraspinatus	

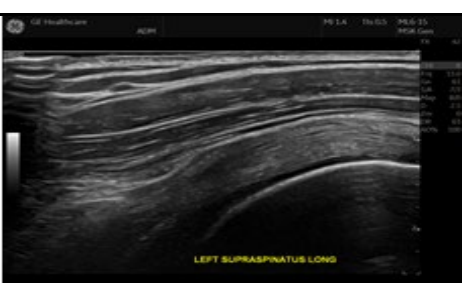

LOGIQ Fortis, cSound and Radiantflow are registered Trademarks of the General Electric Company. The LOGIQ Fortis is designed for compatibility with most commercially available Ultrasound contrast agents. Availability of these agents is subject to government regulation and approval. Contrast imaging should be performed within the approved indications for use of the contrast.
JB19029XX

LOGIQ Fortis™ Demo Disc Guide

MSK	L3-12-D B-Mode Shoulder Anterior Pouch	
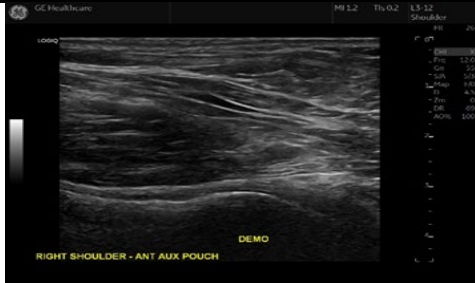

MSK	ML6-15-D B-Mode Shoulder Bursa	
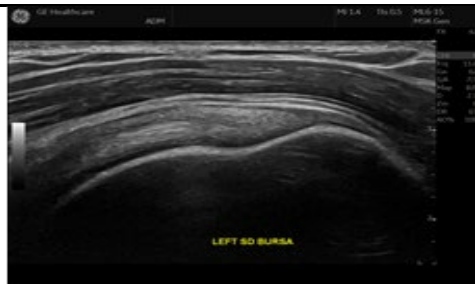

MSK	L6-24-D B-Mode with Virtual Convex Shoulder Supraspinatus	
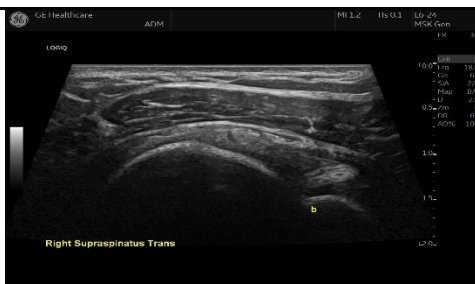

MSK	L3-12-D B-Mode Acromio-Clavicular Joint	
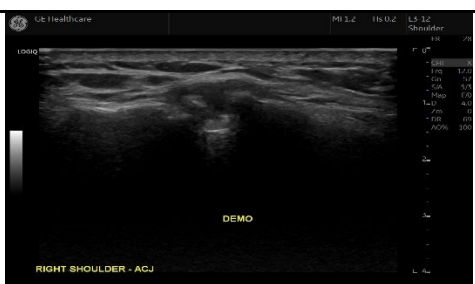

MSK	ML6-15-D B-Mode Shoulder Supraspinatus	

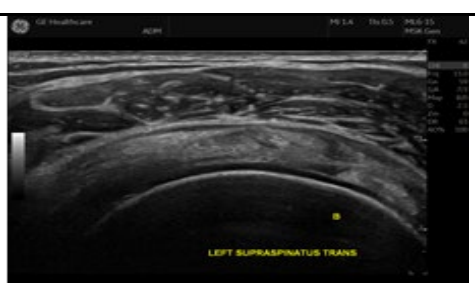

LOGIQ Fortis, cSound and Radiantflow are registered Trademarks of the General Electric Company. The LOGIQ Fortis is designed for compatibility with most commercially available Ultrasound contrast agents. Availability of these agents is subject to government regulation and approval. Contrast imaging should be performed within the approved indications for use of the contrast.

JB19029XX

LOGIQ Fortis™ Demo Disc Guide

MSK	L6-24-D B-Mode Acromio-Clavicular Joint	
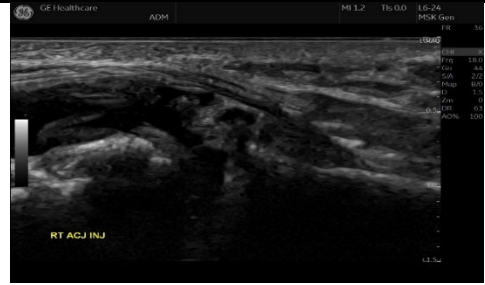

MSK	ML6-15-D B-Mode Acromio-Clavicular Joint	
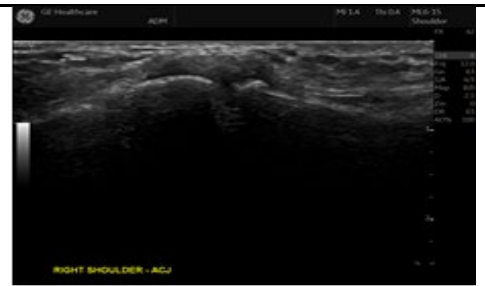

MSK	ML6-15-D B-Mode Shoulder Biceps	
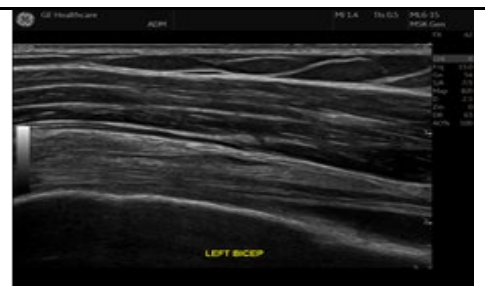

MSK	ML6-15-D PDI image Elbow Common Flexor Origin	
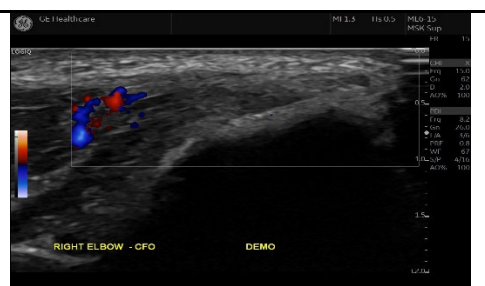

MSK	ML6-15-D B-Mode with Advanced SRI in Virtual Convex Elbow anterior joint	

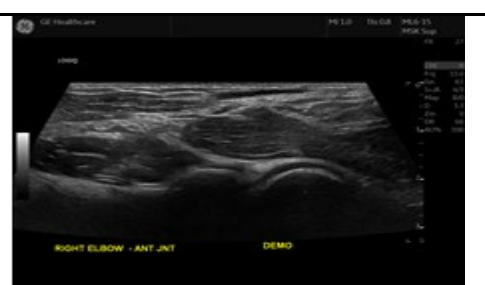

LOGIQ Fortis, cSound and Radiantflow are registered Trademarks of the General Electric Company. The LOGIQ Fortis is designed for compatibility with most commercially available Ultrasound contrast agents. Availability of these agents is subject to government regulation and approval. Contrast imaging should be performed within the approved indications for use of the contrast.

JB19029XX

LOGIQ Fortis™ Demo Disc Guide

MSK	L6-24-D B-Mode with Advanced SRI Elbow Common Flexor Origin	
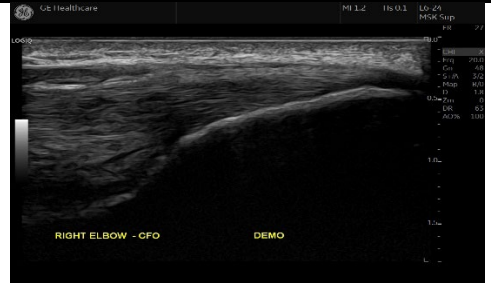

MSK	ML6-15-D B-Mode Elbow Common Extensor Tendon	
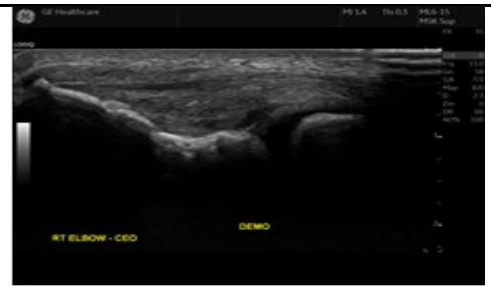

MSK	ML6-15-D B-Mode with Advanced SRI in Virtual Convex Elbow anterior joint image	
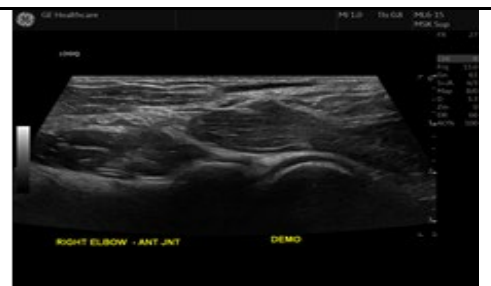

MSK	ML6-15-D B-Mode Elbow Anterior Biceps	
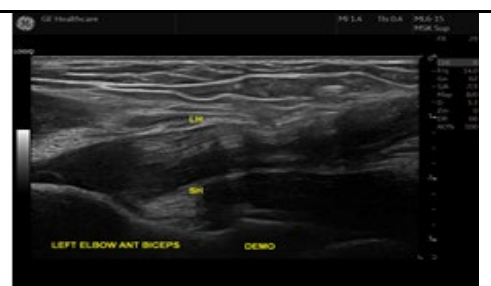

MSK	ML6-15-D B-Mode Elbow Anterior Biceps	

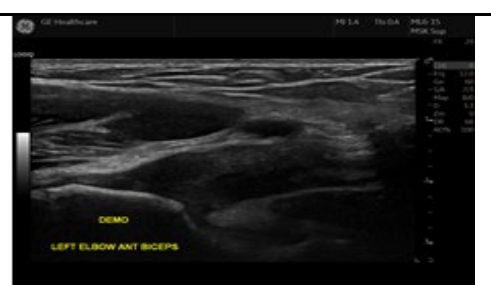

LOGIQ Fortis, cSound and Radiantflow are registered Trademarks of the General Electric Company. The LOGIQ Fortis is designed for compatibility with most commercially available Ultrasound contrast agents. Availability of these agents is subject to government regulation and approval. Contrast imaging should be performed within the approved indications for use of the contrast.
JB19029XX

LOGIQ Fortis™ Demo Disc Guide

MSK	ML6-15-D B-Mode CINE Elbow Anterior Biceps	
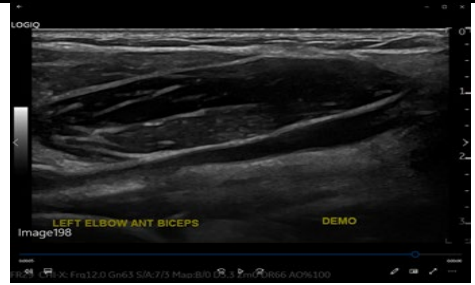

MSK	L6-24-D B-Mode Elbow lateral ligament complex	
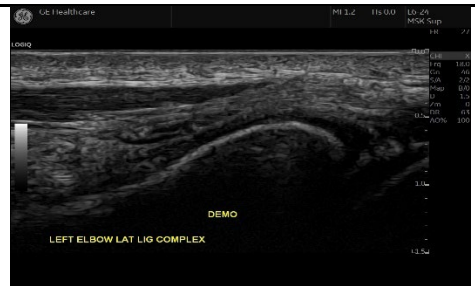

MSK	L6-24-D B-Mode Elbow Triceps insertion	
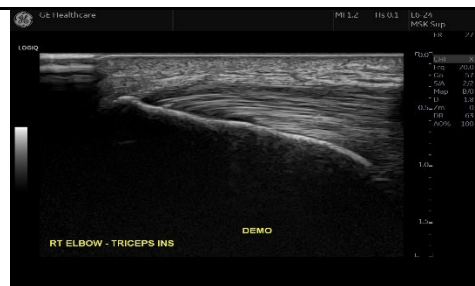

MSK	L6-24-D B-Mode Elbow Common Extensor Origin	
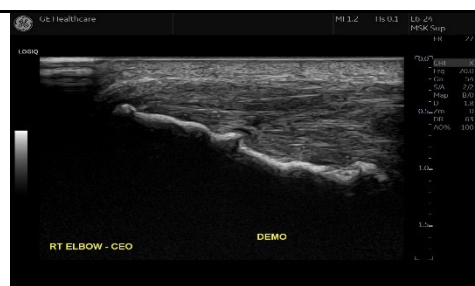

MSK	L6-24-D B-Mode Elbow Ulnar nerve	

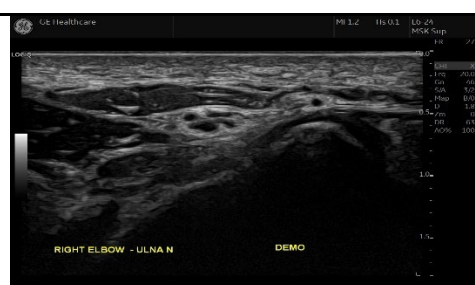

LOGIQ Fortis, cSound and Radiantflow are registered Trademarks of the General Electric Company. The LOGIQ Fortis is designed for compatibility with most commercially available Ultrasound contrast agents. Availability of these agents is subject to government regulation and approval. Contrast imaging should be performed within the approved indications for use of the contrast.
JB19029XX

LOGIQ Fortis™ Demo Disc Guide

MSK	L6-24-D B-Mode Wrist Median nerve	
------------	-----------------------------------	--

LOGIQ Fortis™ Demo Disc Guide

MSK	L6-24-D B-Mode Wrist Median nerve	
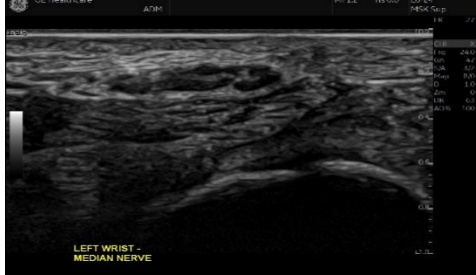

MSK	L6-24-D B-Mode Wrist Compartment 1	
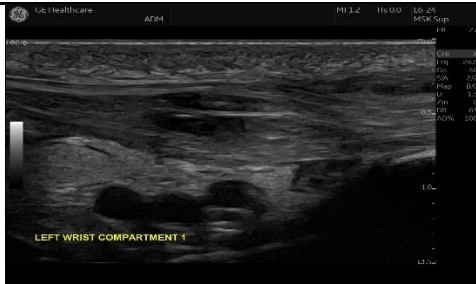

MSK	L6-24-D B-Mode Wrist Compartment 1	
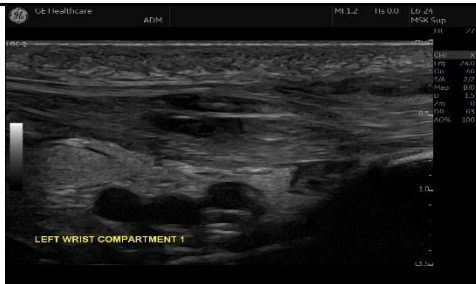

MSK	L6-24-D Color Flow with Radiantflow Wrist Compartment 1	
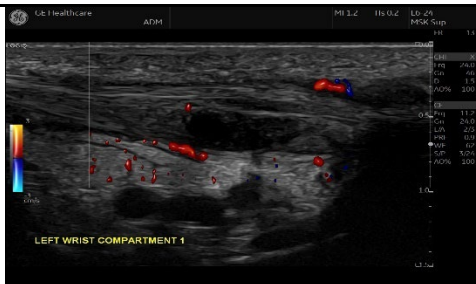

MSK	L6-24-D B-Mode Wrist Ulnar nerve	

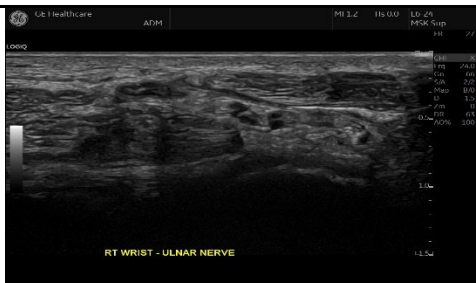

LOGIQ Fortis, cSound and Radiant^{flow} are registered Trademarks of the General Electric Company
The LOGIQ Fortis is designed for compatibility with most commercially available Ultrasound contrast
agents. Availability of these agents is subject to government regulation and approval. Contrast
imaging should be performed within the approved indications for use of the contrast.
JB19029XX

LOGIQ Fortis™ Demo Disc Guide

MSK	L6-24-D B-Mode Wrist Flexor Carpi Radialis	
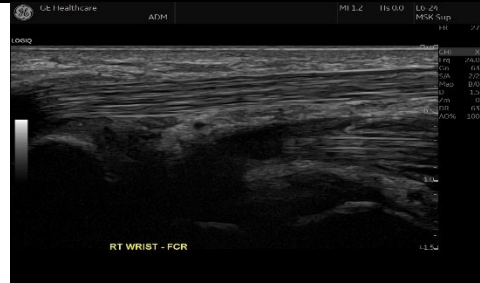

MSK	L6-24-D B-Mode Wrist Flexor Digitorum superficialis	
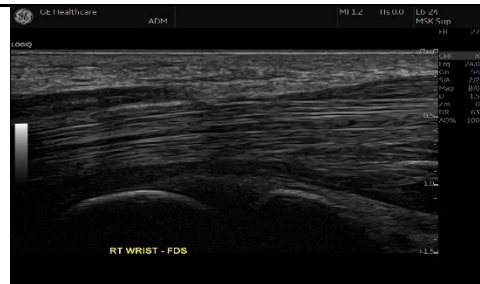

MSK	L6-24-D B-Mode Wrist Ulnar nerve	
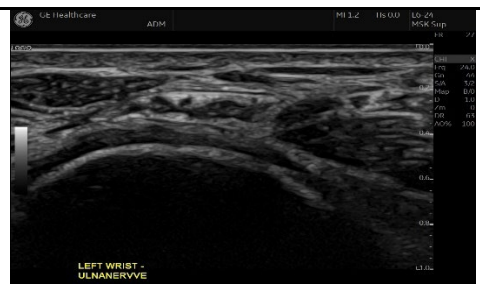

MSK	ML6-15-D B-Mode with Advanced SRI Wrist Volar Flexor Retinaculum	
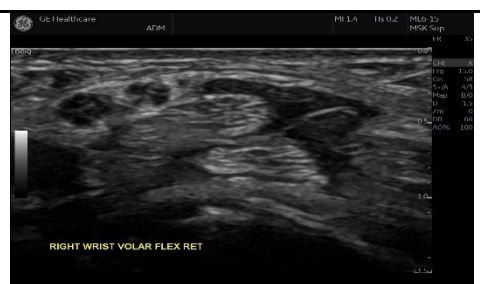

MSK	L6-24-D B-Mode Wrist Compartment 2	

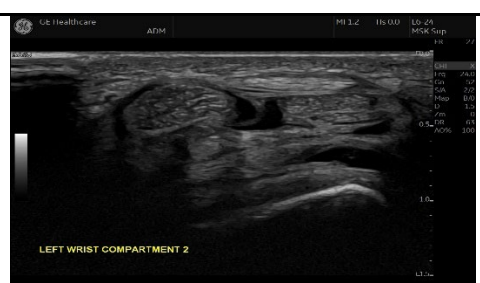

LOGIQ Fortis, cSound and Radiantflow are registered Trademarks of the General Electric Company. The LOGIQ Fortis is designed for compatibility with most commercially available Ultrasound contrast agents. Availability of these agents is subject to government regulation and approval. Contrast imaging should be performed within the approved indications for use of the contrast.

JB19029XX

LOGIQ Fortis™ Demo Disc Guide

MSK	L6-24-D B-Mode Wrist Ulnar-Carpal joint	
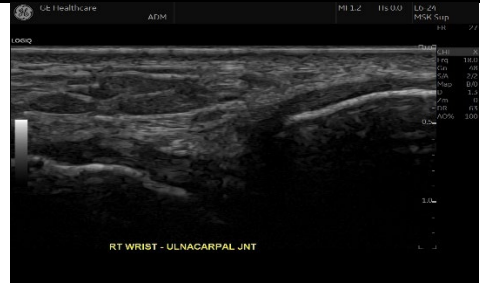

MSK	L6-24-D B-Mode Wrist Volar Median nerve	
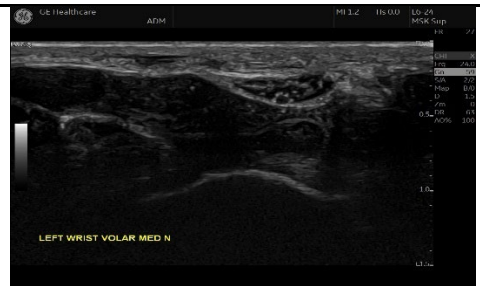

MSK	L6-24-D B-Mode Wrist Compartment 4	
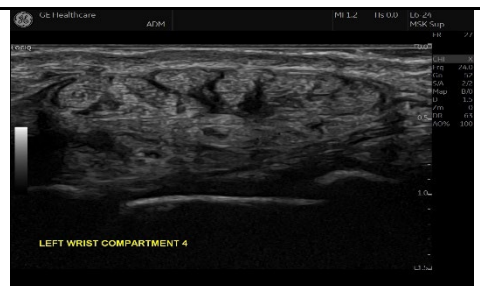

MSK	L6-24-D B-Mode Wrist Volar Median nerve	
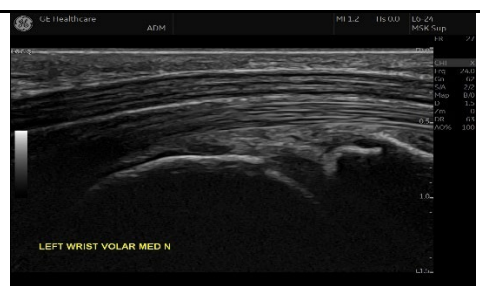

MSK	L6-24-D B-Mode Wrist Compartment 3-4	

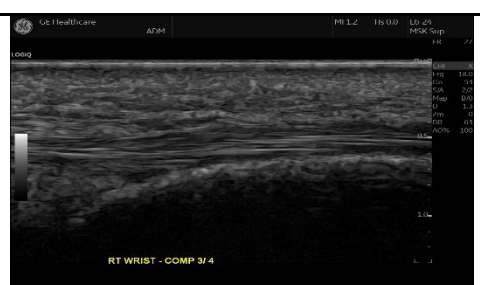

LOGIQ Fortis, cSound and Radiantflow are registered Trademarks of the General Electric Company. The LOGIQ Fortis is designed for compatibility with most commercially available Ultrasound contrast agents. Availability of these agents is subject to government regulation and approval. Contrast imaging should be performed within the approved indications for use of the contrast.
JB19029XX

LOGIQ Fortis™ Demo Disc Guide

MSK	L6-24-D B-Mode Wrist Compartment 3-4	
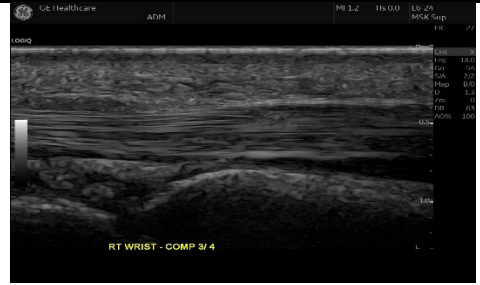

MSK	L6-24-D B-Mode with Advanced SRI Wrist Compartment 4-5	
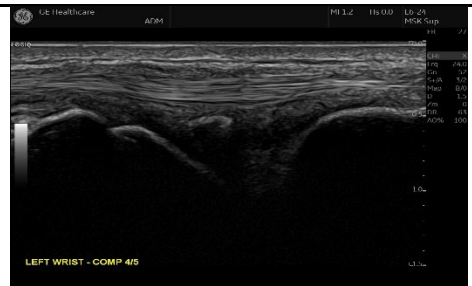

MSK	L6-24-D B-Mode Wrist Compartment 2	
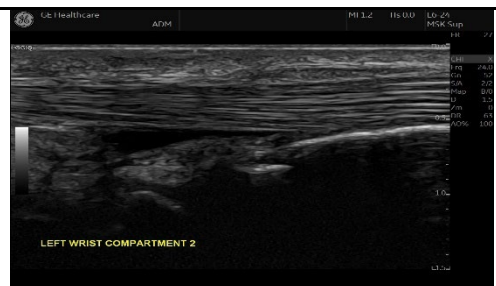

MSK	L6-24-D B-Mode Wrist Flexor Carpi Radialis	
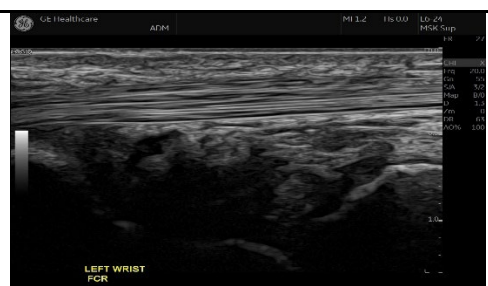

MSK	L6-24-D B-Mode CINE Wrist Compartment 1	

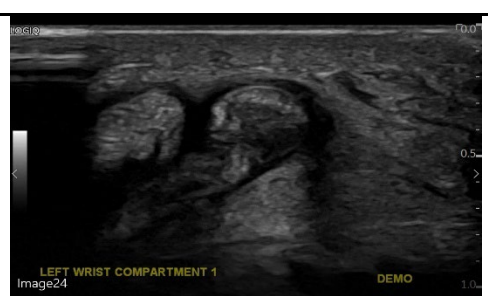

LOGIQ Fortis, cSound and Radiantflow are registered Trademarks of the General Electric Company. The LOGIQ Fortis is designed for compatibility with most commercially available Ultrasound contrast agents. Availability of these agents is subject to government regulation and approval. Contrast imaging should be performed within the approved indications for use of the contrast.

JB19029XX

LOGIQ Fortis™ Demo Disc Guide

MSK	L6-24-D B-Mode with Advanced SRI CINE Wrist MCPJ 3 rd Flexor	
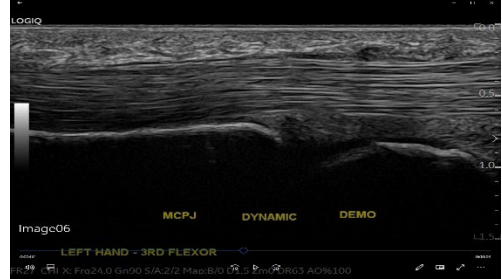

MSK	ML6-15-D B-Mode Umbilicus Dual view with and without patient strain	
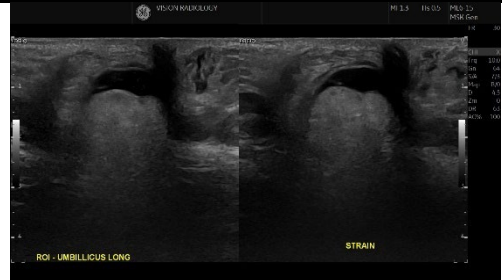

MSK	ML6-15-D B-Mode Umbilicus	
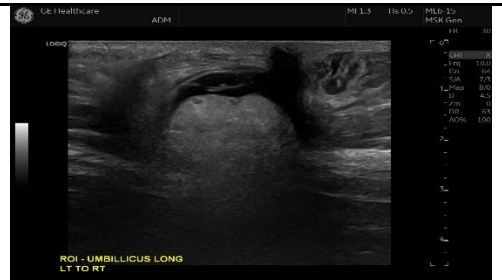

MSK	ML6-15-D B-Mode with Advanced SRI CINE with CTO active Inguinal Canal	
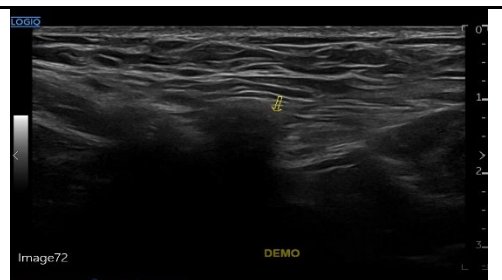

MSK	ML6-15-D B-Mode Umbilicus Dual view with and without probe compression	

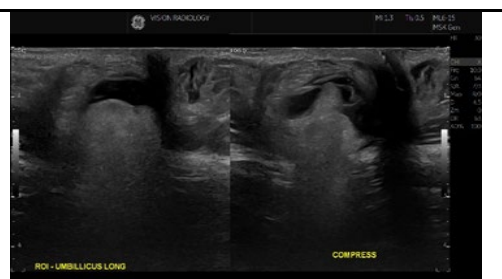

LOGIQ Fortis, cSound and Radiantflow are registered Trademarks of the General Electric Company. The LOGIQ Fortis is designed for compatibility with most commercially available Ultrasound contrast agents. Availability of these agents is subject to government regulation and approval. Contrast imaging should be performed within the approved indications for use of the contrast.

JB19029XX

LOGIQ Fortis™ Demo Disc Guide

MSK	ML6-15-D B-Mode with Advanced SRI CINE Inguinal Canal	
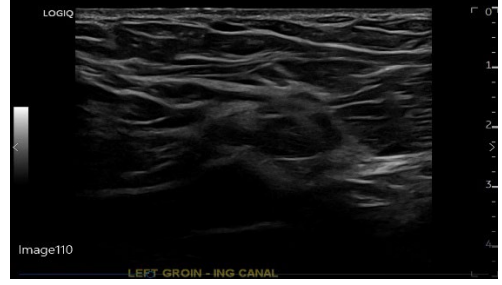

MSK	ML6-15-D B-Mode using Virtual Convex Groin image	
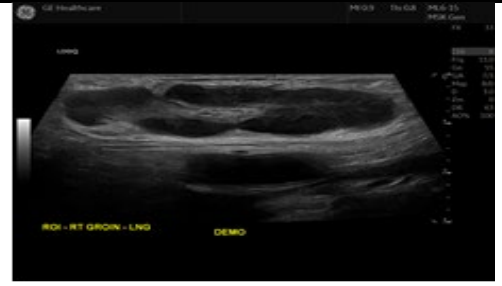

MSK	ML6-15-D B-Mode Groin image	
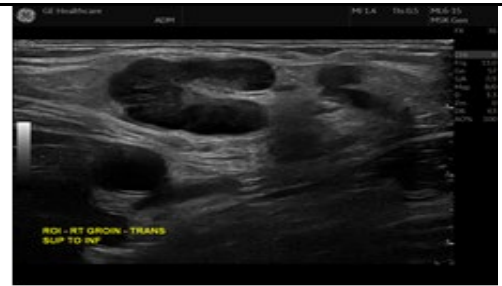

MSK	ML6-15-D B-Mode Groin image	
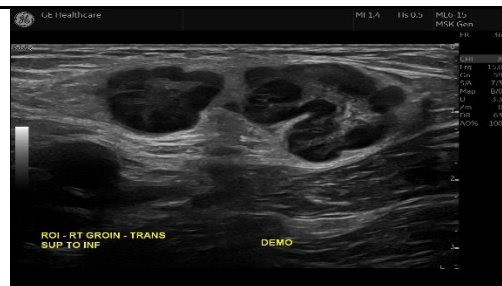

MSK	ML6-15-D MVI with Radiantflow CINE Groin image	

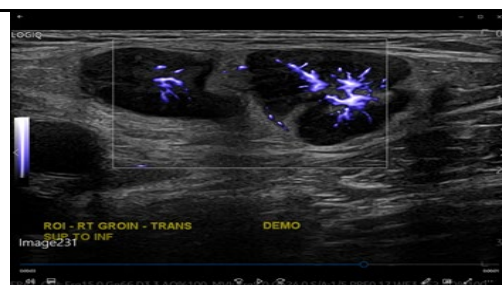

LOGIQ Fortis, cSound and Radiantflow are registered Trademarks of the General Electric Company. The LOGIQ Fortis is designed for compatibility with most commercially available Ultrasound contrast agents. Availability of these agents is subject to government regulation and approval. Contrast imaging should be performed within the approved indications for use of the contrast.

JB19029XX

LOGIQ Fortis™ Demo Disc Guide

MSK	ML6-15-D MVI with Radiantflow Groin image	
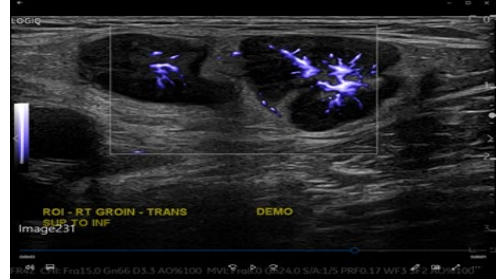

MSK	ML6-15-D MVI with Radiantflow Groin image	
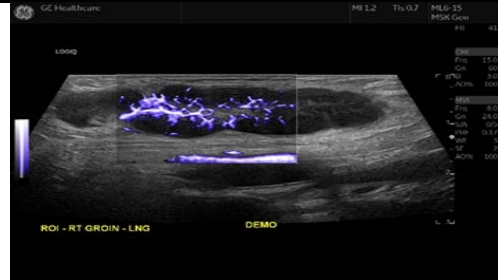

MSK	L6-24-D B-Mode with Virtual Convex Groin image	
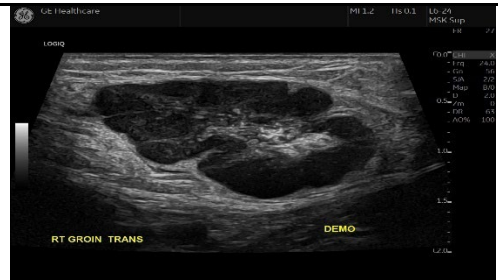

MSK	L6-24-D Color Flow with Radiantflow Groin image	
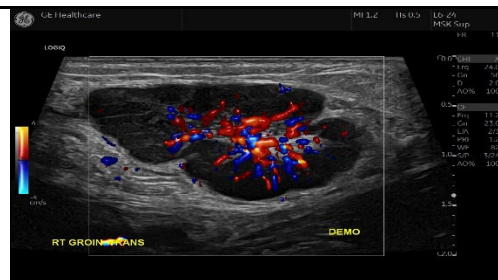

MSK	L6-24-D MVI with Radiantflow Groin image	

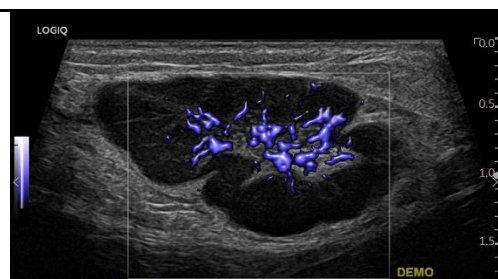

LOGIQ Fortis, cSound and Radiantflow are registered Trademarks of the General Electric Company. The LOGIQ Fortis is designed for compatibility with most commercially available Ultrasound contrast agents. Availability of these agents is subject to government regulation and approval. Contrast imaging should be performed within the approved indications for use of the contrast.
JB19029XX

LOGIQ Fortis™ Demo Disc Guide

MSK	L3-12-D B-Mode with Advanced SRI in Virtual Convex Hip Gluteus Minimus	
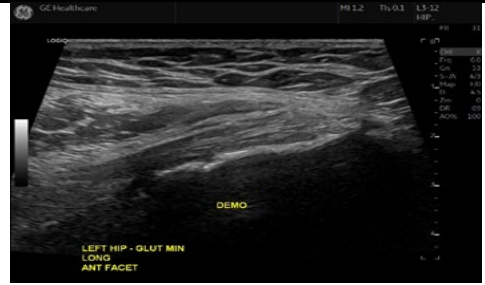

MSK	L3-12-D B-Mode with Advanced SRI in Virtual Convex Hip Anterior joint	
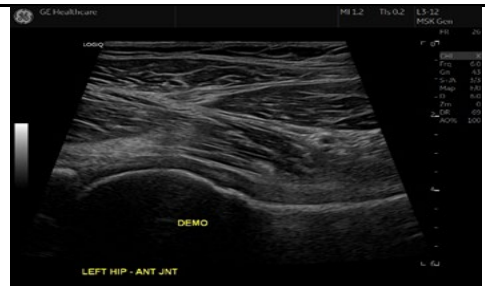

MSK	L3-12-D B-Mode with Advanced SRI in Virtual Convex Hip Gluteus Minimus insert	
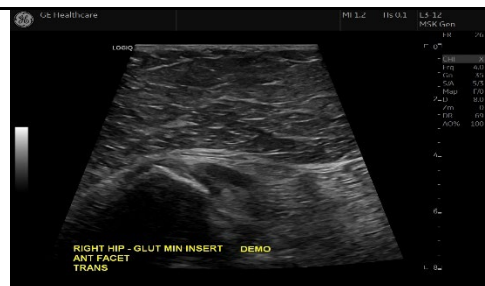

MSK	L3-12-D B-Mode with Advanced SRI in Virtual Convex Hip Gluteus Medius	
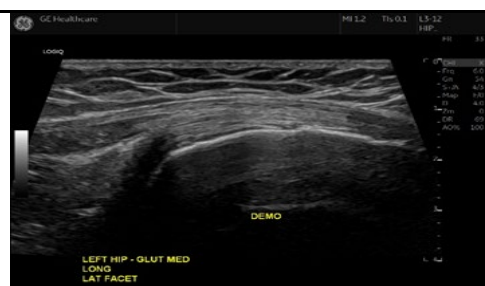

MSK	L3-12-D B-Mode with Advanced SRI in Virtual Convex Hip Trochanter Bursa	

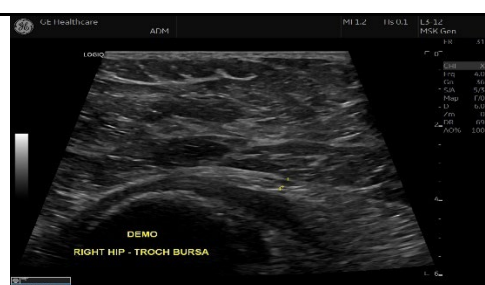

LOGIQ Fortis, cSound and Radiantflow are registered Trademarks of the General Electric Company. The LOGIQ Fortis is designed for compatibility with most commercially available Ultrasound contrast agents. Availability of these agents is subject to government regulation and approval. Contrast imaging should be performed within the approved indications for use of the contrast.
JB19029XX

LOGIQ Fortis™ Demo Disc Guide

MSK	L3-12-D B-Mode with Advanced SRI in Virtual Convex Hip Trochanter Bursa	
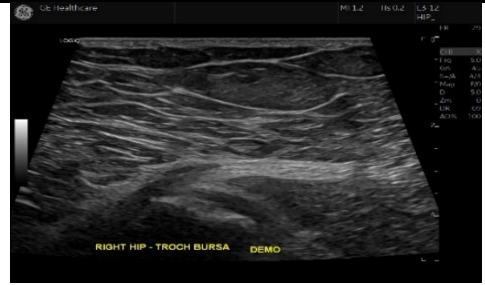

MSK	L3-12-D B-Mode Hip Gluteus Medius insert	
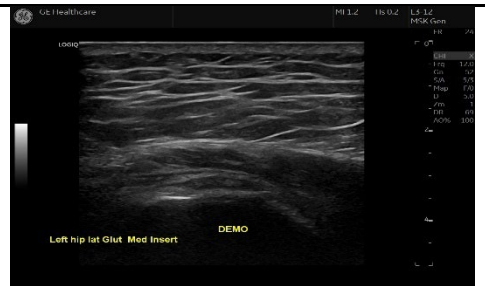

MSK	ML6-15-D B-Mode with Advanced SRI Hip Gluteus Medius	
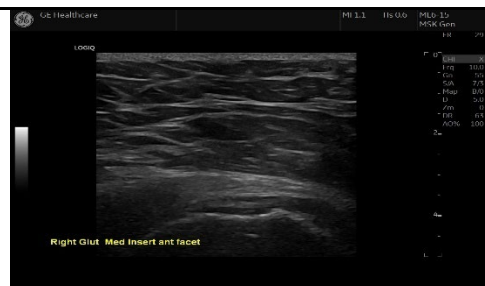

MSK	ML6-15-D B-Mode with Advanced SRI Hip Lateral Gluteus Medius	
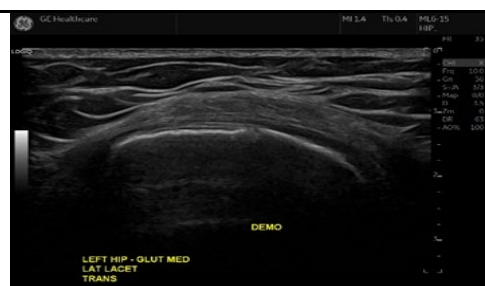

MSK	L3-12-D B-Mode Hip Gluteus Medius Insert	

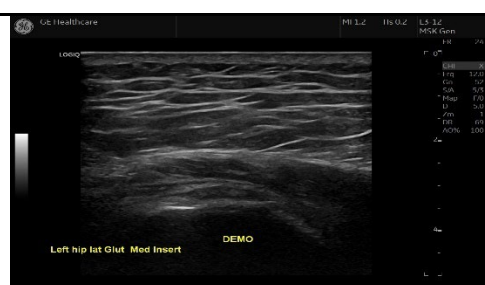

LOGIQ Fortis, cSound and Radiantflow are registered Trademarks of the General Electric Company. The LOGIQ Fortis is designed for compatibility with most commercially available Ultrasound contrast agents. Availability of these agents is subject to government regulation and approval. Contrast imaging should be performed within the approved indications for use of the contrast.

JB19029XX

LOGIQ Fortis™ Demo Disc Guide

MSK	L3-12-D B-Mode with Advanced SRI in Virtual Convex Hip Gluteus Medius Posterior	
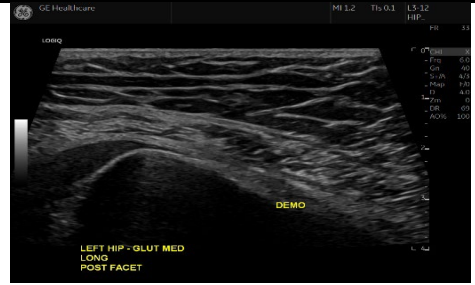

MSK	ML6-15-D B-Mode CINE Shoulder Subdeltoid Bursa	
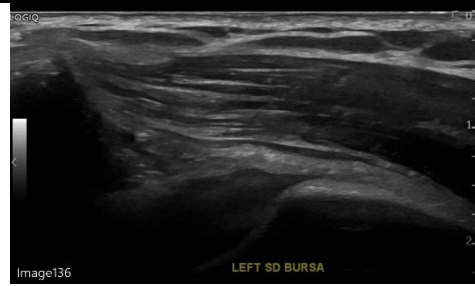

MSK	L3-12-D B-Mode Posterior Labrum	
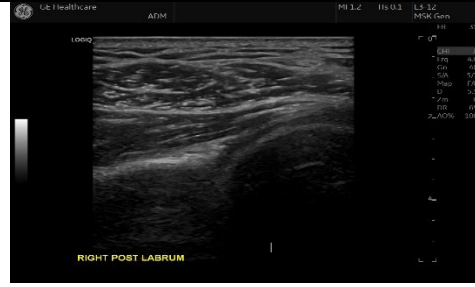

MSK	L3-12-D B-Mode with Advanced SRI in Virtual Convex Hip Anterior Joint	
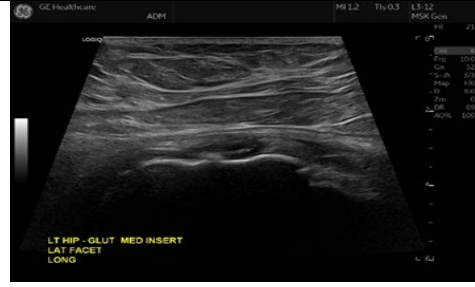

MSK	ML6-15-D B-Mode Hip Gluteus Medius Insert	

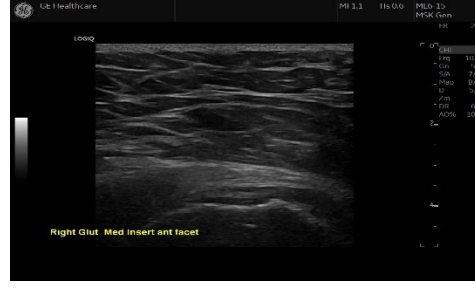

LOGIQ Fortis, cSound and Radiantflow are registered Trademarks of the General Electric Company. The LOGIQ Fortis is designed for compatibility with most commercially available Ultrasound contrast agents. Availability of these agents is subject to government regulation and approval. Contrast imaging should be performed within the approved indications for use of the contrast.
JB19029XX

LOGIQ Fortis™ Demo Disc Guide

MSK	L3-12-D B-Mode with Advanced SRI in Virtual Convex Hip Anterior Joint	
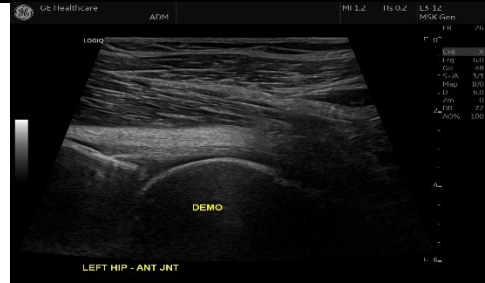

MSK	L3-12-D B-Mode with CTO in Virtual Convex Hip Anterior Joint	
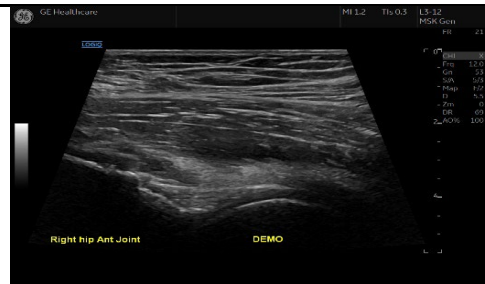

MSK	L3-12-D B-Mode Hip Gluteus Minimus Insert	
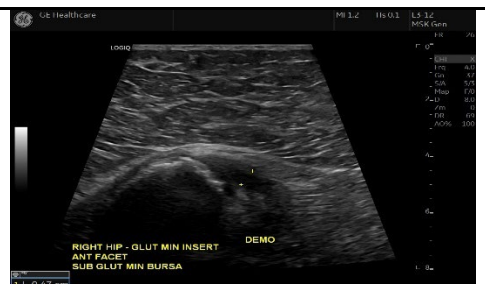

MSK	L3-12-D B-Mode Hip Anterior joint with Advanced SRI in Virtual Convex	
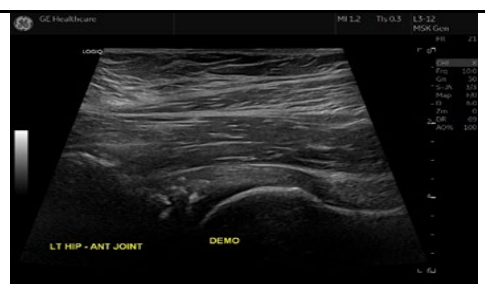

MSK	L3-12-D B-Mode Hip Anterior joint with Advanced SRI in Virtual Convex	

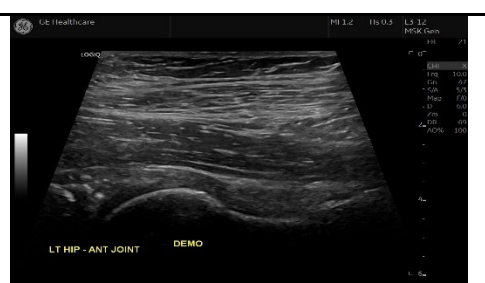

LOGIQ Fortis, cSound and Radiantflow are registered Trademarks of the General Electric Company. The LOGIQ Fortis is designed for compatibility with most commercially available Ultrasound contrast agents. Availability of these agents is subject to government regulation and approval. Contrast imaging should be performed within the approved indications for use of the contrast.

JB19029XX

LOGIQ Fortis™ Demo Disc Guide

MSK	L3-12-D B-Mode Hip lateral Gluteus Minimus Insert	
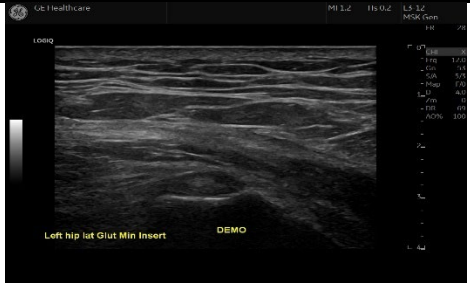

MSK	L3-12-D B-Mode Hip with Advanced SRI lateral Gluteus Medius Insert	
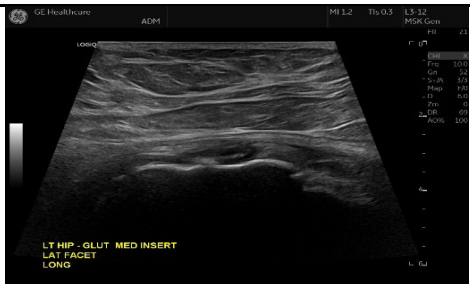

MSK	ML6-15-D B-Mode Hip	
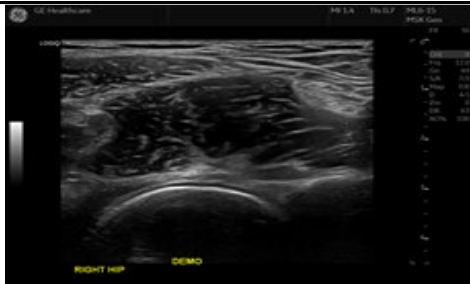

MSK	ML6-15-D B-Mode Hip Anterior with Advanced SRI	
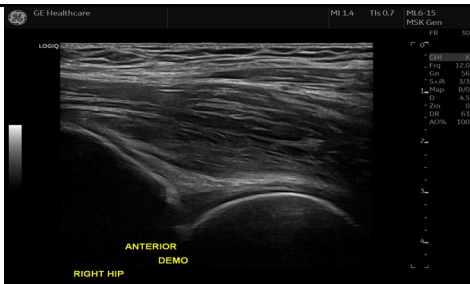

MSK	ML6-15-D B-Mode Hip	

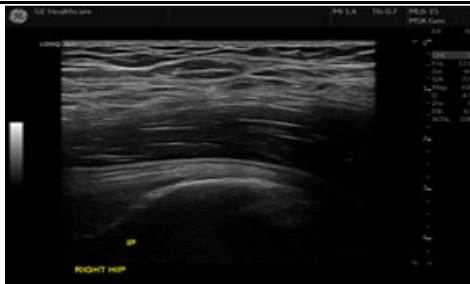

LOGIQ Fortis, cSound and Radiantflow are registered Trademarks of the General Electric Company. The LOGIQ Fortis is designed for compatibility with most commercially available Ultrasound contrast agents. Availability of these agents is subject to government regulation and approval. Contrast imaging should be performed within the approved indications for use of the contrast.
JB19029XX

LOGIQ Fortis™ Demo Disc Guide

MSK	ML6-15-D B-Mode Hip Gluteus Medius Lateral	
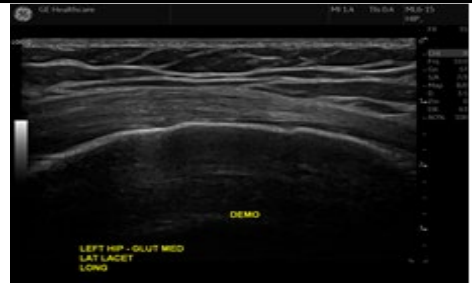

MSK	L3-12-D B-Mode in Virtual Convex with Advanced SRI Hip	
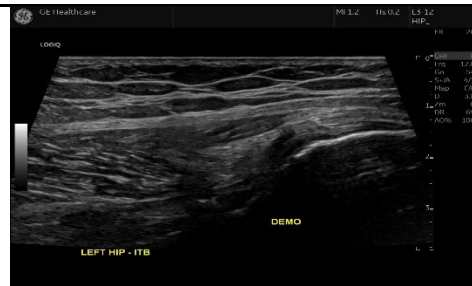

MSK	ML6-15-D B-Mode in Virtual Convex Hip Anterior Joint	
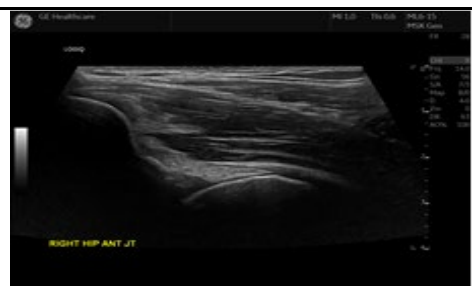

MSK	L3-12-D B-Mode in Virtual Convex with CTO Hip Anterior Joint	
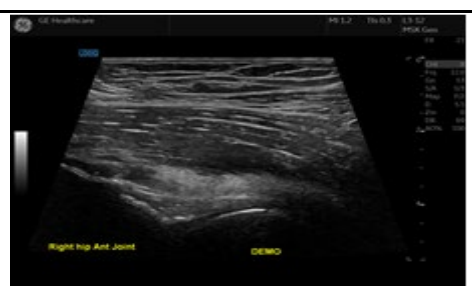

MSK	ML6-15-D B-Mode with Advanced SRI Knee Quadriceps Tendon	

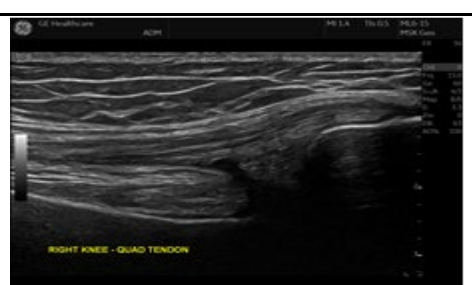

LOGIQ Fortis, cSound and Radiantflow are registered Trademarks of the General Electric Company. The LOGIQ Fortis is designed for compatibility with most commercially available Ultrasound contrast agents. Availability of these agents is subject to government regulation and approval. Contrast imaging should be performed within the approved indications for use of the contrast.

JB19029XX

LOGIQ Fortis™ Demo Disc Guide

MSK	ML6-15-D B-Mode with CTO active Leg Medial Gastrocnemius	
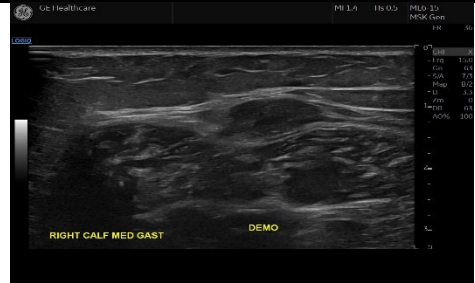

MSK	ML6-15-D B-Mode LOGIQ View Leg Medial Gastrocnemius	
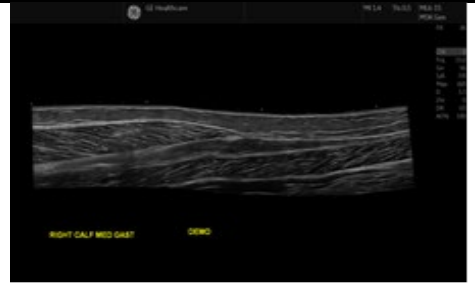

MSK	ML6-15-D B-Mode with CTO active in Virtual Convex Knee Popliteal Fossa	
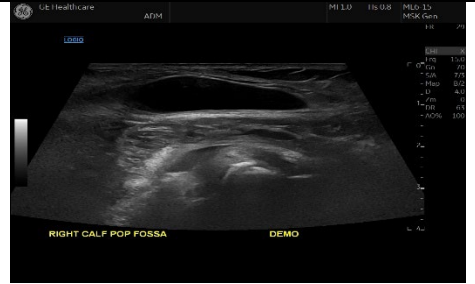

MSK	ML6-15-D B-Mode in Virtual Convex with CTO active Leg Medial Gastrocnemius	
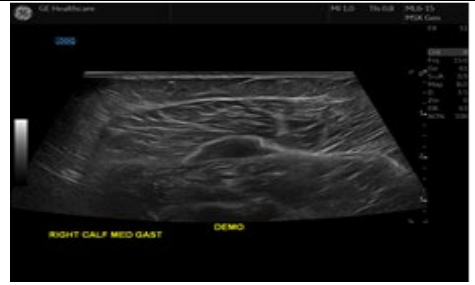

MSK	ML6-15-D B-Mode with Advanced SRI Achilles insert	

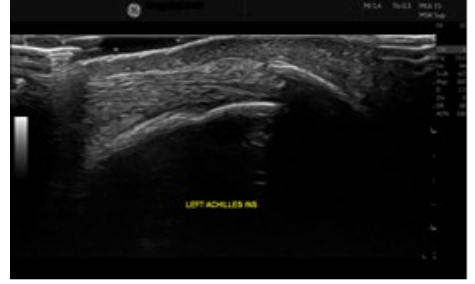

LOGIQ Fortis, cSound and Radiantflow are registered Trademarks of the General Electric Company. The LOGIQ Fortis is designed for compatibility with most commercially available Ultrasound contrast agents. Availability of these agents is subject to government regulation and approval. Contrast imaging should be performed within the approved indications for use of the contrast.
JB19029XX

LOGIQ Fortis™ Demo Disc Guide

MSK	L6-24-D B-Mode Ankle Calcaneofibular ligament	
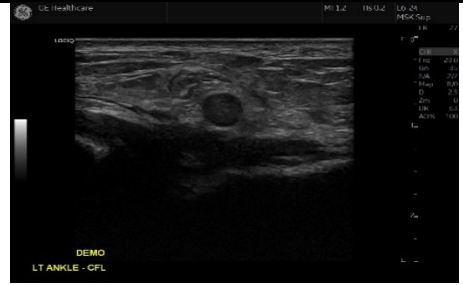

MSK	ML6-15-D B-Mode with Advanced SRI Knee MCL	
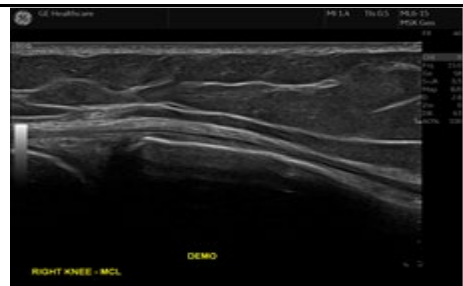

MSK	L6-24-D B-Mode Ankle Anterior Inferior Tibio-Fibular Ligament	
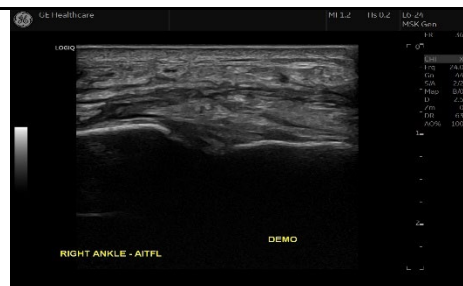

MSK	L6-24-D B-Mode Ankle Medial Tibial	
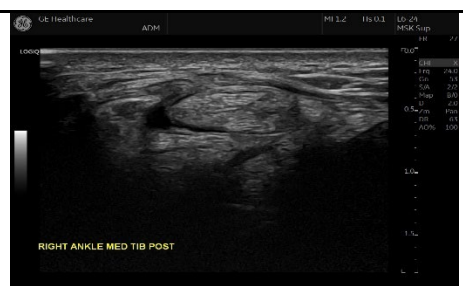

MSK	L6-24-D B-Mode Ankle Anterior Tibio-Fibular Ligament	

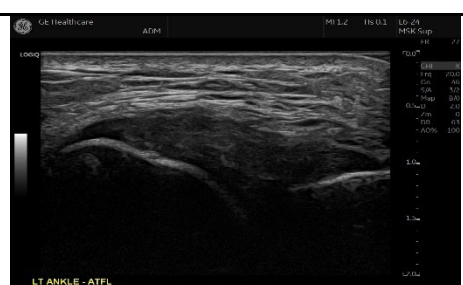

LOGIQ Fortis, cSound and Radiantflow are registered Trademarks of the General Electric Company. The LOGIQ Fortis is designed for compatibility with most commercially available Ultrasound contrast agents. Availability of these agents is subject to government regulation and approval. Contrast imaging should be performed within the approved indications for use of the contrast.

JB19029XX

LOGIQ Fortis™ Demo Disc Guide

MSK	L6-24-D B-Mode in Virtual Convex Ankle Extensor Digitorum Longus	
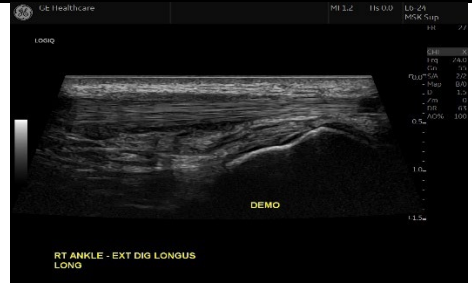

MSK	L6-24-D B-Mode Ankle Peroneus Brevis Tendon	
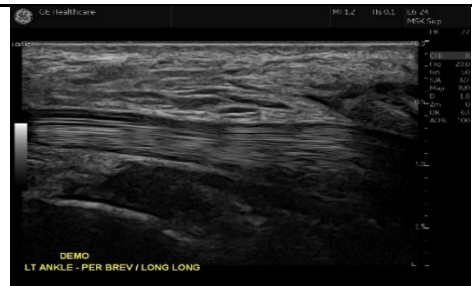

MSK	L6-24-D B-Mode Ankle Anterior Inferior Tibiofibular Ligament	
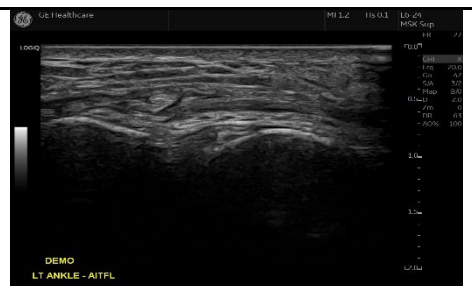

MSK	L6-24-D B-Mode Ankle Deltoid Ligament Complex Anterior	
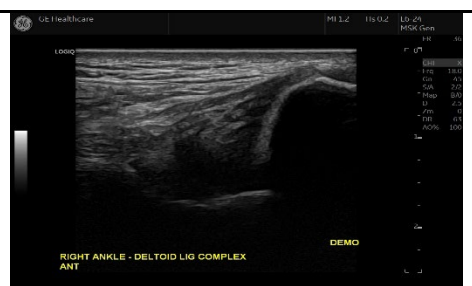

MSK	L6-24-D B-Mode Ankle Deltoid Ligament Complex Mid	

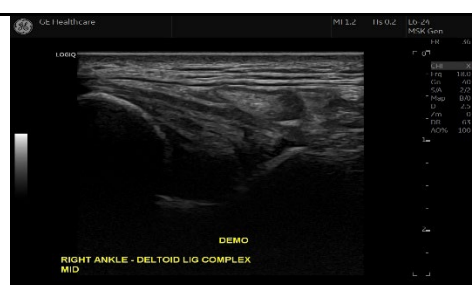

LOGIQ Fortis, cSound and Radiantflow are registered Trademarks of the General Electric Company. The LOGIQ Fortis is designed for compatibility with most commercially available Ultrasound contrast agents. Availability of these agents is subject to government regulation and approval. Contrast imaging should be performed within the approved indications for use of the contrast.
JB19029XX

LOGIQ Fortis™ Demo Disc Guide

MSK	L6-24-D B-Mode Ankle Calcaneofibular Ligament	
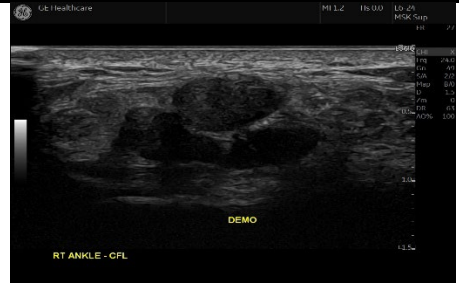

MSK	ML6-15-D Ankle B-Mode Extensor Digitorum Longus	
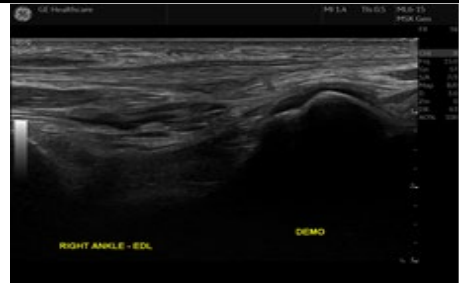

MSK	L6-24-D Ankle B-Mode Flexor Hallucis Longus	
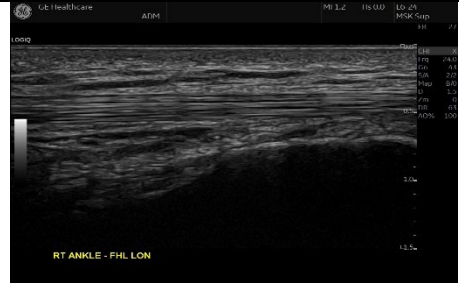

MSK	ML6-15-D Ankle B-Mode Achilles Insertion	
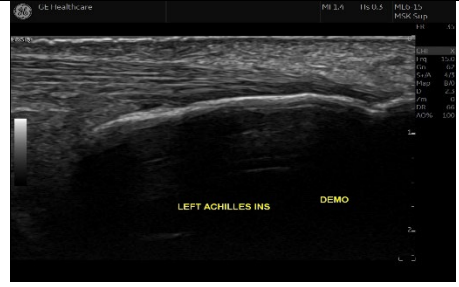

MSK	ML6-15-D Ankle B-Mode Achilles Insertion Medial	

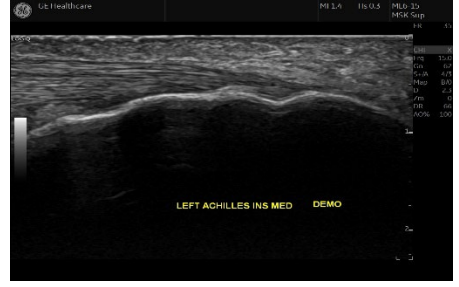

LOGIQ Fortis, cSound and Radiantflow are registered Trademarks of the General Electric Company. The LOGIQ Fortis is designed for compatibility with most commercially available Ultrasound contrast agents. Availability of these agents is subject to government regulation and approval. Contrast imaging should be performed within the approved indications for use of the contrast.
JB19029XX

LOGIQ Fortis™ Demo Disc Guide

MSK	L6-24-D Ankle B-Mode Lateral Peroneal Longus/Peroneal Brevis	
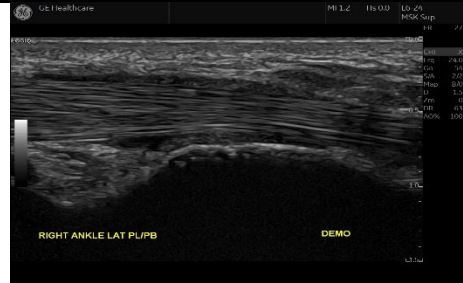

MSK	ML6-15-D Ankle B-Mode Achilles Insertion	
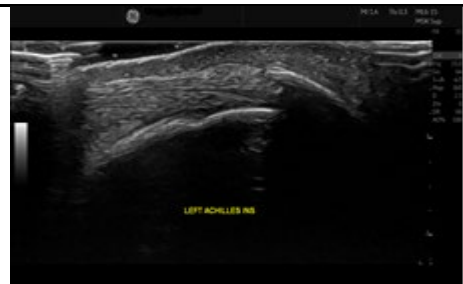

MSK	L6-24-D Ankle B-Mode Lateral Peroneal Longus/Peroneal Brevis	
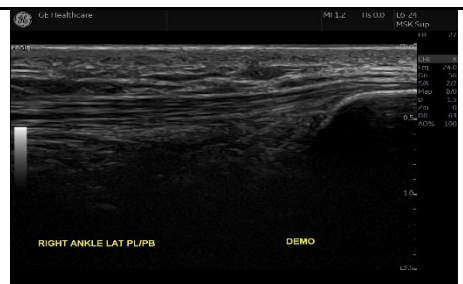

MSK	L3-12-D Ankle B-Mode Achilles Longitudinal	
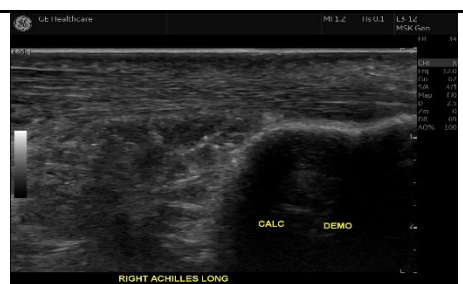

MSK	L3-12-D Ankle B-Mode Achilles Longitudinal	

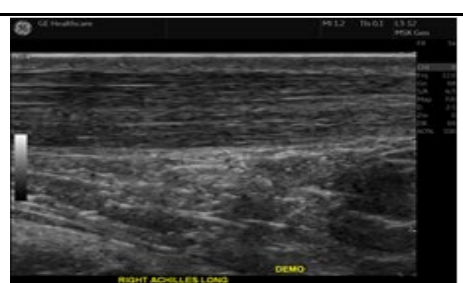

LOGIQ Fortis, cSound and Radiantflow are registered Trademarks of the General Electric Company. The LOGIQ Fortis is designed for compatibility with most commercially available Ultrasound contrast agents. Availability of these agents is subject to government regulation and approval. Contrast imaging should be performed within the approved indications for use of the contrast.

JB19029XX

LOGIQ Fortis™ Demo Disc Guide

MSK	L6-24-D Ankle B-Mode Posterior Tibial Nerve	
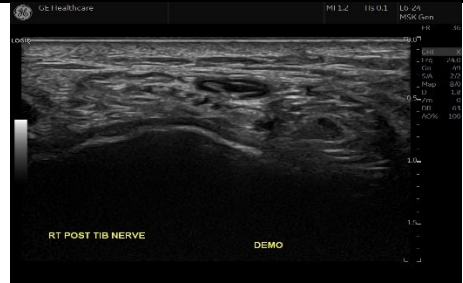

MSK	ML6-15-D Foot B-Mode Metatarsal Phalangeal Joint	
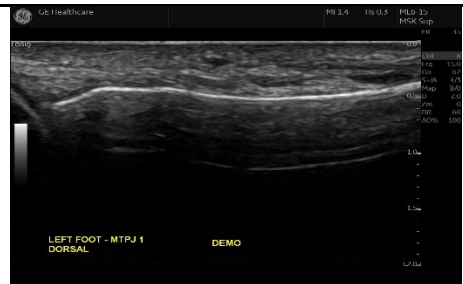

MSK	ML6-15-D Foot B-Mode Metatarsal Phalangeal Joint	
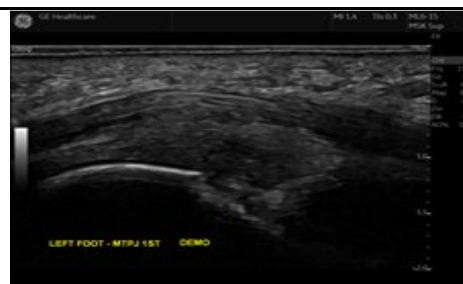

MSK	ML6-15-D Foot B-Mode Metatarsal Phalangeal Joint	
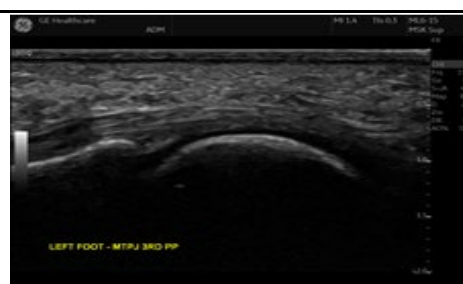

MSK	ML6-15-D Dorsal Foot with Color Doppler	

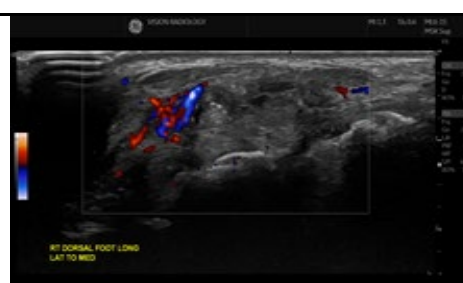

LOGIQ Fortis, cSound and Radiantflow are registered Trademarks of the General Electric Company. The LOGIQ Fortis is designed for compatibility with most commercially available Ultrasound contrast agents. Availability of these agents is subject to government regulation and approval. Contrast imaging should be performed within the approved indications for use of the contrast.
JB19029XX

LOGIQ Fortis™ Demo Disc Guide

MSK	ML6-15-D Dorsal Foot lesion with MVI	
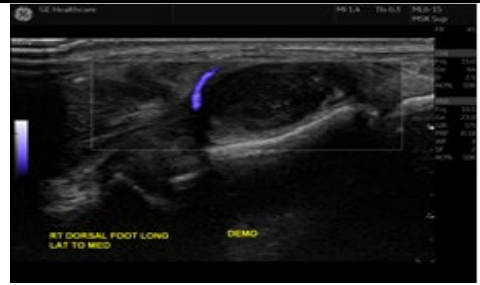

MSK	ML6-15-D Dorsal Foot lesion B-Mode	
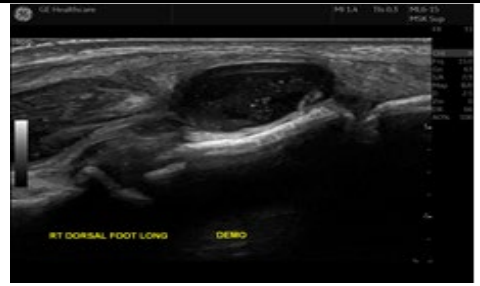

MSK	Photo Assistant heel	
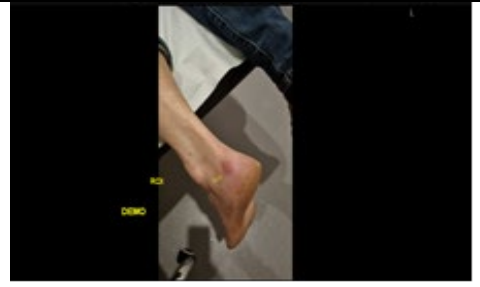

MSK	ML6-15-D Dorsal Foot B-Mode	
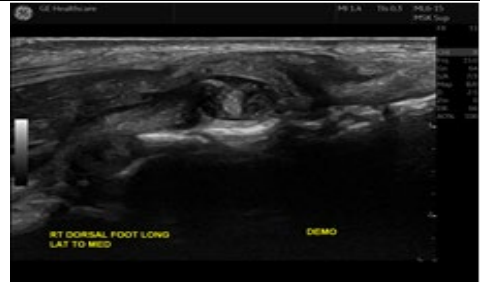

MSK	ML6-15-D Dorsal Foot B-Mode	

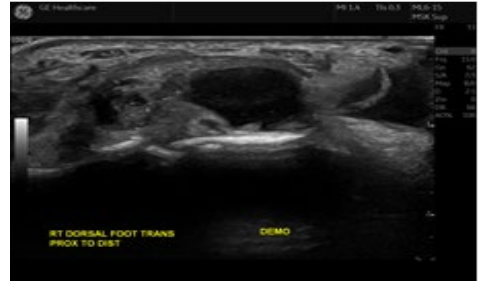

LOGIQ Fortis, cSound and Radiantflow are registered Trademarks of the General Electric Company. The LOGIQ Fortis is designed for compatibility with most commercially available Ultrasound contrast agents. Availability of these agents is subject to government regulation and approval. Contrast imaging should be performed within the approved indications for use of the contrast.
JB19029XX

LOGIQ Fortis™ Demo Disc Guide

MSK	L3-12-D Foot B-Mode Plantar Fascia	
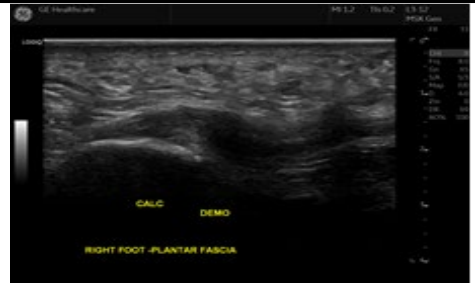

MSK	ML6-15-D Foot B-Mode Metatarsal Phalangeal Joint	
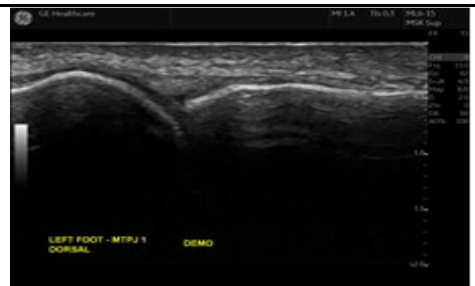

MSK	ML6-15-D Foot B-Mode Metatarsal Phalangeal Joint	
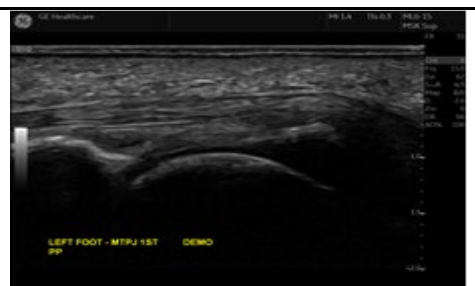

MSK	L6-24-D Ankle B-Mode Brevis Tendon	
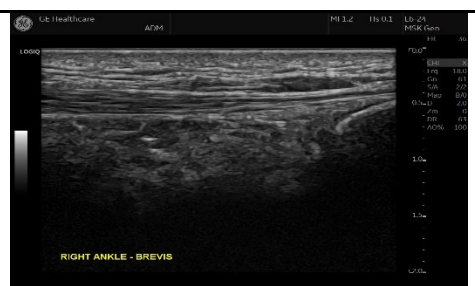

MSK	L6-24-D Elbow Lateral Common Extensor Origin	

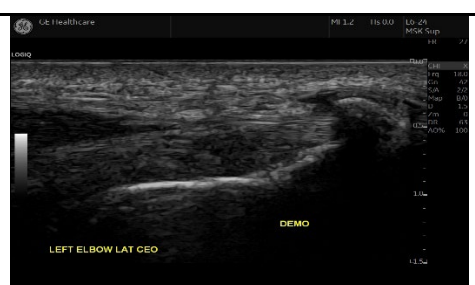

LOGIQ Fortis, cSound and Radiantflow are registered Trademarks of the General Electric Company. The LOGIQ Fortis is designed for compatibility with most commercially available Ultrasound contrast agents. Availability of these agents is subject to government regulation and approval. Contrast imaging should be performed within the approved indications for use of the contrast.
JB19029XX

LOGIQ Fortis™ Demo Disc Guide

MSK	ML6-15-D Dorsal Foot B-Mode	
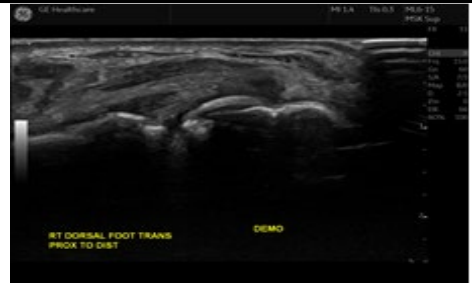

MSK	L6-24-D Cheek B-Mode cine Lateral to lip	
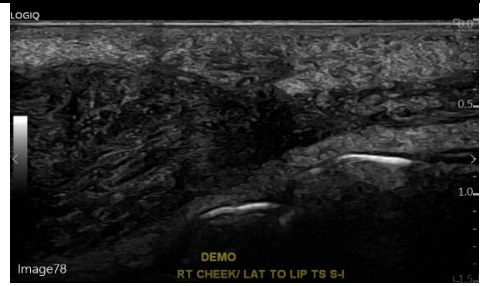

MSK	L6-24-D Cheek with MVI right and left comparison	
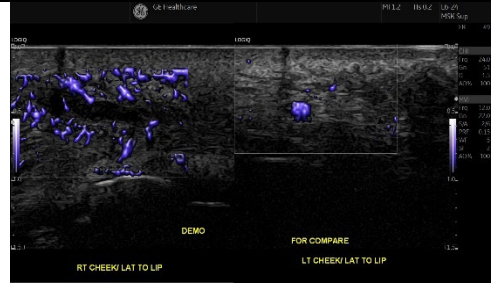

MSK	L6-24-D Cheek B-Mode Lateral to lip	

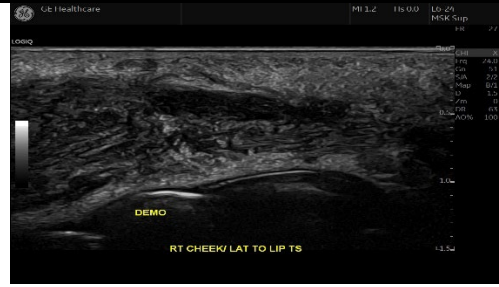

LOGIQ Fortis, cSound and Radiantflow are registered Trademarks of the General Electric Company. The LOGIQ Fortis is designed for compatibility with most commercially available Ultrasound contrast agents. Availability of these agents is subject to government regulation and approval. Contrast imaging should be performed within the approved indications for use of the contrast.
JB19029XX

LOGIQ Fortis™ Demo Disc Guide

EXAM	IMAGE DESCRIPTION	IMAGE
Small Parts	Neck B-Mode with Advanced SRI Anterior Triangle ML6-15-D	
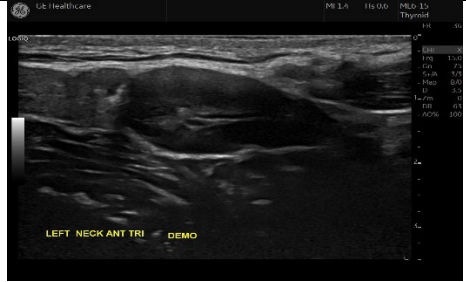

Small Parts	Neck Color Flow with Radiantflow Anterior Triangle ML6-15-D	
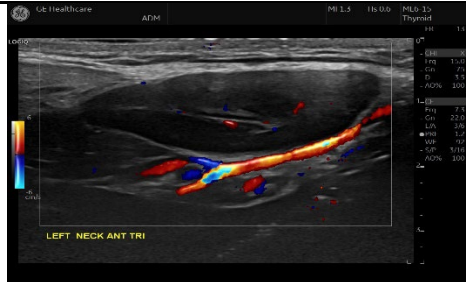

Small Parts	Neck Color Flow cine with Radiantflow in Lymph node L2-9-D	
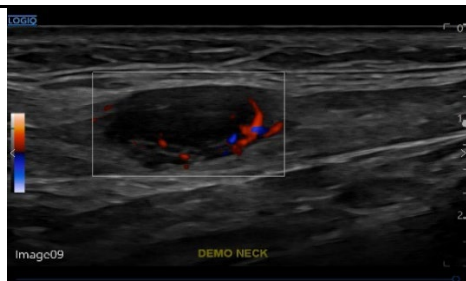

Small Parts	Neck MVI cine capture with Radiantflow in Lymph node L8-18i-D	

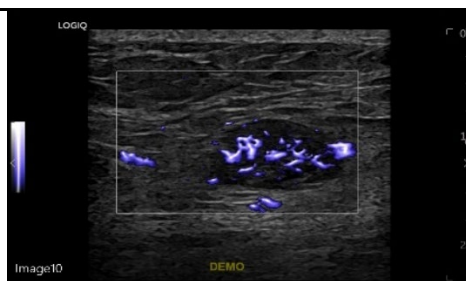

LOGIQ Fortis, cSound and Radiantflow are registered Trademarks of the General Electric Company. The LOGIQ Fortis is designed for compatibility with most commercially available Ultrasound contrast agents. Availability of these agents is subject to government regulation and approval. Contrast imaging should be performed within the approved indications for use of the contrast.

JB19029XX

LOGIQ Fortis™ Demo Disc Guide

Small Parts	Neck MVI cine with Radiant ^{flow} in Lymph node L8-18i-D	 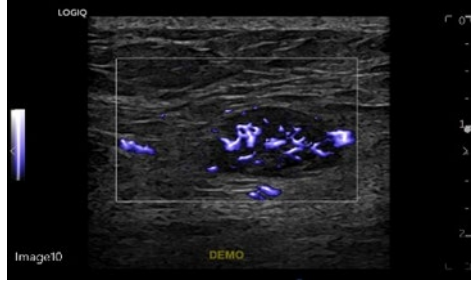 A B-mode ultrasound image of a lymph node in the neck. A white rectangular box highlights a region of the node. Overlaid on this region is a color-coded flow map (Radiantflow) showing blue and red areas, indicating blood flow. The text 'Image10' and 'DEMO' are visible at the bottom left and center respectively.
Small Parts	Thyroid B-Mode in Virtual Convex using Advanced SRI L3-12-D	 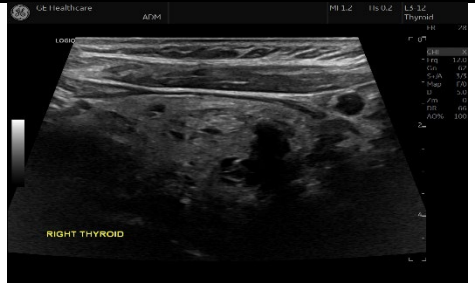 A B-mode ultrasound image of a thyroid gland in a virtual convex view. The image shows the internal structure of the thyroid. The text 'RIGHT THYROID' is visible at the bottom center. Technical parameters are listed on the right side of the screen.
Small Parts	Thyroid B-Mode in Virtual Convex using Advanced SRI ML6-15-D	 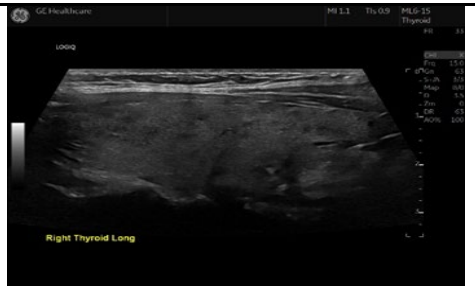 A B-mode ultrasound image of a thyroid gland in a virtual convex view. The image shows the internal structure of the thyroid. The text 'Right Thyroid Long' is visible at the bottom center. Technical parameters are listed on the right side of the screen.
Small Parts	Thyroid B-Mode using Advanced SRI L3-12-D	 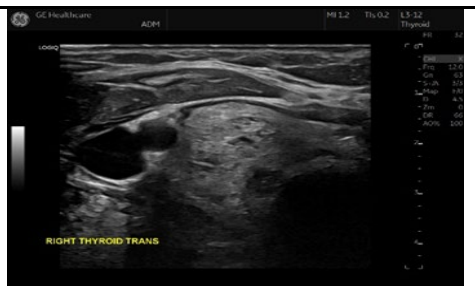 A B-mode ultrasound image of a thyroid gland in a virtual convex view. The image shows the internal structure of the thyroid. The text 'RIGHT THYROID TRANS' is visible at the bottom center. Technical parameters are listed on the right side of the screen.
Small Parts	Thyroid B-Mode using Advanced SRI ML6-15-D	 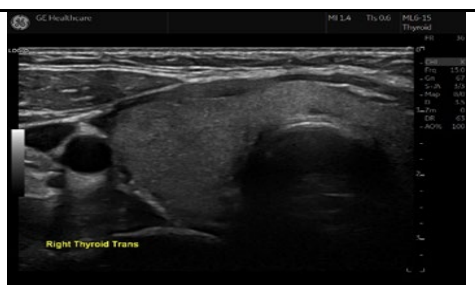 A B-mode ultrasound image of a thyroid gland in a virtual convex view. The image shows the internal structure of the thyroid. The text 'Right Thyroid Trans' is visible at the bottom center. Technical parameters are listed on the right side of the screen.

LOGIQ Fortis, cSound and Radiant^{flow} are registered Trademarks of the General Electric Company. The LOGIQ Fortis is designed for compatibility with most commercially available Ultrasound contrast agents. Availability of these agents is subject to government regulation and approval. Contrast imaging should be performed within the approved indications for use of the contrast.
JB19029XX

LOGIQ Fortis™ Demo Disc Guide

Small Parts	Thyroid Isthmus B-Mode using Advanced SRI ML6-15-D	
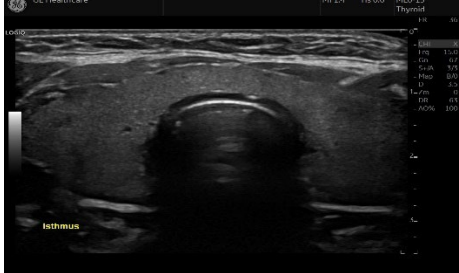

Small Parts	L6-24-D Thyroid B-Mode in Virtual Convex using Advanced SRI	
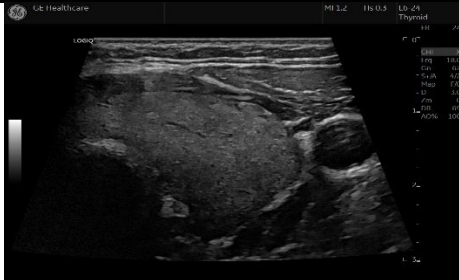

Small Parts	Thyroid B-Mode using Advanced SRI L3-12-D	
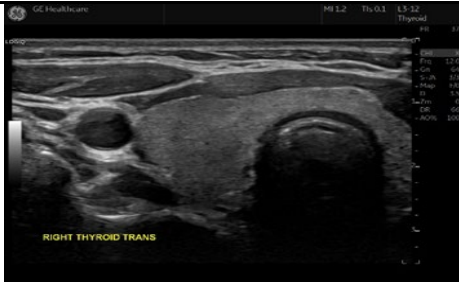

Small Parts	Thyroid B-Mode using Advanced SRI L3-12-D	
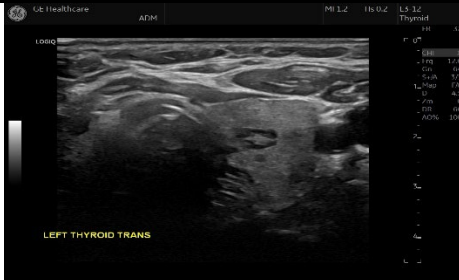

Small Parts	Thyroid B-Mode using Advanced SRI L3-12-D	

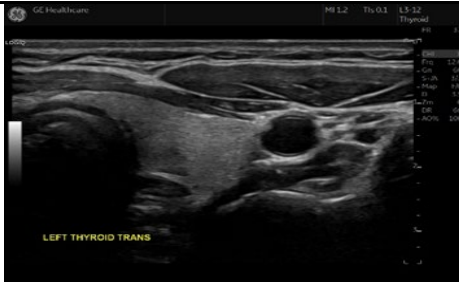

LOGIQ Fortis, cSound and Radiant^{flow} are registered Trademarks of the General Electric Company
The LOGIQ Fortis is designed for compatibility with most commercially available Ultrasound contrast
agents. Availability of these agents is subject to government regulation and approval. Contrast
imaging should be performed within the approved indications for use of the contrast.
JB19029XX

LOGIQ Fortis™ Demo Disc Guide

Small Parts	Thyroid B-Mode in Virtual Convex using Advanced SRI L3-12-D	
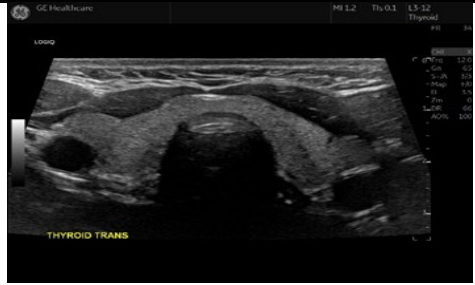

Small Parts	Thyroid nodule Color Flow with Radiantflow CINE ML6-15-D	
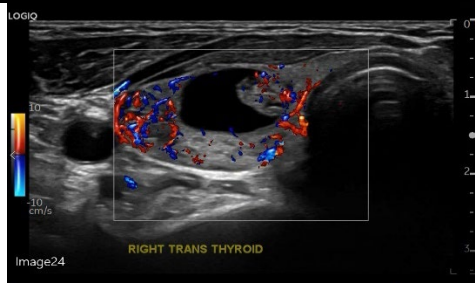

Small Parts	Thyroid nodule MVI with Radiantflow ML6-15-D	
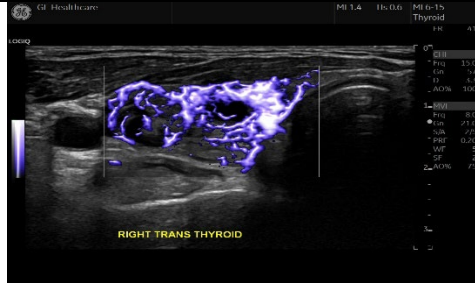

Small Parts	Thyroid nodule MVI with Radiantflow CINE ML6-15-D	
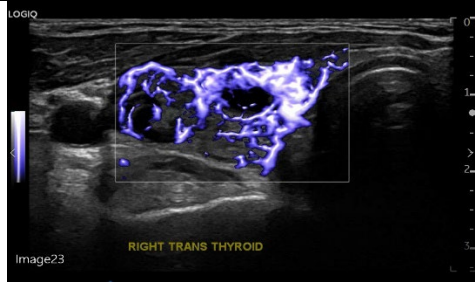

Small Parts	Thyroid nodule MVI with Radiantflow ML6-15-D	

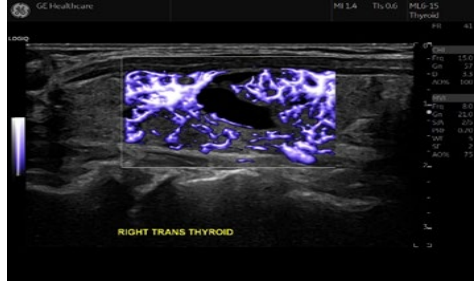

LOGIQ Fortis, cSound and Radiantflow are registered Trademarks of the General Electric Company. The LOGIQ Fortis is designed for compatibility with most commercially available Ultrasound contrast agents. Availability of these agents is subject to government regulation and approval. Contrast imaging should be performed within the approved indications for use of the contrast.
JB19029XX

LOGIQ Fortis™ Demo Disc Guide

Small Parts	Thyroid nodule MVI with Radiantflow CINE ML6-15-D	
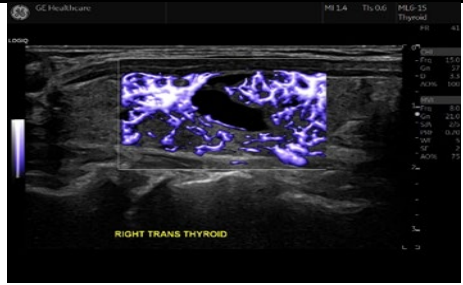

Small Parts	Thyroid nodule B-Flow with Advanced SRI CINE ML6-15-D	
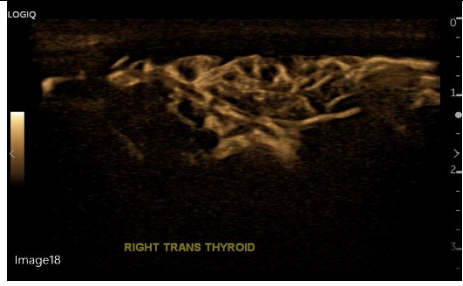

Small Parts	Thyroid nodule 2-D Shear Wave dual view with Quality Indicator ML6-15-D	
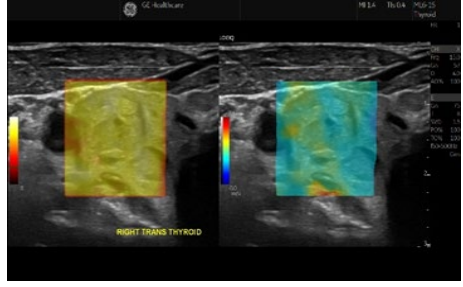

Small Parts	Thyroid nodule 2-D Shear Wave dual view with Quality Indicator ML6-15-D	
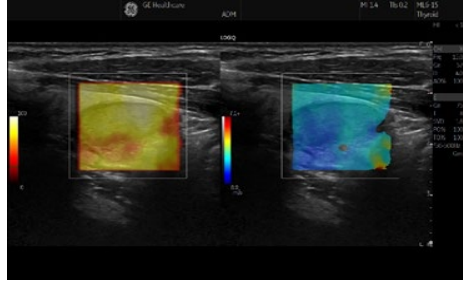

Small Parts	Scrotal B-Mode ML6-15-D	

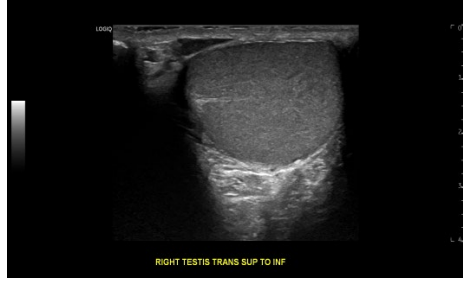

LOGIQ Fortis, cSound and Radiantflow are registered Trademarks of the General Electric Company. The LOGIQ Fortis is designed for compatibility with most commercially available Ultrasound contrast agents. Availability of these agents is subject to government regulation and approval. Contrast imaging should be performed within the approved indications for use of the contrast.

JB19029XX

LOGIQ Fortis™ Demo Disc Guide

Small Parts	Scrotal B-Mode CINE L3-12-D	
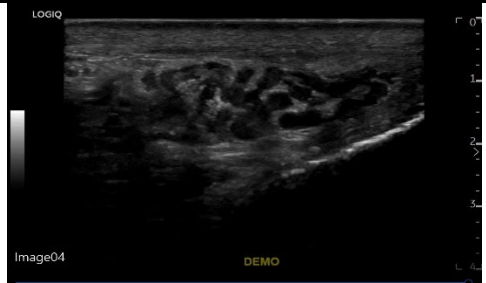

Small Parts	Scrotal B-Mode using Advanced SRI L3-12-D	
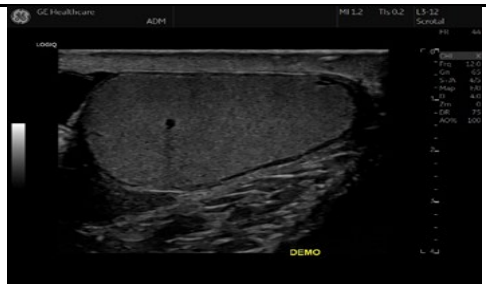

Small Parts	Scrotal B-Mode ML6-15-D	
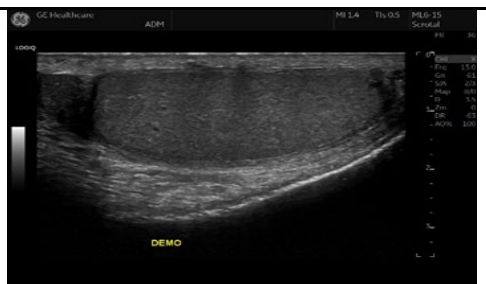

Small Parts	CINE image Scrotal with MVI and Radiantflow L3-12-D	
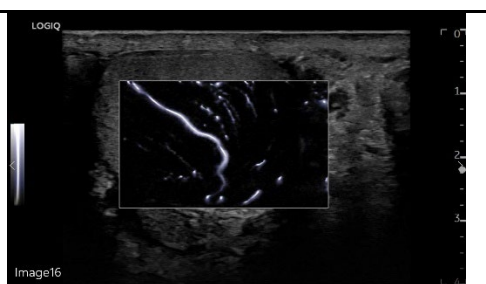

Small Parts	CINE image Scrotal with MVI and Radiantflow L3-12-D	

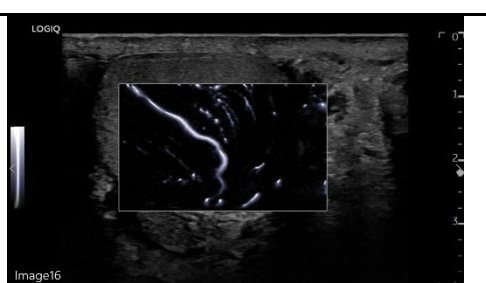

LOGIQ Fortis, cSound and Radiantflow are registered Trademarks of the General Electric Company. The LOGIQ Fortis is designed for compatibility with most commercially available Ultrasound contrast agents. Availability of these agents is subject to government regulation and approval. Contrast imaging should be performed within the approved indications for use of the contrast.

JB19029XX

LOGIQ Fortis™ Demo Disc Guide

Small Parts	Scrotal B-Mode CINE using Advanced SRI L3-12-D	
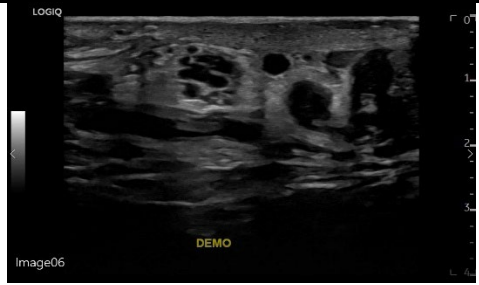

Small Parts	Scrotal MVI CINE using Radiantflow L3-12-D	
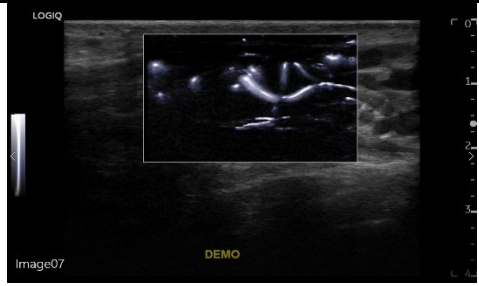

Small Parts	Scrotal B-Mode ML6-15-D	
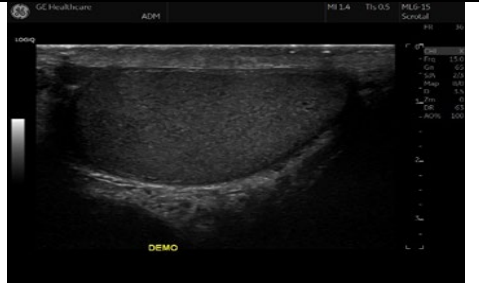

Small Parts	Scrotal B-Mode using Advanced SRI ML6-15-D	
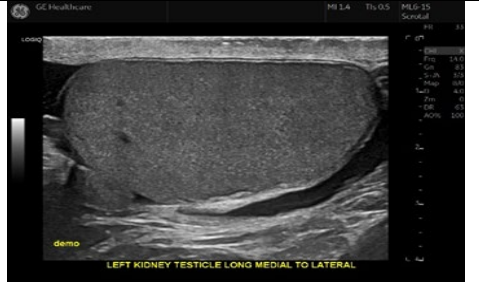

Small Parts	Scrotal B-Mode using Advanced SRI ML6-15-D	

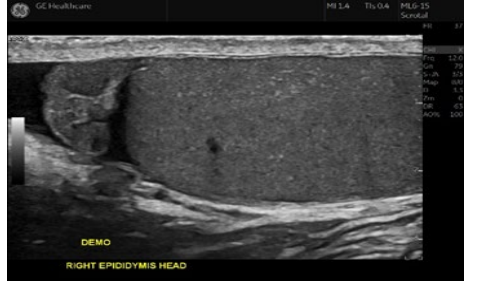

LOGIQ Fortis, cSound and Radiantflow are registered Trademarks of the General Electric Company. The LOGIQ Fortis is designed for compatibility with most commercially available Ultrasound contrast agents. Availability of these agents is subject to government regulation and approval. Contrast imaging should be performed within the approved indications for use of the contrast.
JB19029XX

LOGIQ Fortis™ Demo Disc Guide

EXAM	IMAGE DESCRIPTION	IMAGE
Pediatric	Neonatal Brain B-Mode using CTO and Advanced SRI C3-10-D	 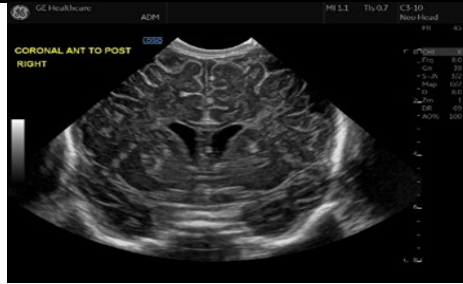 A B-mode ultrasound image of a neonatal brain in a coronal view. The image shows the internal structures of the brain, including the ventricles and the surrounding tissue. The text 'CORONAL ANT TO POST RIGHT' is visible on the left side of the image.
Pediatric	Neonatal Brain B-Mode using Advanced SRI C3-10-D	 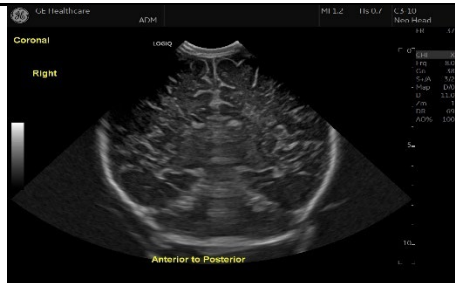 A B-mode ultrasound image of a neonatal brain in a coronal view. The image shows the internal structures of the brain, including the ventricles and the surrounding tissue. The text 'Coronal' and 'Right' are visible on the left side of the image.
Pediatric	Neonatal Brain B-Mode using CTO and Advanced SRI C3-10-D	 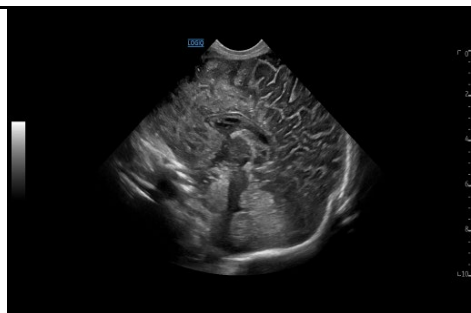 A B-mode ultrasound image of a neonatal brain in a coronal view. The image shows the internal structures of the brain, including the ventricles and the surrounding tissue. The text 'CORONAL ANT TO POST RIGHT' is visible on the left side of the image.
Pediatric	Neonatal Brain using Advanced SRI C3-10-D	 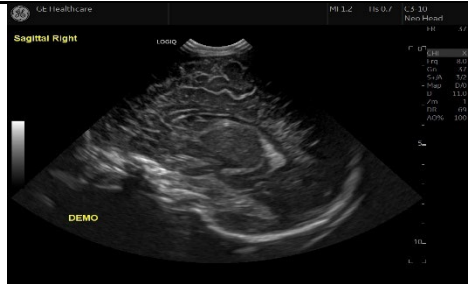 A B-mode ultrasound image of a neonatal brain in a sagittal view. The image shows the internal structures of the brain, including the ventricles and the surrounding tissue. The text 'Sagittal Right' and 'DEMO' are visible on the left side of the image.

LOGIQ Fortis, cSound and Radiantflow are registered Trademarks of the General Electric Company. The LOGIQ Fortis is designed for compatibility with most commercially available Ultrasound contrast agents. Availability of these agents is subject to government regulation and approval. Contrast imaging should be performed within the approved indications for use of the contrast.

JB19029XX

LOGIQ Fortis™ Demo Disc Guide

Pediatric	Neonatal Brain B-Mode using CTO and Advanced SRI C3-10-D	
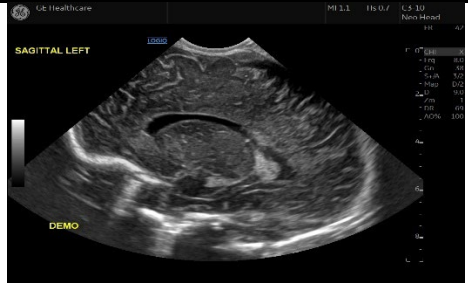

Pediatric	Neonatal Brain B-Mode using CTO and Advanced SRI C3-10-D	
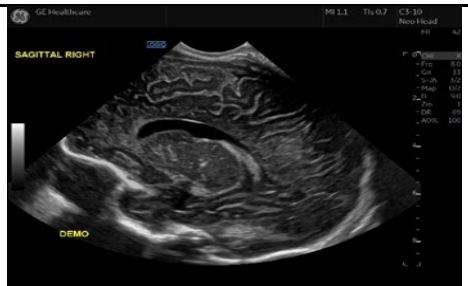

Pediatric	Neonatal Brain B-Flow using Advanced SRI CINE C2-9-D	
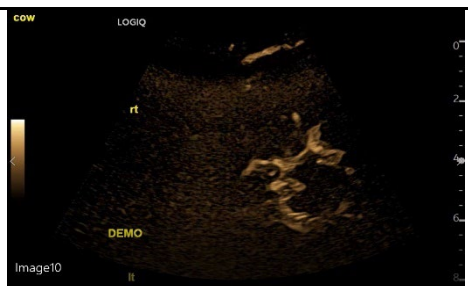

Pediatric	Pediatric appendix B-Mode using Advanced SRI and Virtual Convex L2-9-D	
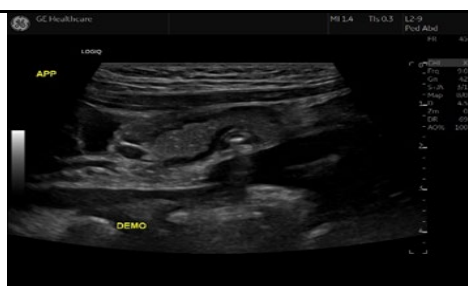

Pediatric	Pediatric appendix B-Mode using Advanced SRI and Virtual Convex L2-9-D	

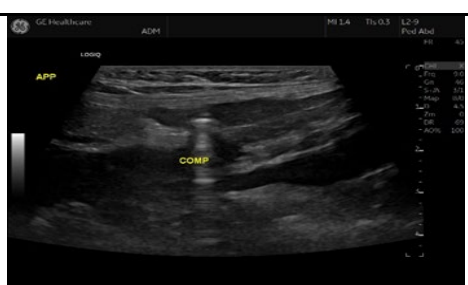

LOGIQ Fortis, cSound and Radiantflow are registered Trademarks of the General Electric Company. The LOGIQ Fortis is designed for compatibility with most commercially available Ultrasound contrast agents. Availability of these agents is subject to government regulation and approval. Contrast imaging should be performed within the approved indications for use of the contrast.
JB19029XX

LOGIQ Fortis™ Demo Disc Guide

Pediatric	Pediatric appendix B-Mode using Advanced SRI and Virtual Convex L2-9-D	
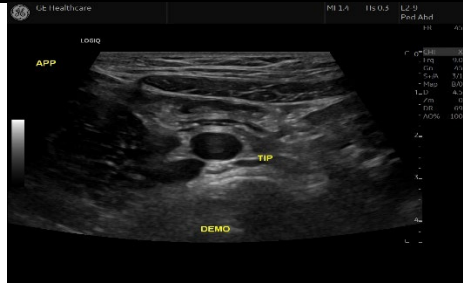

Pediatric	Pediatric appendix with Color Flow and Virtual Convex L2-9-D	
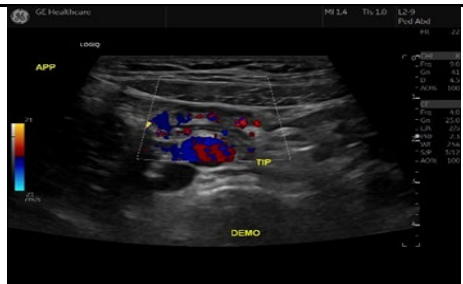

Pediatric	Pediatric Kidney B-Mode using CTO and Advanced SRI C2-9-D	
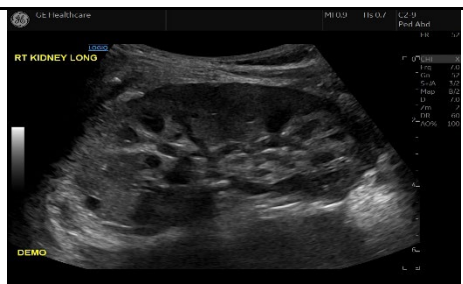

Pediatric	Pediatric Kidney B-Mode with Advanced SRI C2-9-D	
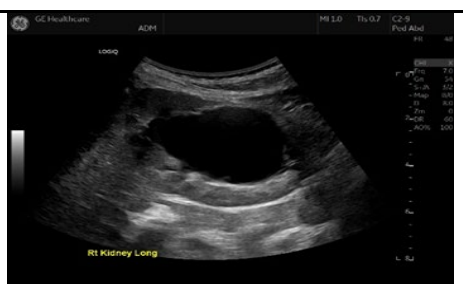

Pediatric	Pediatric Kidney Dual view B-Mode and PDI with Radiantflow CINE C2-9-D	

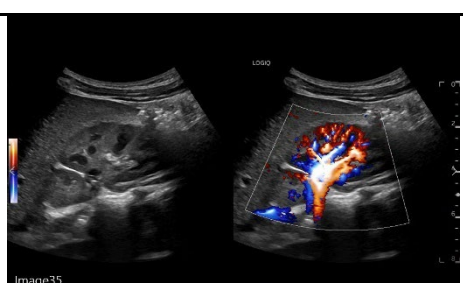

LOGIQ Fortis, cSound and Radiantflow are registered Trademarks of the General Electric Company. The LOGIQ Fortis is designed for compatibility with most commercially available Ultrasound contrast agents. Availability of these agents is subject to government regulation and approval. Contrast imaging should be performed within the approved indications for use of the contrast.

JB19029XX

LOGIQ Fortis™ Demo Disc Guide

Pediatric	Neonatal Kidney B-Mode with Advanced SRI C3-10-D	
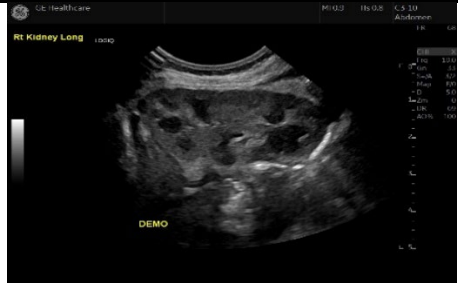

Pediatric	Neonatal Kidney B-Mode with Advanced SRI C3-10-D	
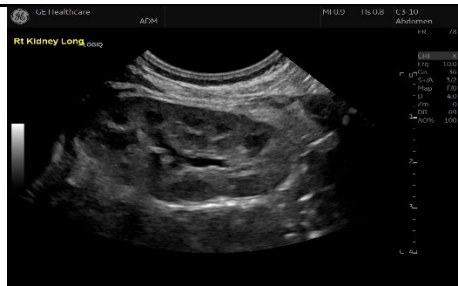

Pediatric	Pediatric B-Mode Liver-Kidney interface using Advanced SRI C2-9-D	
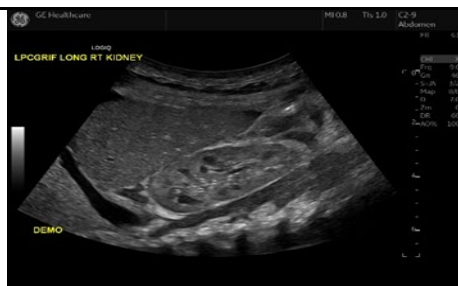

Pediatric	Pediatric B-Mode Liver and IVC using Advanced SRI C2-9-D	
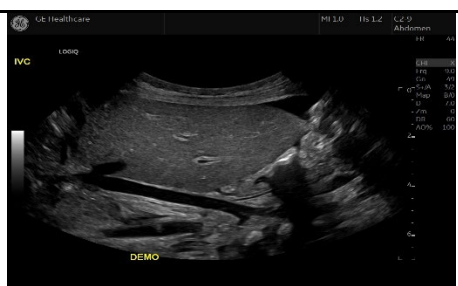

Pediatric	Pediatric B-Mode Aorta using CTO and Advanced SRI C2-9-D	

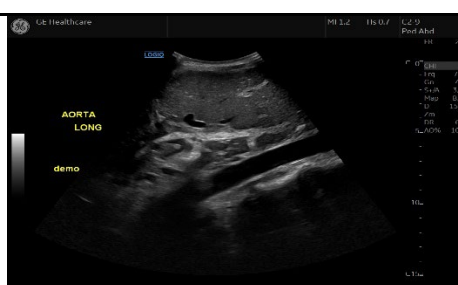

LOGIQ Fortis, cSound and Radiantflow are registered Trademarks of the General Electric Company
The LOGIQ Fortis is designed for compatibility with most commercially available Ultrasound contrast agents. Availability of these agents is subject to government regulation and approval. Contrast imaging should be performed within the approved indications for use of the contrast.
JB19029XX

LOGIQ Fortis™ Demo Disc Guide

Pediatric	Pediatric Kidney with PDI in Renal vein and artery C2-9-D	
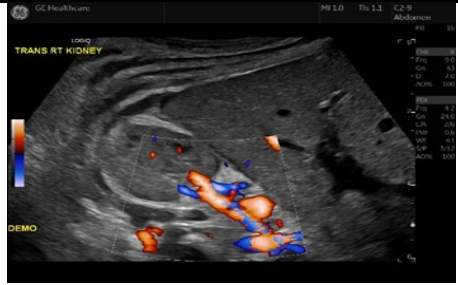

Pediatric	Pediatric Kidney with Advanced SRI C2-9-D	
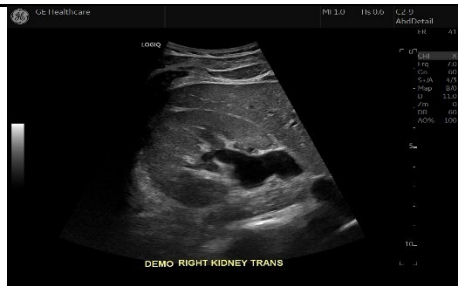

Pediatric	Pediatric Kidney Color Flow with Radiantflow C2-9-D	
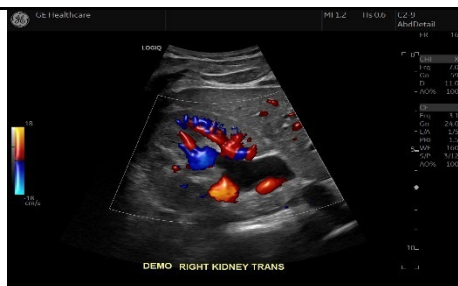

Pediatric	Pediatric Kidney B-Mode with Advanced SRI CINE C2-9-D	
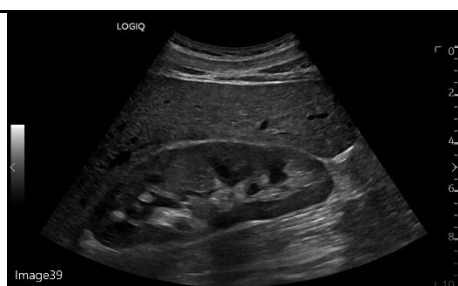

Pediatric	Pediatric Kidney Color Flow with Radiantflow CINE C2-9-D	

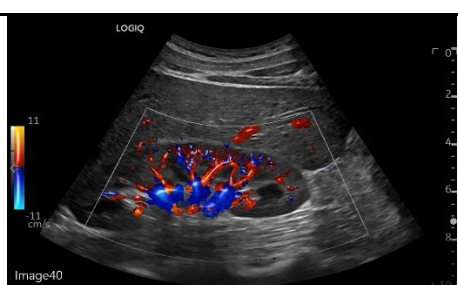

LOGIQ Fortis, cSound and Radiantflow are registered Trademarks of the General Electric Company. The LOGIQ Fortis is designed for compatibility with most commercially available Ultrasound contrast agents. Availability of these agents is subject to government regulation and approval. Contrast imaging should be performed within the approved indications for use of the contrast.

JB19029XX

LOGIQ Fortis™ Demo Disc Guide

Pediatric	Pediatric Bladder in side by side view with CTO and Advanced SRI C2-9-D	
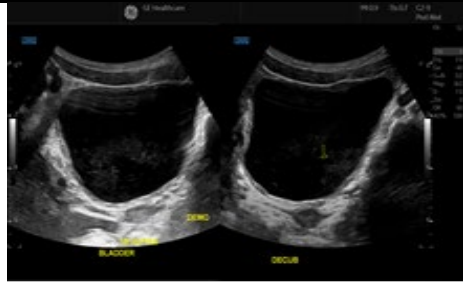

Pediatric	Pediatric liver B-Mode with Advanced SRI C2-9-D	
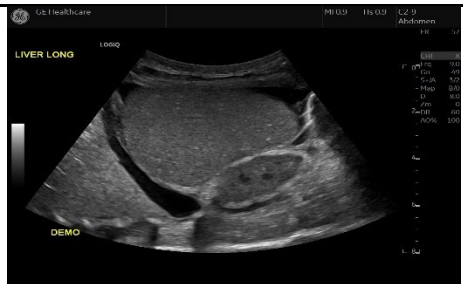

Pediatric	Pediatric liver B-Mode with Advanced SRI CINE C2-9-D	
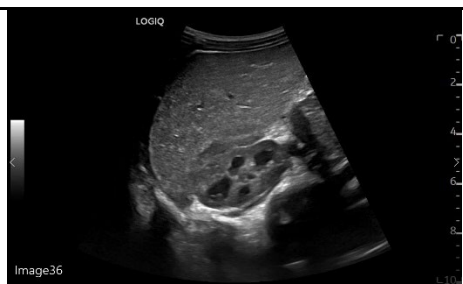

Pediatric	Pediatric liver B-Mode with Advanced SRI CINE C2-9-D	
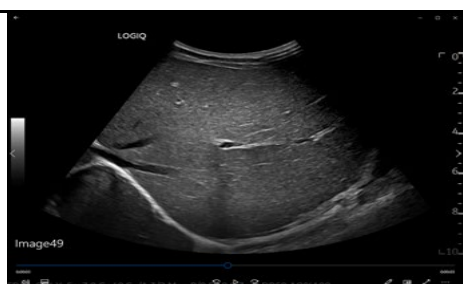

Pediatric	Pediatric liver B-Mode with Advanced SRI C2-9-D	

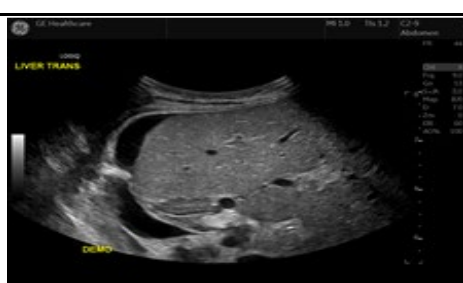

LOGIQ Fortis, cSound and Radiantflow are registered Trademarks of the General Electric Company
The LOGIQ Fortis is designed for compatibility with most commercially available Ultrasound contrast agents. Availability of these agents is subject to government regulation and approval. Contrast imaging should be performed within the approved indications for use of the contrast.
JB19029XX

LOGIQ Fortis™ Demo Disc Guide

Pediatric	Pediatric liver Color Flow with Radiantflow and Doppler of Portal Vein C2-9-D	
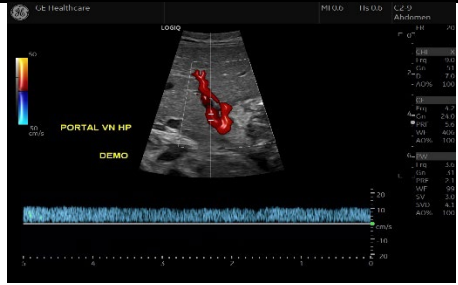

Pediatric	Pediatric liver Color Flow with Radiantflow and Doppler of Hepatic Artery C2-9-D	
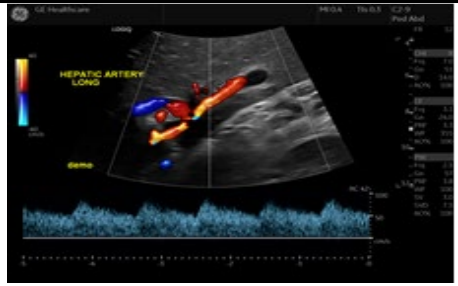

Pediatric	Pediatric liver Color Flow with Radiantflow in Hepatic Artery C2-9-D	
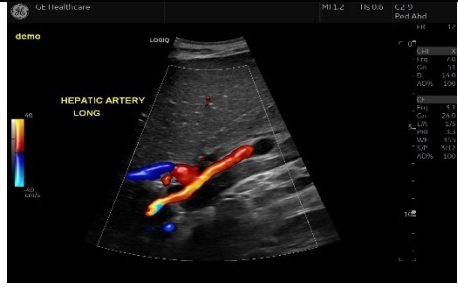

Pediatric	Pediatric liver B-Flow with Advanced SRI CINE C2-9-D	
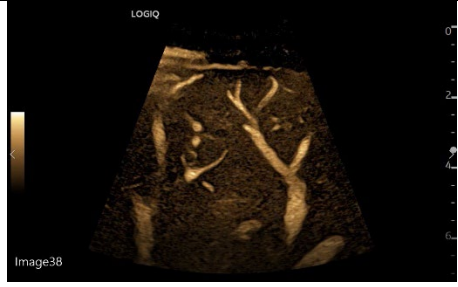

Pediatric	Pediatric Spleen B-Mode with Advanced SRI C1-6-D	

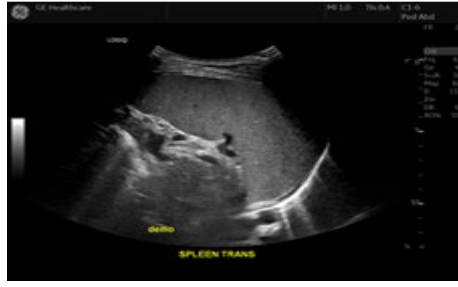

LOGIQ Fortis, cSound and Radiantflow are registered Trademarks of the General Electric Company. The LOGIQ Fortis is designed for compatibility with most commercially available Ultrasound contrast agents. Availability of these agents is subject to government regulation and approval. Contrast imaging should be performed within the approved indications for use of the contrast.
JB19029XX

LOGIQ Fortis™ Demo Disc Guide

Pediatric	Left flank B-Mode CINE with Advanced SRI C1-6-D	
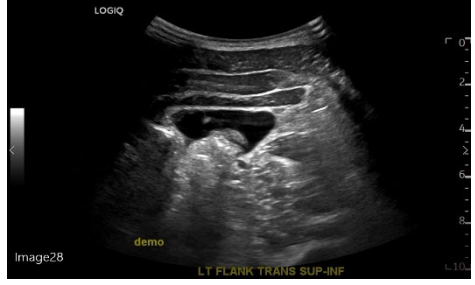

Pediatric	Bowel B-Mode CINE L2-9-D	
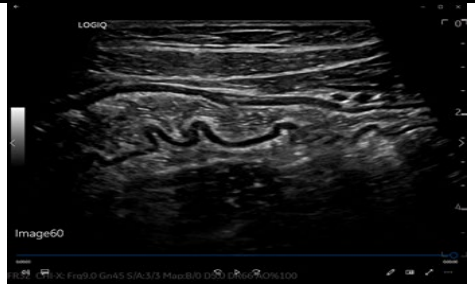

Pediatric	Pediatric Hip B-Mode CINE with Advanced SRI L3-12-D	
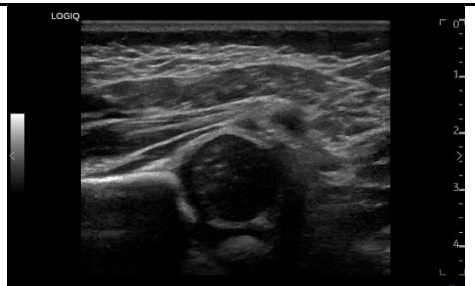

Pediatric	Pediatric Hip B-Mode CINE with Advanced SRI L3-12-D	
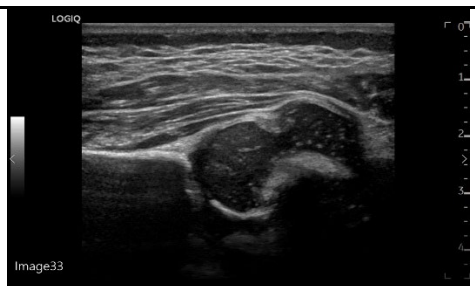

Pediatric	Pediatric Testicle B-Mode with Virtual Convex using Advanced SRI L6-24-D	

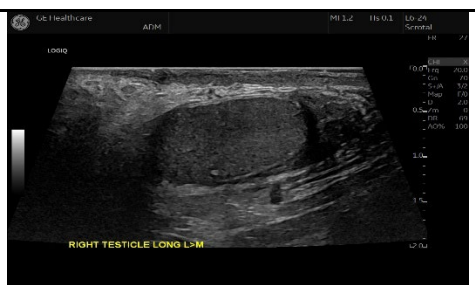

LOGIQ Fortis, cSound and Radiantflow are registered Trademarks of the General Electric Company. The LOGIQ Fortis is designed for compatibility with most commercially available Ultrasound contrast agents. Availability of these agents is subject to government regulation and approval. Contrast imaging should be performed within the approved indications for use of the contrast.
JB19029XX

LOGIQ Fortis™ Demo Disc Guide

Pediatric	Pediatric Testicle B-Mode with Virtual Convex using Advanced SRI L6-24-D	
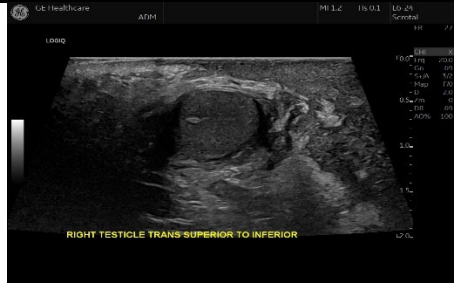

Pediatric	Pediatric Penis B-Mode with Virtual Convex using Advanced SRI L6-24-D	
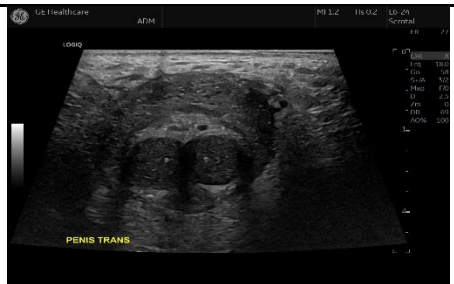

Pediatric	Pediatric Testicle B-Mode L3-12-D	
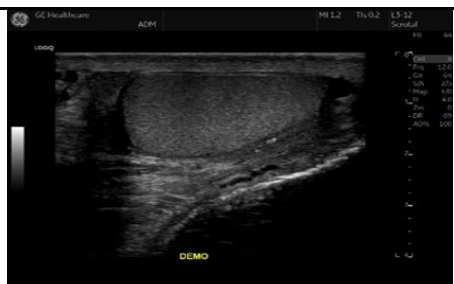

Pediatric	Pediatric Testicle B-Mode with Advanced SRI L3-12-D	

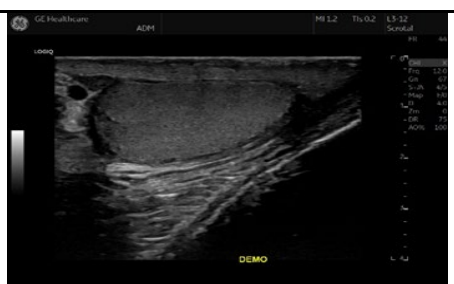

LOGIQ Fortis, cSound and Radiantflow are registered Trademarks of the General Electric Company. The LOGIQ Fortis is designed for compatibility with most commercially available Ultrasound contrast agents. Availability of these agents is subject to government regulation and approval. Contrast imaging should be performed within the approved indications for use of the contrast.
JB19029XX

LOGIQ Fortis™ Demo Disc Guide

EXAM	IMAGE DESCRIPTION	IMAGE
Cardiac	Sub-costal 4 Chamber view B-Mode with CTO and Advanced SRI CINE using ECG and Respirometer M5Sc-D	
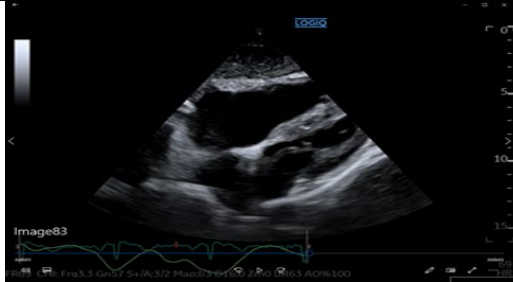

Cardiac	Parasternal Long Axis B-Mode with Advanced SRI CINE M5Sc-D	
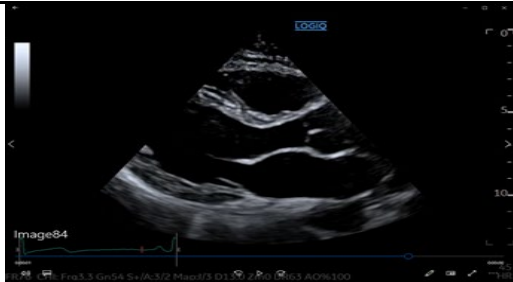

Cardiac	Parasternal Long Axis B-Mode with Advanced SRI Zoom CINE M5Sc-D	
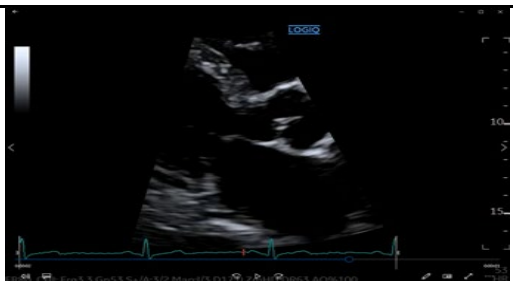

Cardiac	Parasternal Long Axis Color Flow CINE M5Sc-D	

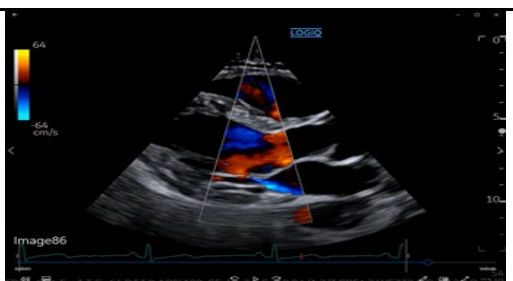

LOGIQ Fortis, cSound and Radiantflow are registered Trademarks of the General Electric Company. The LOGIQ Fortis is designed for compatibility with most commercially available Ultrasound contrast agents. Availability of these agents is subject to government regulation and approval. Contrast imaging should be performed within the approved indications for use of the contrast.
JB19029XX

LOGIQ Fortis™ Demo Disc Guide

Cardiac	Parasternal Long Axis Color Flow in Mitral Valve CINE M5Sc-D	 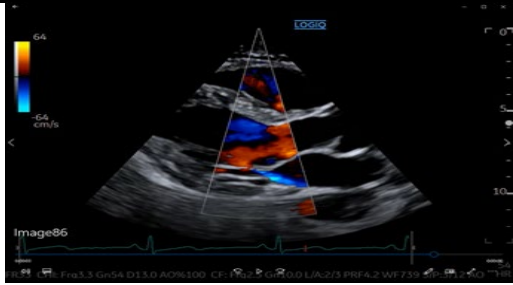 A color Doppler ultrasound image showing the parasternal long axis view of the mitral valve. The image displays blood flow in color (red and blue) against a grayscale background. The text 'Image86' is visible in the bottom left corner.
Cardiac	Parasternal Long Axis Color Flow in Mitral Valve Zoom CINE M5Sc-D	 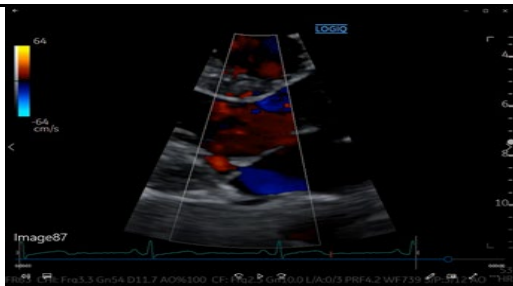 A zoomed-in color Doppler ultrasound image of the parasternal long axis view of the mitral valve. The image shows detailed blood flow patterns. The text 'Image87' is visible in the bottom left corner.
Cardiac	Parasternal Long Axis B-Mode with Advanced SRI CINE M5Sc-D	 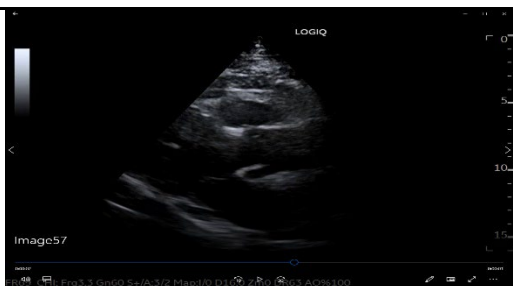 A B-mode ultrasound image showing the parasternal long axis view of the mitral valve. The image displays the structural details of the valve and surrounding tissues. The text 'Image57' is visible in the bottom left corner.
Cardiac	Parasternal Long Axis B-Mode with Advanced SRI and CTO CINE M5Sc-D	 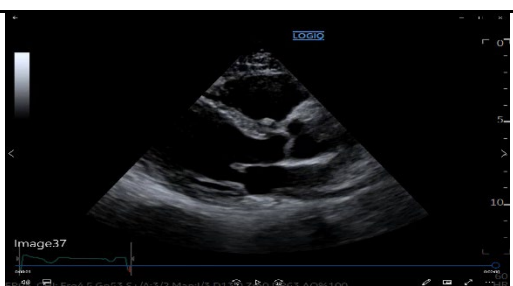 A B-mode ultrasound image showing the parasternal long axis view of the mitral valve, enhanced with Advanced SRI and CTO. The image shows improved contrast and detail. The text 'Image37' is visible in the bottom left corner.
Cardiac	Parasternal Long Axis with Advanced SRI M- Mode of Mitral Valve M5Sc-D	 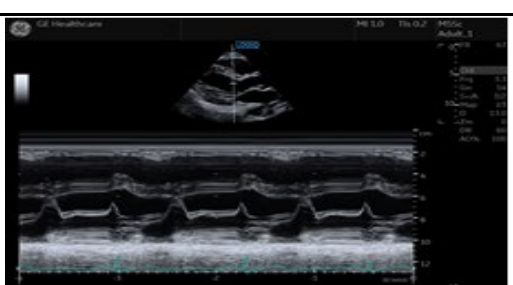 An M-mode ultrasound image showing the parasternal long axis view of the mitral valve. The image displays the motion of the valve over time. The text 'Image37' is visible in the bottom left corner.

LOGIQ Fortis, cSound and Radiantflow are registered Trademarks of the General Electric Company. The LOGIQ Fortis is designed for compatibility with most commercially available Ultrasound contrast agents. Availability of these agents is subject to government regulation and approval. Contrast imaging should be performed within the approved indications for use of the contrast.

JB19029XX

LOGIQ Fortis™ Demo Disc Guide

Cardiac	Short Axis view of Aortic Valve B-Mode with Advanced SRI CINE M5Sc-D	
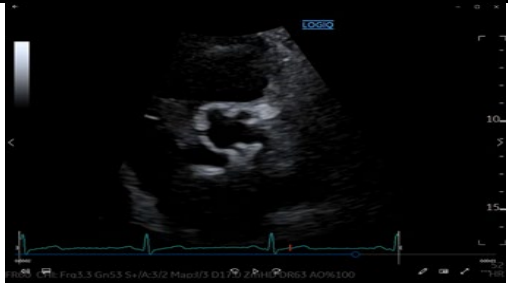

Cardiac	Apical 4 Chamber view with Color Flow CINE of Mitral Valve M5Sc-D	
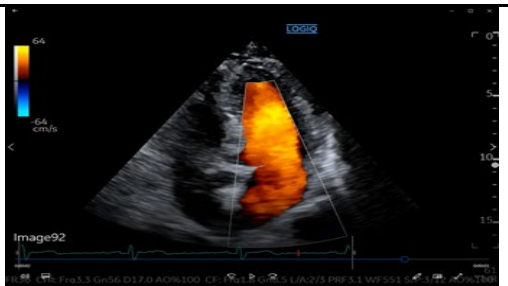

Cardiac	Parasternal Color Flow in Mitral Valve CINE M5Sc-D	
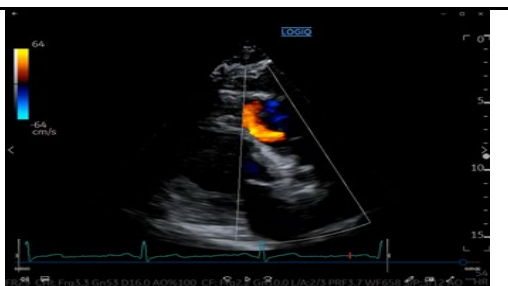

Cardiac	Parasternal Color Flow and CW Doppler in Mitral Valve M5Sc-D	
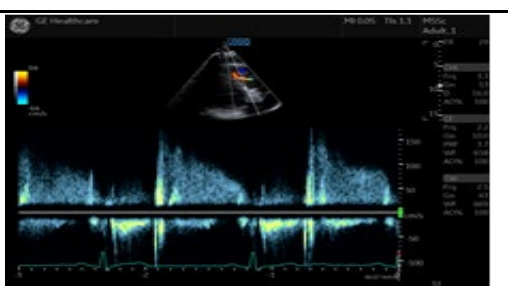

Cardiac	Apical 4 Chamber view B-Mode with Advanced SRI and CTO CINE M5Sc-D	

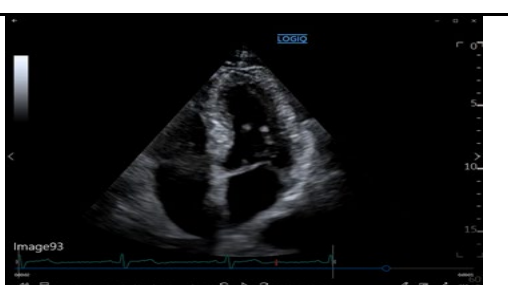

LOGIQ Fortis, cSound and Radiantflow are registered Trademarks of the General Electric Company. The LOGIQ Fortis is designed for compatibility with most commercially available Ultrasound contrast agents. Availability of these agents is subject to government regulation and approval. Contrast imaging should be performed within the approved indications for use of the contrast.
JB19029XX

LOGIQ Fortis™ Demo Disc Guide

Cardiac	Parasternal Long Axis M-Mode of Aortic Valve M5Sc-D	
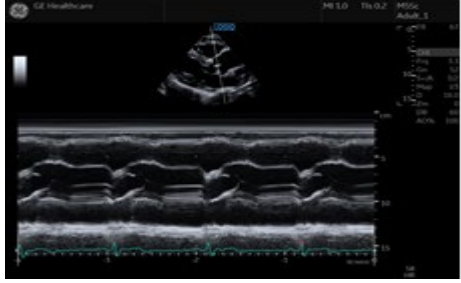

Cardiac	Apical 4 Chamber view TVI and TVD of Mitral Valve M5Sc-D	
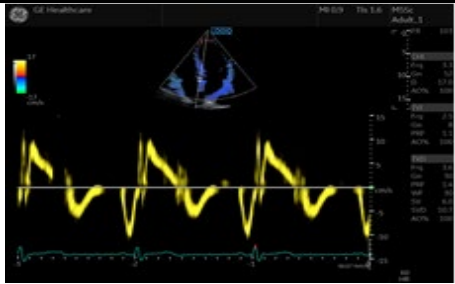

Cardiac	Apical 4 Chamber view B-Mode with Advanced SRI and CTO CINE M5Sc-D	
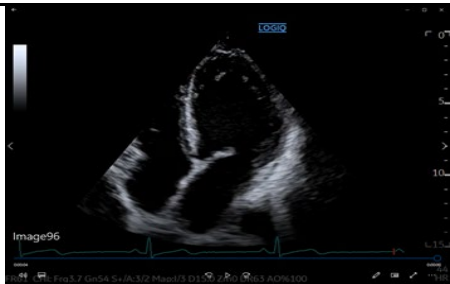

Cardiac	Apical 4 Chamber view TVI CINE M5Sc-D	
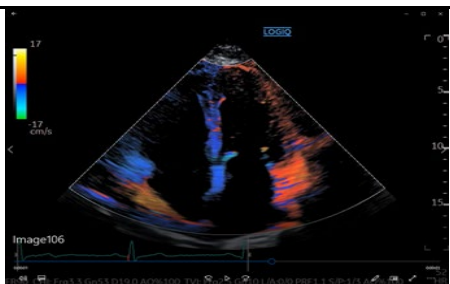

Cardiac	Apical 4 Chamber view TVI and TVD of Mitral Valve M5Sc-D	

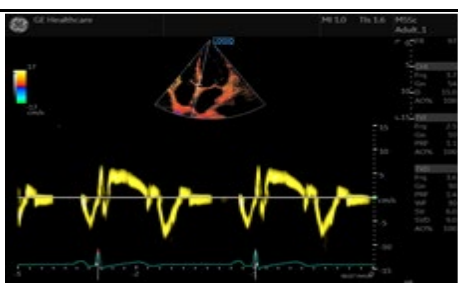

LOGIQ Fortis, cSound and Radiantflow are registered Trademarks of the General Electric Company. The LOGIQ Fortis is designed for compatibility with most commercially available Ultrasound contrast agents. Availability of these agents is subject to government regulation and approval. Contrast imaging should be performed within the approved indications for use of the contrast.
JB19029XX

LOGIQ Fortis™ Demo Disc Guide

Cardiac	Apical 4 Chamber with Color Flow in Mitral Valve displaying ECG and Respirometer CINE M5Sc-D	
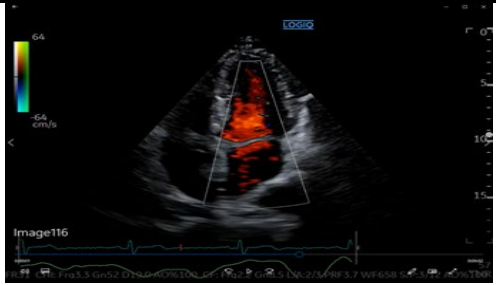

Cardiac	Parasternal Short Axis view B-Mode with Advanced SRI CINE M5Sc-D	
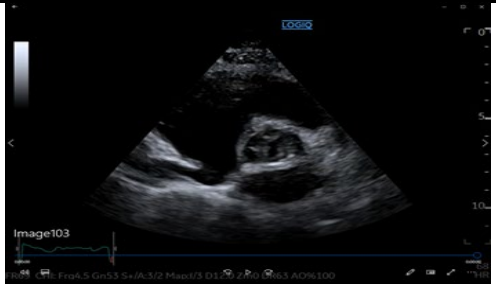

Cardiac	Apical 4 Chamber Color Flow in Mitral Valve CINE view M5Sc-D	
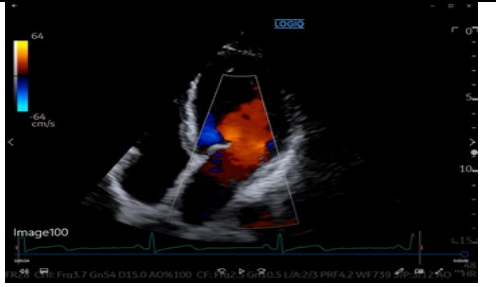

Cardiac	Apical 4 Chamber view TVI and TVD of Mitral Valve M5Sc-D	
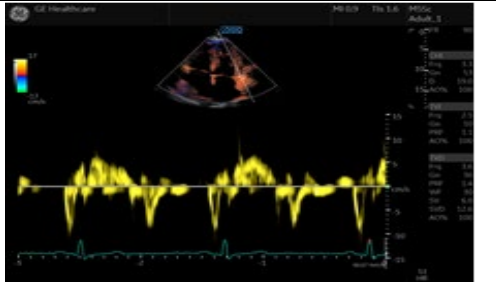

Cardiac	Parasternal Long Axis view M-Mode of Aortic Valve with CTO M5Sc-D	

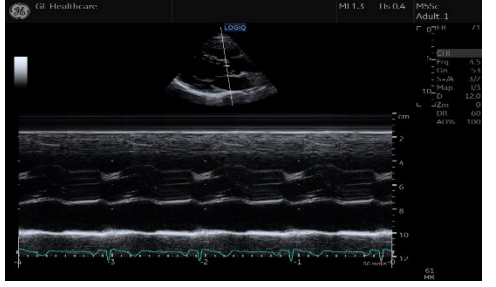

LOGIQ Fortis, cSound and Radiantflow are registered Trademarks of the General Electric Company. The LOGIQ Fortis is designed for compatibility with most commercially available Ultrasound contrast agents. Availability of these agents is subject to government regulation and approval. Contrast imaging should be performed within the approved indications for use of the contrast.
JB19029XX

LOGIQ Fortis™ Demo Disc Guide

Cardiac	Apical 4 Chamber view TVI CINE M5Sc-D	
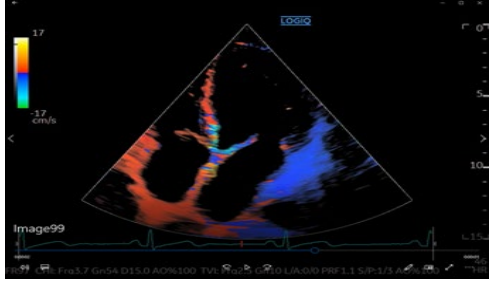

Cardiac	Parasternal Long Axis view with Advanced SRI and CTO CINE M5Sc-D	
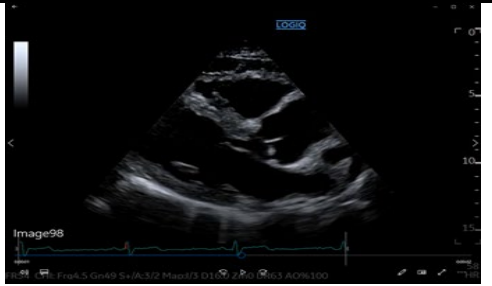

Cardiac	Apical 4 Chamber TVI and TVD of Mitral Valve M5Sc-D	
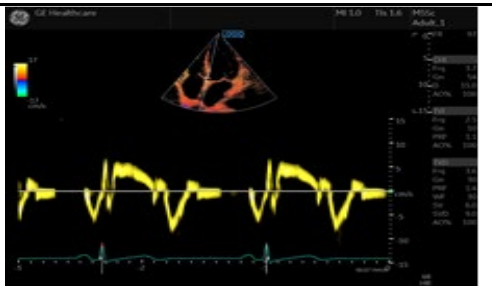

Cardiac	Parasternal Short Axis view B-Mode with Advanced SRI and CTO CINE M5Sc-D	
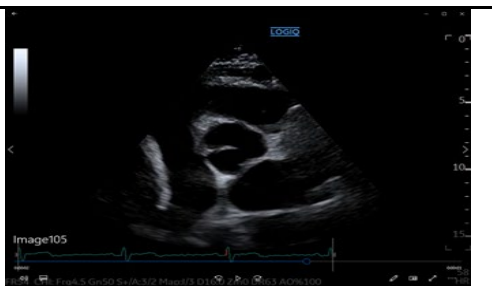

Cardiac	Apical 4 Chamber view TVI and TVD of Mitral Valve M5Sc-D	

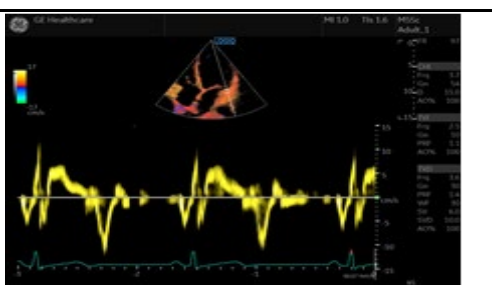

LOGIQ Fortis, cSound and Radiantflow are registered Trademarks of the General Electric Company. The LOGIQ Fortis is designed for compatibility with most commercially available Ultrasound contrast agents. Availability of these agents is subject to government regulation and approval. Contrast imaging should be performed within the approved indications for use of the contrast.
JB19029XX

LOGIQ Fortis™ Demo Disc Guide

Cardiac	Apical 4 Chamber B-Mode with Advanced SRI and CTO CINE M5Sc-D	
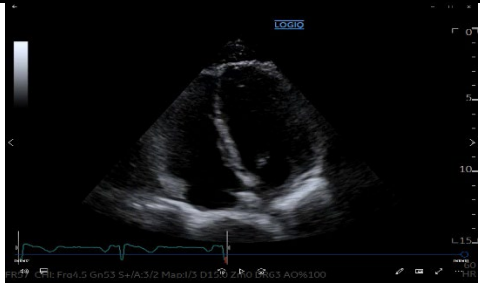

Cardiac	Apical 4 Chamber view TVI and TVD Tricuspid Valve M5Sc-D	
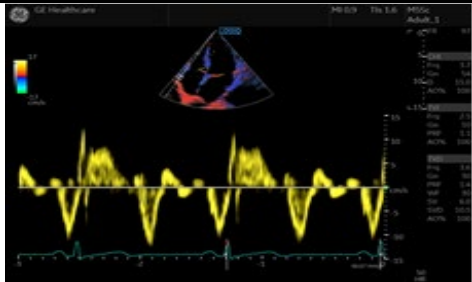

Cardiac	Apical 4 Chamber view TVI CINE M5Sc-D	
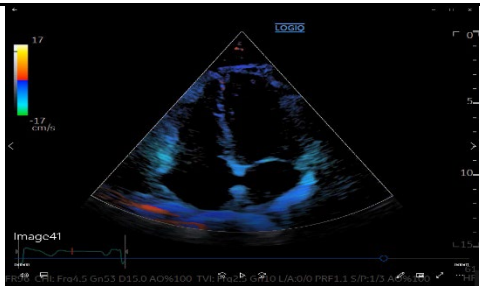

Cardiac	Apical view M-Mode Right Ventricle M5Sc-D	
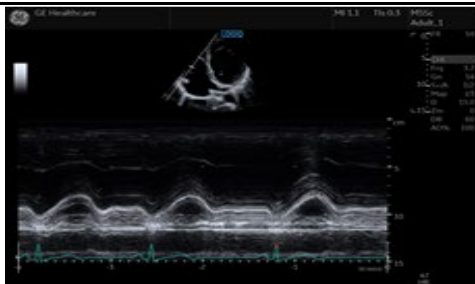

Cardiac	Parasternal Long Axis view Color Flow in Mitral and Aortic valves M5Sc-D	

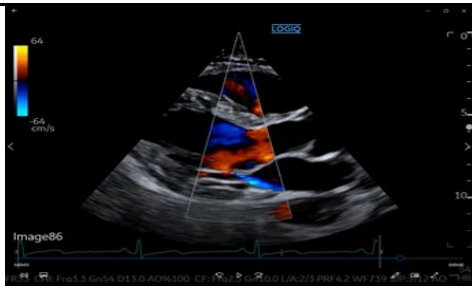

LOGIQ Fortis, cSound and Radiantflow are registered Trademarks of the General Electric Company. The LOGIQ Fortis is designed for compatibility with most commercially available Ultrasound contrast agents. Availability of these agents is subject to government regulation and approval. Contrast imaging should be performed within the approved indications for use of the contrast.

JB19029XX

LOGIQ Fortis™ Demo Disc Guide

Cardiac	Apical 4 Chamber view TVI and TVD Mitral Valve M5Sc-D	
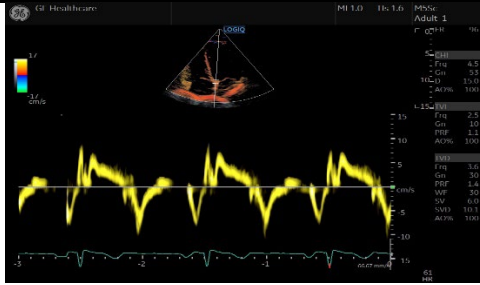

Cardiac	Apical 4 Chamber Color Flow CINE of Tricuspid Valve M5Sc-D	
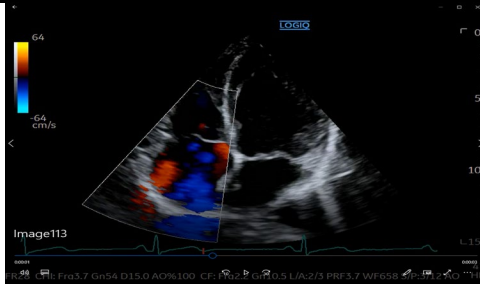

Cardiac	Parasternal Color Doppler Tricuspid Valve M5Sc-D	
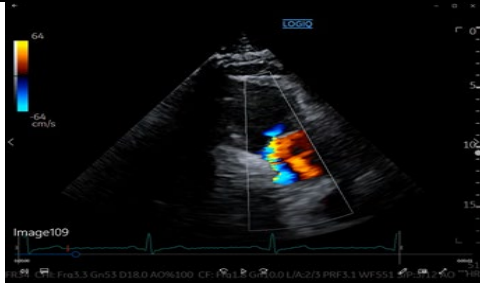

Cardiac	Apical 4 Chamber view Color Flow and CW Doppler in Mitral Valve M5Sc-D	
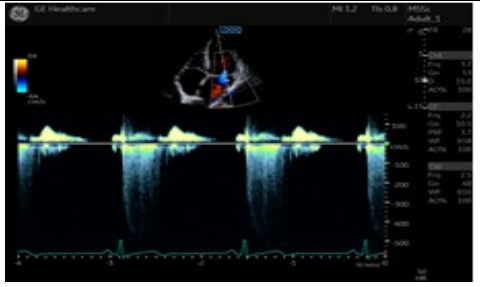

Cardiac	Apical 4 Chamber view Color Flow and Pulsed Wave Doppler in Mitral Valve M5Sc-D	

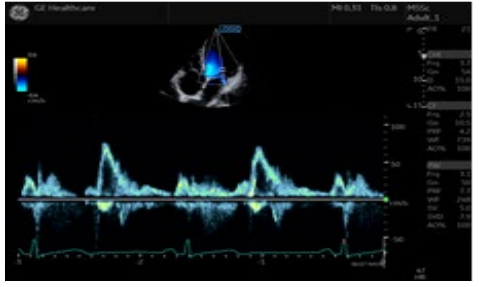

LOGIQ Fortis, cSound and Radiantflow are registered Trademarks of the General Electric Company. The LOGIQ Fortis is designed for compatibility with most commercially available Ultrasound contrast agents. Availability of these agents is subject to government regulation and approval. Contrast imaging should be performed within the approved indications for use of the contrast.

JB19029XX

LOGIQ Fortis™ Demo Disc Guide

Cardiac	Sub-costal view IVC B-Mode with Advanced SRI and CTO CINE M5Sc-D	
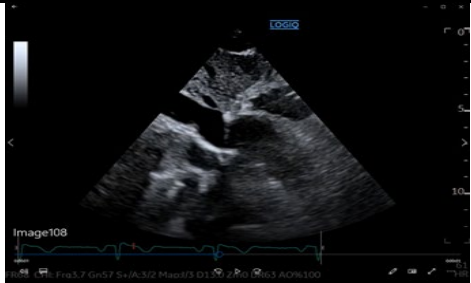

Cardiac	Apical 4 Chamber view B-Mode with Advanced SRI and CTO CINE M5Sc-D	
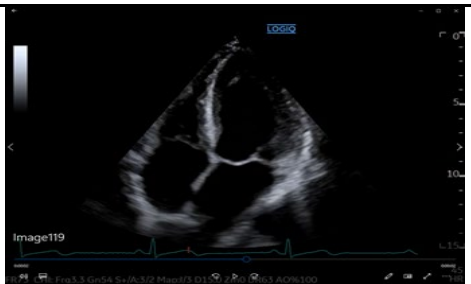

Cardiac	Sub-costal 4 Chamber view B-Mode with Advanced SRI and CTO CINE M5Sc-D	
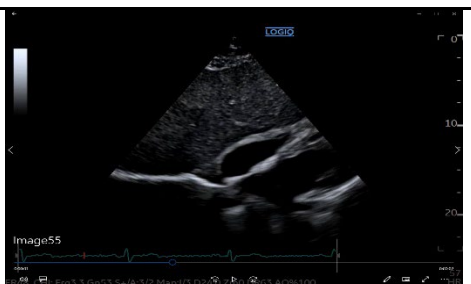

Cardiac	Apical 2 Chamber view B-Mode with Advanced SRI and CTO CINE M5Sc-D	
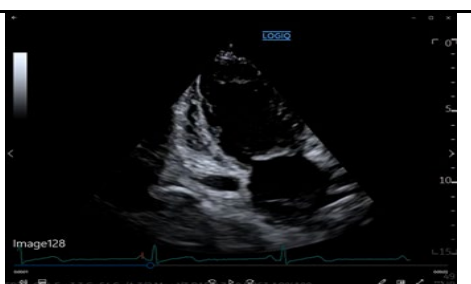

Cardiac	Apical 3 Chamber view B-Mode with Advanced SRI and CTO CINE M5Sc-D	

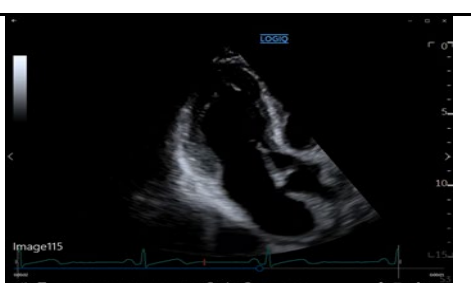

LOGIQ Fortis, cSound and Radiantflow are registered Trademarks of the General Electric Company
The LOGIQ Fortis is designed for compatibility with most commercially available Ultrasound contrast agents. Availability of these agents is subject to government regulation and approval. Contrast imaging should be performed within the approved indications for use of the contrast.
JB19029XX

LOGIQ Fortis™ Demo Disc Guide

Cardiac	Apical 3 Chamber view Color Flow CINE M5Sc-D	
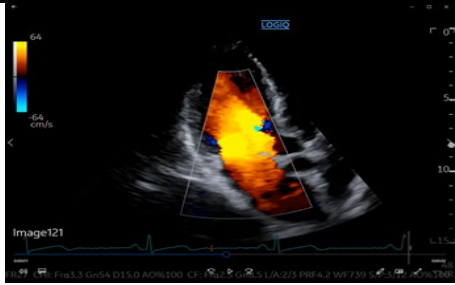

Cardiac	Sub-costal 4 Chamber view Color Flow and CW Doppler in Tricuspid Valve M5Sc-D	
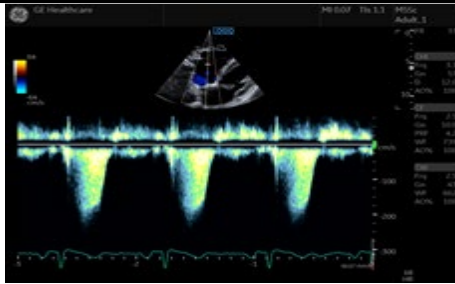

Cardiac	Apical 4 Chamber view Color Flow CINE in Mitral Valve M5Sc-D	
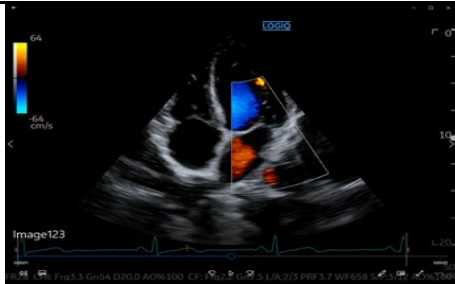

Cardiac	Sub-costal 4 Chamber view with Color Flow CINE in Tricuspid Valve M5Sc-D	
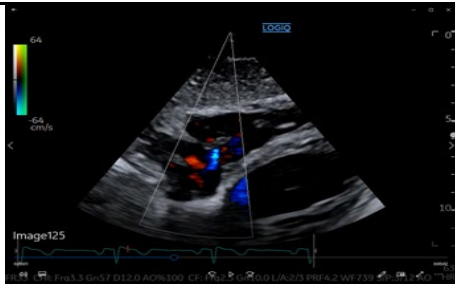

Cardiac	Parasternal Long Axis view Color Flow CINE M5Sc-D	

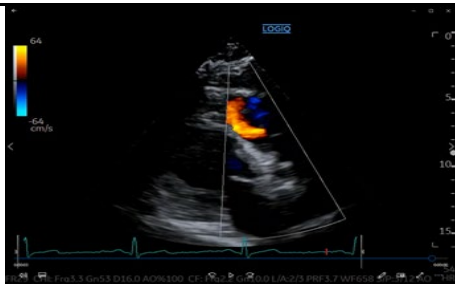

LOGIQ Fortis, cSound and Radiantflow are registered Trademarks of the General Electric Company. The LOGIQ Fortis is designed for compatibility with most commercially available Ultrasound contrast agents. Availability of these agents is subject to government regulation and approval. Contrast imaging should be performed within the approved indications for use of the contrast.
JB19029XX

LOGIQ Fortis™ Demo Disc Guide

Cardiac	Right Ventricular Inflow View B-Mode with Advanced SRI and CTO CINE M5Sc-D	
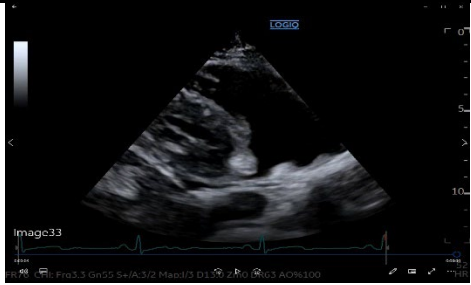

Cardiac	Parasternal Long simultaneous Dual B-Mode and Color Flow CINE M5Sc-D	
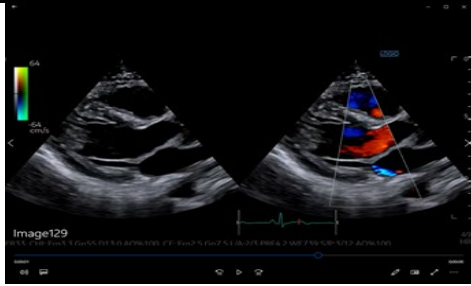

Cardiac	Parasternal Long Axis B-Mode with Advanced SRI and CTO displaying ECG and Respirometer M5Sc-D	
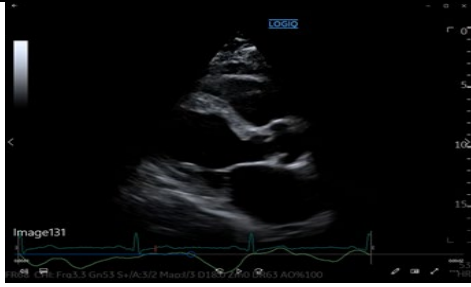

Cardiac	Parasternal Short Axis simultaneous Dual B-Mode and Color Flow CINE M5Sc-D	
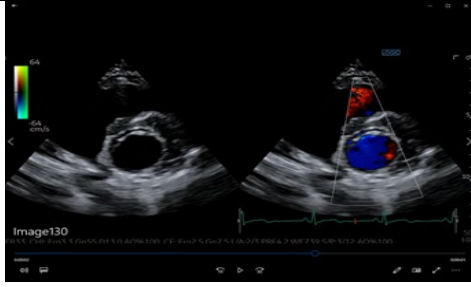

Cardiac	Parasternal Long Axis B-Mode with Advanced SRI and CTO displaying ECG and Respirometer M5Sc-D	

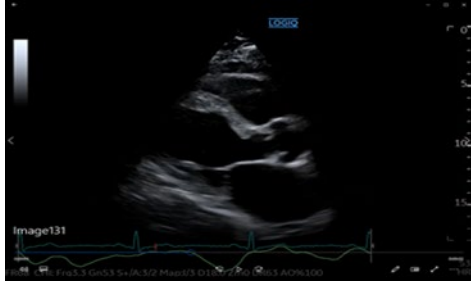

LOGIQ Fortis, cSound and Radiantflow are registered Trademarks of the General Electric Company. The LOGIQ Fortis is designed for compatibility with most commercially available Ultrasound contrast agents. Availability of these agents is subject to government regulation and approval. Contrast imaging should be performed within the approved indications for use of the contrast.

JB19029XX

LOGIQ Fortis™ Demo Disc Guide

Cardiac	Apical 5 Chamber view Color Flow in Aortic Valve CINE M5Sc-D	
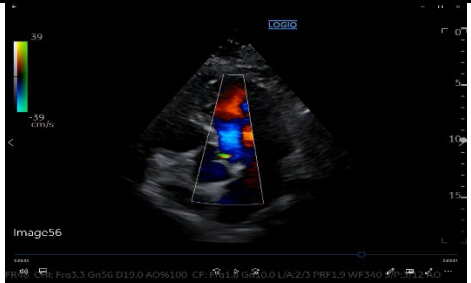

Cardiac	Apical 5 Chamber view Color Flow in Aortic Valve CINE M5Sc-D	

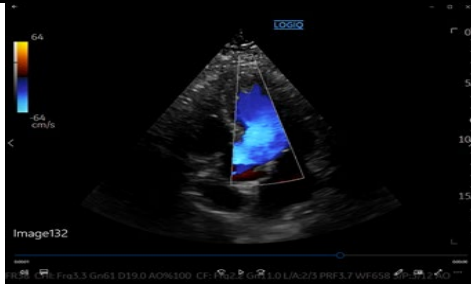

LOGIQ Fortis, cSound and Radiantflow are registered Trademarks of the General Electric Company. The LOGIQ Fortis is designed for compatibility with most commercially available Ultrasound contrast agents. Availability of these agents is subject to government regulation and approval. Contrast imaging should be performed within the approved indications for use of the contrast.

JB19029XX