Wagner Cone Prosthesis® Hip Stem

Surgical Technique





Surgical Technique Wagner Cone Prosthesis	Table of Content
	History
	Design Features
	Wagner Cone Pr
	Instruments
	Indications and
	Preoperative Pla
	Surgical Technic
	Postoperative T
	Case Studies
	Implants
	Instruments
	Literature

nts

	4
25	4
Prosthesis	5
	6
d Contraindications	7
Planning	8
ique	9
Treatment	18
	19
	20
	21
	24

History

• 1990: First implantation

- 1992: Market introduction
- 2006: Slight design modification (no design change on the zone of primary fixation):
- Enlarged proximal shoulder with ribs till the tip of the shoulder for a bigger surface of osseointegration
- Slim neck and short cone for a better range of motion
- 2006: Additional offset version 125° to better restore the anatomy

Design Features

- Uncemented implant with free setting of antetorsion
- Designed for difficult bone conditions at the proximal end of the femur and for CDH cases
- Tapered shape with an angle of 5 degrees for press-fit fixation
- 8 longitudinal ribs for rotational stability
- Standard and offset version for a better restoration of the anatomy

Wagner Cone Prosthesis Hip Stem

The *Wagner Cone Prosthesis* Stem is designed for uncemented fixation in difficult bone conditions at the proxi mal end of the femur and for CDH cases.

The surface of the prosthesis is roughblasted which, together with the characteristic shape, promotes bony apposition over a large area.¹

The circular tapered stem is not subject to any rotation force during insertion, i. e. the angle of antetorsion can be determined by the surgeon. The stem has 8 longitudinal ribs. The relatively sharp ridges of the ribs cut into the bone, thus allowing for optimal rotational stability.² This also explains the fact that the typical thigh pain associated with some uncemented prosthetic systems is practically unknown with the Cone Prosthesis³. In addition to providing rotational stability, the sharp longitudinal ribs of the stem are also beneficial for bony apposition. Schenk's¹ investigations have shown very clearly that bone forms and attaches preferentially on the sharp-edged prominences of the implant and less in the hollows of the surface.

In order to achieve a broad-based support of the prosthesis in the region of the calcar, the medial rib is inserted distally to this area into the convex support surface. The ribs on the lateral part start from the tip of the shoulder in order to ensure the greatest possible area of contact in the trochanter. This provides rotational stability and improves osseointegration.



The round stem facilitates unimpeded rotation during implantation to adjust the antetorsion angle.

¹ Schenk R.K., Wehrli U. Zur Reaktion des Knochens auf eine zementfreie SL-Femur-Revisionsprothese. Orthopade. 1989; 18: 454–462.
² Bühler D., Berlemann U, Lippuner K, Jaeger P, Nolte L. Three-dimensional primary stability of cementless femoral stems. Clinical Biomechanics. 1997; 12: 75–85.
³ Wagner H., Wagner M. Cone Prosthesis for the hip joint. Arch Orthop Trauma Surg. 2000; 120: 88–95.



1990-2006

From 2006 Wagner Cone Prosthesis 125° and 135°

2

As the CCD angle and the offset are not constant values, the *Wagner Cone Prosthesis* Stem is now available in 2 different CCD angles, 125° and 135°. This provides a wider range of offset options, which allows an adequate restoration of biomechanical parameters, as the center of rotation, the CCD angle and the leg length.

Both versions are available in 12 diameters from 13 to 24 mm to fit the individual width of the medullary canal.

Instruments

Surgeons have a set of user-friendly instruments at their disposal for implantation of the Wagner Cone **Prosthesis Stem. The core instruments** are reamers which are used for the careful preparation of the medullary canal as well as modular trial stems used for determining the most adapted Wagner Cone Prosthesis Stem version and the best-suited size of implant.

Reamers

The Wagner Cone Prosthesis Stem, with its circular cross-section, is indicated particularly for slender configurations of the proximal femur, as well as for cases involving pathologic morphology. When these indications are present, an important focus should be placed on the preparation of the medullary canal in the most bone-preserving manner. The use of reamers allows the surgeon to prepare the medullary canal with care and precision, even in cases of poor bone quality of the proximal femur where the use of rasps

Modular Trial Stems

Trial stems are used to determine the exact positioning and correct size of the final implant. The trial stems of the Wagner Cone Prosthesis Implant are modular with one distal part for each size and two different proximal parts, 125° and 135°, per size. This allows maximal intra-operative flexibility during trial reduction. The proximal part can be exchanged in situ leaving the distal part in the bone to avoid damage to the bone.

Please note that the distal parts of the trial stems have only four ribs (instead of eight, as on the implants) to facilitate the extraction of the trial stem and to avoid unnecessary damage to the bone during the trial procedure. The trial stem may be inserted as far as the intended anchoring depth of the implant to assess accurately the tension of the soft tissue, range of motion and degree of antetorsion.

Indications and Contraindications

Indications

The Wagner Cone Prosthesis Hip Stem is designed for cylindrical proximal femoral bone that could fracture when conventional flared stems are used. The Wagner Cone Prosthesis Stem is also designed for deformities of the femur where fixation of conventional stems is problematic. Specifically, the Wagner Cone Prosthesis Stem is indicated when the following factors are present:

1. Cylindrical configuration of the proximal medullary cavity where insertion of conventionally shaped prosthetic stems causes problems. These conditions are found especially with congenital dysplasia of the hip (CDH) and coxa vara congenita; they are also found with a very delicate bone structure, frequently in combination with coxa valga.

2. Increased antetorsion of the femoral neck, e.g. CDH, where the cross-section of the proximal medullary cavity is anteverted even after resection of the femoral neck, forcing prosthetic stems with a flat or transverse oval profile into antetorsion. With the circular cross section of the *Wagner Cone Prosthesis* Stem, the angle of antetorsion can be adjusted as desired.

3. Deformities and intramedullary bony scarring of the proximal end of the femur after osteotomies, fractures and growth disorders or congenital deformities. Preparing the medullary cavity to receive the prosthesis with conventional reamers can be very tedious or even impossible, whereas preparation with the conical reamer of the Wagner Cone Prosthesis Stem can be carried out more easily and safely.



Contraindications

The first contraindication is the trumpet-shaped proximal widening of the medullary cavity where no support for the prosthetic stem in its middle and proximal thirds is available. In addition the Wagner Cone Prosthesis Stem should not be considered when there is considerable weakening of the bone structure at the proximal end of the femur.

Preoperative Planning

The preoperative planning follows standard procedures. A good-quality X-ray template is essential. The first step in planning consists in selecting suitable implants for the acetabulum and the femur using the X-ray templates on the original X-ray films.

When selecting the size of the *Wagner Cone Prosthesis* Stem it is important that the configuration of the femur allows close contact between the middle third of the prosthetic stem and the cortex, and not just that the tip of the stem fits tightly in the medullary cavity.

Selection of the correct stem diameter is particularly important. The most common mistake consists in choosing a stem diameter that is too thin. Such a decision can result in secondary subsidence of the prosthesis in its conical fixation. The outline on the planning template corresponds exactly to the dimensions of the implant. In choosing the diameter, it must be remembered that reaming with the reamer removes a thin layer of bone and that the sharp longitudinal ribs cut slightly into the bone during insertion. The outline of the prosthetic stem on the planning template must therefore overlap the inner outline of the cortex in the region of the middle third of the stem by 1 mm on each side.

Furthermore, the most adapted version of the *Wagner Cone Prosthesis* Stem (125° or 135°) to best restore the offset, the center of rotation and the CCD angle is selected.

Planning drawing: On the outline drawing of the pelvis, the position of the cup implant with the center of rotation is first sketched and the current and desired position of the tip of the trochanter is marked in order to check the leg length. Using the X-ray template, the outline of the selected *Wagner Cone Prosthesis* Stem is then transferred to the planning sketch and the line of resection is also drawn from the template. The planning sketch is now laid on the X-ray film and the outline of the femur is transferred carefully. The tip of the greater trochanter on the X-ray is at the level of the previously made marking for the desired trochanter position.

Finally, the distance between the cone of the stem and the proximal limit of the lesser trochanter is measured. In reconstructing deformed hip joints, further marking points can be given and their distances measured. All longitudinal measurements must be made according to the scale on the template as this takes into account the degree of magnification of the X-ray. All measurements should be entered on the planning sketch so that they can be referred to during the operation.

Surgical Technique

The *Wagner Cone Prosthesis* Hip Stem can be implanted using all of the usual surgical approaches. However, posterior access with the patient in the lateral position is particularly suitable: the reamer for the *Wagner Cone Prosthesis* Implant has a straight stem which is introduced into the axis of the medullary cavity. With the posterior approach, when the hip and knee are flexed, the way to the medullary cavity is free without the need for temporary removal of the greater trochanter and without the instrument exerting pressure on the muscles.

With the lateral, transgluteal and anterior approaches, retraction of the muscles is more difficult. Moreover, with the posterior approach, the incision is smaller and there is less blood loss with the patient in the lateral position. This appears particularly apparent in obese patients. The incision or resection of the posterior joint capsule is a critical issue in the posterior approach. Posterior dislocation of the prosthesis can occur more readily during the healing phase, if the cup and/or the stem are placed in insufficient anteversion.

This problem can be minimized with a trial reduction with the trial stems before definitive implantation of the *Wagner Cone Prosthesis* Hip Implant. But nonetheless, this phenomen requires particular care.

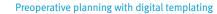

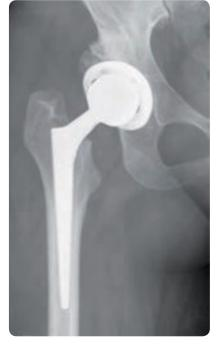

Postoperative

Positioning of the Patient and Incision

Place the patient in lateral position. The skin incision is 3 cm posterior to the intertrochanteric ridge, running in the direction of the fibers of the gluteus maximus and fascia lata.

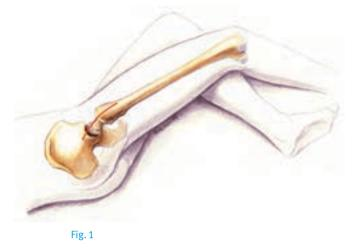

The gluteus maximus and fascia lata are split in the direction of the fibers.

By retracting the gluteus maximus and fascia lata, the greater trochanter and short external rotators are exposed.

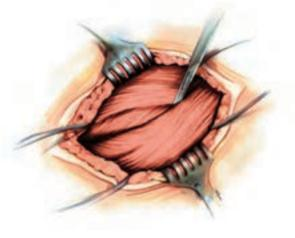

Fig. 2

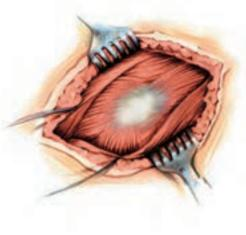

The sciatic nerve is identified. Perineural adhesions can be resected. Division of the tendon of gluteus maximus is very rarely necessary.

The short external rotators including the piriformis muscle are detached from the greater trochanter. Slight internal rotation of the leg facilitates the dissection. The hip joint is then exposed.

After exposure of the hip joint, Hohmann retractors are inserted at the cranial and caudal margins of the femoral neck and the posterior hip capsule is incised or resected. Another Hohmann retractor with a sharp tip is then inserted under the posterior rim of the acetabulum.

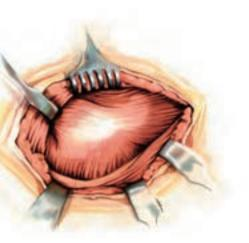



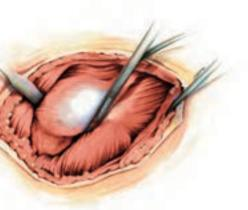

Fig. 5

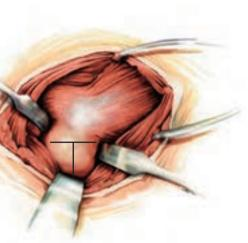



Osteotomy of the Femoral Neck

The head of the femur can be carefully dislocated by a combined movement of internal rotation, flexion and adduction. The resection line is then marked according to preoperative planning and considering the deformity of the femur.

If dislocation cannot be achieved, even after further soft tissue detachment, an in situ osteotomy of the femoral neck is performed.

Osteotomy of the femoral neck at the marked site is performed. The osteotomy with the oscillating saw should involve only the medial $2/_3$ of the cross section of the femoral neck so that the saw does not run into the greater trochanter. The remaining third is divided with a chisel along the medial surface of the trochanter in the direction of the femoral shaft.

Remove the femoral head. Insert a retractor at the anterior rim of the acetabulum to expose the entire rim of the acetabulum. Proceed at this point with the preparation of the acetabulum.

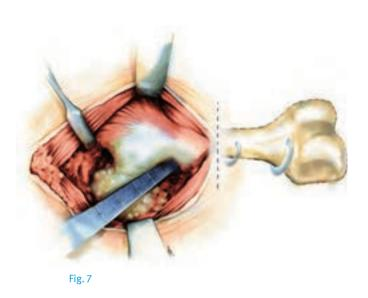

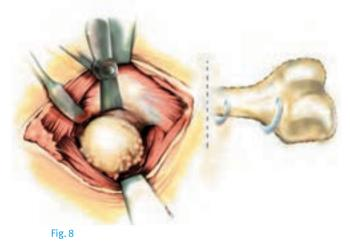

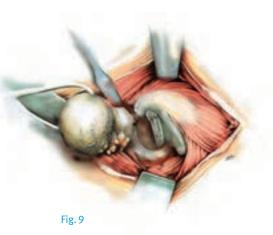

Preparation of the Femoral Canal

Open the medullary cavity with a hollow chisel. At the same time, taking into account the planned antetorsion of $10-15^{\circ}$, the trochanter is grooved inside so that the reamer and prosthesis are not subsequently diverted in a varus direction. The cancellous bone is resected sparingly to allow enough room for the reamer.

Explore the medullary cavity with the medullary cavity gauge. This is used mainly to check that there is free access to the medullary cavity and locates any bony barriers.

The femoral medullary cavity is widened conically with the reamers in the longitudinal direction of the femur until noticeable resistance is felt. The depth of penetration of the reamer is checked with a Kirschner wire which is placed on the tip of the greater trochanter.

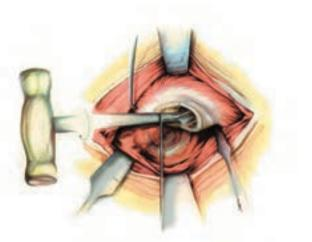

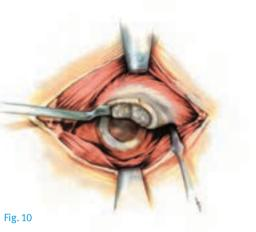



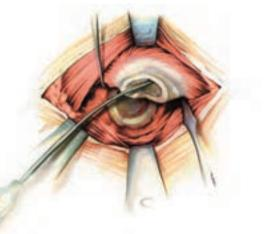

Fig. 11

Fig. 12

Trial Reduction with the Trial Stem

The diameter of the distal part of the trial stem corresponds to the last used reamer. The proximal part of the trial stem is selected according to the CCD angle defined in the preoperative planning, the size is chosen corresponding to the last used reamer.

It is recommended to assemble the trial stem outside of the body and to insert it as a monobloc. Mount the selected proximal and distal part of the trial stem together and tighten the two parts by inserting and tightening the screw for trial stems (Fig 13a/13b). Insert the trial stem in the femur until it is properly seated (Fig. 14).

When there is severe preexisting antetorsion, make sure that the prosthesis is placed in the corrected position so that the neck of the prosthesis is not sitting on the rim of the cortex of the femoral neck. If necessary, some bone must be removed with a fine chisel until there is a sufficient gap between the neck of the prosthesis and the bone.

Select the trial head size as templated and seat it onto the trial taper.

Next, the hip is reduced. Leg length, offset and range of motion are checked.



If the trial reduction does not yield the desired result it can be repeated as often as necessary by using the following possible options to better restore the anatomy:

- Use of different lengths of trial heads.
- Exchange and replacement of the proximal part of the trial stem in situ by the other version of the proximal part (either 125° or 135°). The proximal part is replaced by first untightening and removing the screw. The proximal part can then be removed with the extractor for the proximal parts and be replaced with the other version of proximal part (Fig. 15a and 15b).
- Changing the antetorsion by rotating the proximal part only. This can be done in situ by untightening the screw and turning the proximal part until the desired antetorsion is reached.
- Proceeding with the next diameter reamer after removing the trial stem and repeating the trial step with the appropriately sized trial stem.

The trial reduction is repeated as often as necessary until optimal offset, leg length and stability are achieved.

The trial stem can be removed both as a monobloc assembly by using the extractor on the extractor hole (Fig. 16) and in two steps, first removing the proximal part with the extractor for proximal parts and then the distal part with the extractor for distal parts (Fig. 17).



Fig. 14

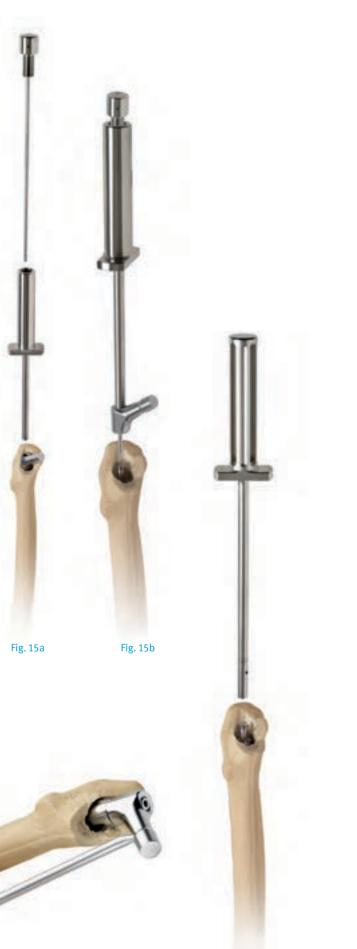

Insertion of the Stem

Insert the prosthesis of the appropriate size by hand until resistance can be felt.

The impactor is used to ensure final seating of the *Wagner Cone Prosthesis* Stem by hammer taps. The spike of the impactor is inserted into the impacting hole in the shoulder of the prosthesis so that the fork-shaped flange surrounds the neck of the prosthesis. With this instrument, the prosthesis is rotated into the desired antetorsion and impacted into its definitive position with a few moderate hammer blows. The stability of the fixation can be assessed as follows: at first the prosthesis penetrates somewhat deeper into the medullary cavity with each hammer blow until the required stability is reached and the prosthesis does not move any further continuing hammer blows. At the same time, the sound of the hammer blows changes. Finally, the depth of penetration according to the preoperative planning is checked with the use of a tape measure.

When there is a preexisting antetorsion, make sure, that the neck of the prosthesis is not sitting on the rim of the cortex of the femoral neck. If necessary, some bone must be removed with a fine chisel, until there is a gap with approximately 3 mm wide and 10 mm deep between the neck of the prosthesis and the bone.

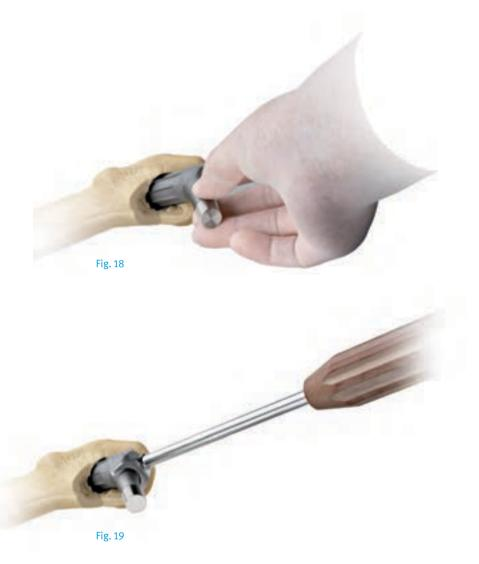

For the final trial reduction, a trial head is seated on the stem taper. The hip is then reduced and examined by moving the leg in all directions, especially in flexion and internal rotation. Soft tissue tension is checked with longitudinal traction on the extended leg. If necessary, the prosthesis is re-implanted with adjusted angle of antetorsion and the trial reduction is repeated.

After redislocation, the intermediate spaces remaining between the prosthesis and the bone are filled tightly with the chips of cancellous bone which have been obtained during the dissection. With a very narrow femur, it must be ensured that the medial surface of the prosthetic neck does not lie on the cortex at the site of osteotomy of the femoral neck. If this is the case, the cortex must be removed with a fine chisel until there is a narrow space of at least 10 mm in depth between prosthesis and bone.

After carefully cleaning and drying the taper the selected femoral head is mounted with a rotational movement and rotated further with axial force until it is firmly seated.

The femoral head is seated with one light hammer blow on the head impactor in axial direction.

Upon reducing the joint, the function of the hip is assessed.

The short external rotators are refixed. The redon drain is inserted and the appropriate closure technique is performed.

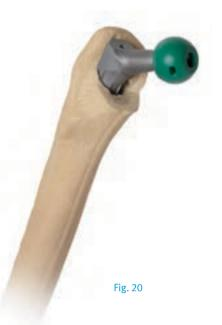

17

Postoperative Treatment

The postoperative treatment depends upon the patient and the bone quality.

Below is an example of a post-operative treatment: After the operation, the affected leg is laid in a foam splint. Beginning on the first day after the operation, the patient is stood beside his bed three times a day. Walking exercises begin on the third postoperative day in the patient's room, and walking to the toilet and in the corridor commence on the fifth day. Partial weight-bearing with two crutches is checked on the scales.

Climbing stairs and isometric training of the hip muscles in the lateral and prone positions start on the fifteenth postoperative day. Getting into a car is practised. The patient is discharged home after 3 weeks with instructions to continue partial weight-bearing and the isometric muscle exercises and to omit passive movement exercises.

The first follow-up examination takes place three months after the operation. Depending on the X-ray findings, there is usually a gradual transition to full weight-bearing within four weeks. Patients are advised against sporting activity for the next few months.

Case Studies

Case 1

Old version of the Wagner Cone Prosthesis Hip Stem

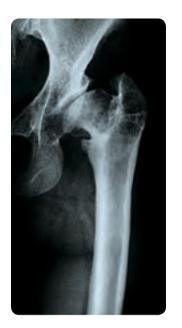

Advanced and very painful dysplastic arthritis of the left hip in a 39-year-old woman.

a conical screw cup.

Case 2

New version of the Wagner Cone Prosthesis Hip Stem

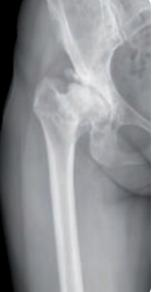



Preoperative

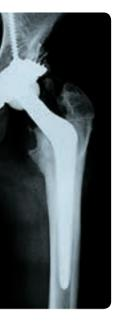

3 weeks after implantation of the *Wagner Cone Prosthesis* Stem and

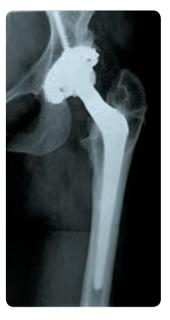

7 years after implantation of the prosthesis there is normal free-of-pain function, and the bone structure is homogeneous with structural adaptation to the mechanical loading.

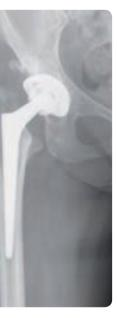

Postoperative (A/P wiew)

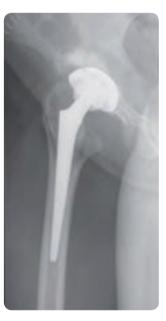

Postoperative (M/L wiew)

Implants

Wagner Cone Prosthesis[®] 125° Wagner Cone Prosthesis[®] 135° Hip Stem Hip Stem Protasul[®]-64 Alloy Protasul[®]-64 Alloy 125° 135[°] Taper 12/14 Taper 12/14 Uncemented Uncemented STERILE R STERILE R Lmm Offset mm REF [mm L mm Offset mm REF [mm 13 115.0 27.5 01.00561.213 13 115.0 26.2 01.00561.313 01.00561.214 125.5 29.7 01.00561.314 14 125.5 31.7 14 15 125.7 32.5 01.00561.215 15 125.7 30.4 01.00561.315 16 125.9 33.4 01.00561.216 16 125.9 31.1 01.00561.316 126 2 31 8 1262 342 01 00561 217 17 01 00561 317 17 18

1/	126.2	34.2	01.00561.217	17	126.2	31.8	01.00561.317
18	126.4	35	01.00561.218	18	126.4	32.5	01.00561.318
19	126.6	35.9	01.00561.219	19	126.6	33.2	01.00561.319
20	126.8	36.7	01.00561.220	20	126.8	33.9	01.00561.320
21	127.0	37.5	01.00561.221	21	127.0	34.7	01.00561.321
22	127.2	38.3	01.00561.222	22	127.2	35.4	01.00561.322
23	127.4	39.2	01.00561.223	23	127.4	36.1	01.00561.323
24	127.6	40	01.00561.224	24	127.6	36.8	01.00561.324

Instruments







Handle with quick coupling REF 75.00.25

Gauge for the medullary cavity



Reamer	
[mm	REF
13	75.11.15-130
14	75.11.15-140
15	75.11.15-150
16	75.11.15-160
17	75.11.15-170
18	75.11.15-180
19	75.11.15-190
20	75.11.15-200
21	75.11.15-210
22	75.11.15-220
23	75.11.15-230
24	75.11.15-240



Tray for Wagner Cone Prosthesis® Instruments (complete) REF ZS01.00369.010

Tray base for Wagner Cone Prosthesis® Instruments (empty) REF 01.00369.011

Tray insert for Wagner Cone Prosthesis® Instruments (empty) REF 01.00369.012

Standard tray cover, grey REF 01.00029.031

REF 75.11.40-01a

REF 75.11.15-01

Extractor for Wagner Cone Prosthesis® Stem REF 75.11.00-09

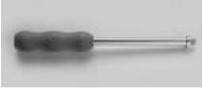

Reduction lever

REF 75.01.38

Upon request



Repositioning tops Size 22 mm 28 mm 32 mm





Trial heads	
Size	REF
[22 12/14 S	73.11.22-05
[22 12/14 M	73.11.22-06
[22 12/14 L	73.11.22-07
[28 12/14 S	01.01559.128
[28 12/14 M	01.01559.228
[28 12/14 L	01.01559.328
[32 12/14 S	01.01559.132
[32 12/14 M	01.01559.232
[32 12/14 L	01.01559.332



Calcar rasp REF 71.00.92

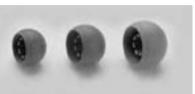

Trial heads	
Size	REF
[28 12/14 XL	01.01559.428
[32 12/14 XL	01.01559.432
[36 12/14 S	01.01559.136
[36 12/14 M	01.01559.236
[36 12/14 L	01.01559.336
[36 12/14 XL	01.01559.436



Repositioning top Size

36 mm

REF 78.00.38-36

Ruler 20 cm

REF 95.00.03

THERE PARTY AND THE PARTY AND

Tray trial stems (complete)		
REF	ZS01.00568.100	
Tray base trial stems (empty)		

Tray insert trial stems (empty)

Standard tray cover grey

01.00568.100

01.00568.101

01.00029.031

REF

REF

REF

Trial stem distal part
[mm
13
14
15
16
17
18
19
20
21
22

23

24

Trial stem proximal pa	art 125°
[mm	REF
13	01.00569.213
14	01.00569.214
15	01.00569.215
16	01.00569.216
17	01.00569.217
18	01.00569.218
19	01.00569.219
20	01.00569.220
21	01.00569.221
22	01.00569.222
23	01.00569.223
24	01.00569.224

Trial stem proximal part	135°
[mm	REF
13	01.00569.313
14	01.00569.314
15	01.00569.315
16	01.00569.316
17	01.00569.317
18	01.00569.318
19	01.00569.319
20	01.00569.320
21	01.00569.321
22	01.00569.322
23	01.00569.323
24	01.00569.324



Screw for trial stems (4 units in the tray)



Impactor/Extractor for distal trial stem REF 01.00569.010



REF 01.00569.113 01.00569.114 01.00569.115 01.00569.116 01.00569.117 01.00569.118 01.00569.119 01.00569.120 01.00569.121 01.00569.122 01.00569.123 01.00569.124

REF 01.00569.001



Extractor for proximal trial stem REF 01.00569.011



Impactor/Extractor

REF 75.00.36



REF 75.85.75



Screwdriver

REF 109.02.030

Literature

H. Wagner and M. Wagner: Cone prosthesis for the hip joint. Reprint from Arch Orthop Trauma Surg (2000), 120: 88–95 Lit. No. 06.00645.012x

C. C. Castelli et al: Radiographic evaluation of the "conus" uncemented stem. Reprint from Hip International , Vol. 9 No. 3, 1999: 133–138 Lit. No. 06.00704.012x

Y.Y. Kim et al: Total hip reconstruction in the anatomically distorted hip – cemented versus hybrid total hip arthroplasty. Reprint from Arch Orthop Trauma, Surg (1998) 117: 8–14 Lit. No.06.00711.012x M. Wagner: Indications, Technical Considerations, and Early Results With Modern Metal-on-Metal Couple in Total Hip Arthroplasty. Reprint from Seminars in Arthroplasty, Vol. 9, No. 2 (April), 1998: 143–156

H. Wagner, M. Wagner: Konische Schaftverankerung zementfreier Hüftprothesen – Primärimplantation und Prothesenwechsel Sonderdruck aus "Endoprothetik", E. W. Morscher (Hrsg.): 278–288 (1995) Lit. No. D000232x

H. Wagner and M. Wagner: Conical Stem Fixation for Cementless Hip Prostheses for Primary Implantation and Revision Reprint from "Endoprosthetics", E. W. Morscher: 258–267 (1995) Lit. No. D000234x

Disclaimer

This documentation is intended exclusively for physicians and is not intended for laypersons. Information on the products and procedures contained in this document is of a general nature and does not represent and does not constitute medical advice or recommendations. Because this information does not purport to constitute any diagnostic or therapeutic statement with regard to any individual medical case, each patient must be examined and advised individually, and this document does not replace the need for such examination and/or advice in whole or in part.

Please refer to the package inserts for important product information, including, but not limited to, contraindications, warnings, precautions, and adverse effects.

Contact your Zimmer representative or visit us at www.zimmer.com



Lit. No. 06.01404.012 - Ed. 2011-01 ZHUB

