EXAM	IMAGE DESCRITPION	IMAGE
Abdomen	C1-6-D B-Mode liver nodule image with Advanced SRI CINE	LOGIQ  2- 2- 6-
Abdomen	C1-6-D B-Mode with Advanced SRI image of the liver using CTO	TR Me  TO THE AND
Abdomen	C3-10-D B-Mode with Advanced SRI image of the left kidney	Lt Kidney Long    Fill   68
Abdomen	L2-9-D B-Mode with Advanced SRI CINE image of bowel	Image65  DEMO  LESS A FIRST BOOK GOSS S. (A.S./S SKBL/Z D/S) Z Ro Phos Accessor

Abdomen	C2-9-D B-Mode Dual image of pancreas with and without Advanced SRI	Mill   Red S   C2   Malibrata
Abdomen	C2-9-D B-Mode CINE image of pancreas	Lodiq  F 0  S  S  S  S  S  S  S  S  S  S  S  S  S
Abdomen	C1-6-D B-Flow with Advanced SRI Dual view CINE of Celiac trunk, Hepatic and Splenic arteries	DEMO
Abdomen	C2-9-D B-Mode with Advanced SRI CINE image of liver lesion and ascites	Logiq
Abdomen	C1-6-D Hepatic Assistant image in simple Dual view visualization	Manual   M

Abdomen	C1-6-D B-Mode with Advanced SRI image of the liver using CTO	Of Healthcare    META   TRO2   CL6
Abdomen	C3-10-D B-Mode with Advanced SRI image of the left kidney	MISUS   115 0.08     C. 5 1.00     Abdramen
Abdomen	C1-6-D B-Mode with Advanced SRI liver with lesion	Mark
Abdomen	C2-9-D B-Mode with Advanced SRI CINE of Pancreas	ImageOS  Ima
Abdomen	C1-6-D Dual view B-Flow with Advanced SRI CINE of Aorta	DEMO

Abdomen	C2-9-D liver lesion with Color Flow CINE	LOGIQ  18  5  9  10-  Image53
Abdomen	C1-6-D B-Mode liver Transjugular Intrahepatic Portosystemic Shunt (TIPS) CINE with CTO active	LOGIO    To   To   To   To   To   To   To   T
Abdomen	C1-6-D liver PW Doppler of TIPS	PS 250.6 cm/s ED 216.3 cm/s  DEMO  AC 35 100  AC 35 100
Abdomen	C3-10-D B-Mode with Advanced SRI kidney	Rt Kidney Long oseq  Rt Kidney Long Oseq  PH 0.5 Its 0.8 Cs 3.0 Abditions to the first of the fi
Abdomen	C2-9-D B-Mode with Advanced SRI left inferior abdomen with free fluid	MI U.S   IIs 1.0   Cc 9   Abdomon   III   Cc   Cc 9   Abdomon   III   Cc   Cc 9   Abdomon   III   Cc   Cc 9   Cc   Cc 9

Abdomen	C1-6-D B-Mode with Advanced SRI large Spleen using CTO	GI Healthcare  ADM    MI_1A   Th_0.3   C1.6   (do.a.d   r.8   3.5   (do.a.d   r.8   3.5
Abdomen	C1-6-D B-Mode with Advanced SRI CINE of the liver and gallbladder with ascites	Image61  TK St CFILX: Fro.A.S Gn.44 S+ /A:3/3 Map B/o LFI S LFZnR DR63 A096100
Abdomen	C1-6-D B-Flow with Advanced SRI CINE of Celiac Artery Trunk	Image35 DEMO  10-  10-  11-  11-  11-  11-  11-  11
Abdomen	C3-10-D B-Mode with Advanced SRI of right kidney	Rt Kidney Transpec
Abdomen	C1-6-D B-Mode CINE liver	Image43  Ft. 55 SRJ 1540 CHI-X Frall S Gn39 S/AA/3 MSb B ORS A DRSA AOS DO

Abdomen	C2-9-D Hybrid B-Flow with Advanced SRI CINE of right kidney	Image15  Call to List State on Could Did in Artistical Bir French in State Call Activities and Did in Call Birth and Call Call Call Call Call Call Call Cal
Abdomen	C2-9-D B-Mode with Advanced SRI CINE of gallbladder stones with CTO active	ERISE OF INS Frais O GASO S+/A3/2 March/3 Of to \$m/Parso Acissado
Abdomen	C1-6-D B-Mode liver, Inferior vena cava and aorta	GE Healthcare O1/21/18/0415/91PM ADM MI.1.4 IIs 00 CL 6 Road HE 75 CL 6 Road CL 6 Road HE 75 CL 6 Road CL 6 Road HE 75 CL 6 Road CL 6 Ro
Abdomen	C2-9-D Hybrid B-Flow with Advanced SRI CINE capture of right kidney	Image15  Image15  Image 15  Image 15
Abdomen	C1-6-D B-Mode with Advanced CINE of liver TIPS	Image03  L10.  Text Prod 5 GnA4 St/A5/3 Sk 8/0 D10 2 Pm/DR54 A034100

Abdomen	C2-9-D B-Mode with Advanced SRI CINE of spleen	FLOGIQ  5-  5-  10-  10-  118-  FLOGIQ  FLOGIQ
Abdomen	C2-9-D B-Mode CINE of spleen and left kidney demonstrating cSound™ architecture	LOGIQ  FOR STANDARD CONTROL OF THE STANDARD CONTROL OT
Abdomen	L2-9-D B-Mode with Advanced SRI CINE of bowel	Image19 DEMO  Im
Abdomen	C1-6-D Microvascular Imaging (MVI) with Radiant <i>flow™</i> of liver lesion	GE Healthcare  MI 1.4 Th 0.5 C1-6 (cto.a.d cto.a.d cto
Abdomen	Bowel B-Mode CINE image L2-9-D	Image19 DEMO  Fig. 7 This is Frod a Gn48 SIAA/3 Mac/8/0 Diffs (An Shice Acres 10)

Abdomen	C1-6-D B-Mode with Advanced SRI enlarged liver using 6Mhz showing image uniformity and penetration with cSound architecture	GE Healthcare  MI.1.3 Tis.0.3 C1.6  [AbdDetail fig. 24  F. 67cm 90 - nn 40 - nn 40 - nn 40 - nn 10 - n
Abdomen	L2-9-D B-Mode image with Advanced SRI bowel with CTO active	Image65  DEMO  No. # CRISC Free 0.0 Gn 38 S+/A.3/3 Sk.48/2 D-& 2 水
Abdomen	C2-9-D B-Flow with Advanced SRI CINE of Spleen	Image37  Image37  In \$\mathred{\text{Figs.0 Gn32 s.} \( \text{inc2} \) is sk. (b) 0 011 \$\mathred{\text{PintB 0}(\text{Ry Pints 0} \text{coss100})} \)
Abdomen	C2-9-D B-Flow with Advanced SRI CINE capture of Spleen	Image37  Image37  Image37  Image37  Image37
Abdomen	C2-9-D B-Flow with Advanced SRI CINE of Spleen	Image37  Image37  Image37  Image37  Image37

Abdomen	C2-9-D B-Mode with Advanced SRI CINE in liver with CTO active	Image 39 LIOL  IRAS (Flox Fras 0 Gn50 \$x/A/3/3 Musch/2 (Pto.PzmP DREO ACM/10)
Abdomen	L2-9-D B-Mode with Advanced SRI CINE image of bowel with CTO active	Image65  Ex 6% CFLox Fraso Gn38 S+ (Acs/3 Sk-81/2 D/M) z Pro Miss Ac/8100
Abdomen	C2-9-D B-Mode with of Pancreas with Advanced SRI	CE Healthcare  M1.3. Th: 0.5 (2.9 pt all fill fill fill fill fill fill fill
Abdomen	C1-6-D B-Flow with Advanced SRI Dual visualization of spleen CINE image	Of treathcare  NO 1.5 Th 1.2 C.1.6 Addresses  18 11  1.0002  10 12 Addresses  10 12 Address
Abdomen	C1-6-D liver lesion B-Mode image with Advanced SRI	CE Healthcare  MI 1.4

Abdomen	C1-6-D B-Flow Dual visualization with	© G Holificare M1.3 Th.12 CLS Abdamen 45 1
	Advanced SRI and CINE capture	Page
Abdomen	C2-9-D B-Mode CINE of liver using Advanced SRI and CTO active	Image/3  Fr. 8 GTI X: Fras D GnS0 5+/A3/3 Mao:8/2 LBCs/Zn® DR60 A0%100
Abdomen	C2-9-D B-Mode with Advanced SRI aorta and left lobe of liver with CTO active	GE Healthcare  ADM    MI 1.5   18 0.5   G2 9   Abstracil   Hi   Abstracil
Abdomen	C1-6-D B-Flow with Advanced SRI Dual visualization Capture Recon of spleen	Of Hoofbcare  18 13 Th.12 CLA Abdoment  18 11  19 12  19 13 Th. 12 CLA Abdoment  18 11  19 12  19 13 Th. 12 CLA Abdoment  19 11  19 12  19 13 Th. 12 CLA Abdoment  19 11  19 12  19 13 Th. 12  19 14 Th. 12  19 15 T
Abdomen	L2-9-D B-Mode virtual convex gallbladder	Gi Hoshbare  Mi 1.4 119.25 12-9  Rosel  1 7  1 7 1 1 1 1 1 1 1 1 1 1 1 1 1 1 1

Abdomen	C1-6-D B-Mode CINE gallbladder with sludge and ascites with Advanced SRI	Image61 Image
Abdomen	C2-9-D B-Mode with Advanced SRI CINE liver and IVC with CTO active	Image37
Abdomen	C1-6-D B-Mode with Advanced SRI of liver	GE Healthcare  MI 1.4 Tb 0.3 CL 6 Alabetail  FR 31  FR 31
Abdomen	C2-9-D B-Mode with Advanced SRI of liver with Ascites	MI 1.0   Th 1.2   C2-9   Abdomen   F4   As   C2-9   Abdomen   F4   As   C2-9   Abdomen   F4   As   C2-9   Abdomen   F4   As   C2-9   As
Abdomen	C1-6-D B-Mode with Advanced SRI of liver	GE Healthcare  MI 1.4 Tb: 0.5 C1-6   Abd/Detail   F

Abdomen	C1-6-D bladder jets with Color Flow and Radiant <i>flow</i> ™	GE Healthcare  MI 14 Hs.0.7 C.1.0  Recal  F. 0.7 100  -0.
Abdomen	C1-6-D hepatic vein with Color Flow using Radiant <i>flow</i> and PW Doppler	M9 1.2 The O.D CL G. Abditional Fig. 1 The O.D CL G. Abditional Fig. 2 The O.D CL G. Abditiona
Abdomen	C1-6-D B-Mode liver hepatic veins with Advanced SRI	GE Healthcare  MI 1.4 Th 0.3 CL 6. Malbhatall FR 31  FR 31
Abdomen	C1-6-D liver Ultrasound Guided Attenuation Parameter (UGAP) measurement in Dual visualization with Quality indicator map and Attenuation map	Of Healthcare  No 1.3 Th (5) C.1.0  AUC.CID  1 1  1 1  1 1  1 1  1 1  1 1  1 1  1
Abdomen	C1-6-D 2D Shear Wave measurement of liver in Dual view	GF Healthcare  ME 1.3 Th GA C1 6  AND C10  THE CALLED TO T

Abdomen	C2-9-D B-Mode CINE with Advanced SRI liver/kidney interface	ABO ABD
Abdomen	C1-6-D B-Mode with Advanced SRI urine filled bladder	CE Healthcare   MI 1.4   IIs 0.0   C3 to   Abdomon   Abd
Abdomen	C2-9-D B-Mode with Advanced SRI liver	M1.0   18.05   (2.9   Abd Dental   18.05   (2.9   Abd De
Abdomen	C1-6-D B-Mode with Advanced SRI gallbladder stone	GE Healthcare  MI 1.3 Th OA CL 6 Abdomen  F 0 CH 1.3 Th OA CL 6 Abdomen  F 0 CH 2.3 Th OA CL 6 CL 6 Abdomen  F 0 CH 2.3 Th OA CL 6 CL 6 Abdomen  F 0 CH 2.3 Th OA CL 6 CL 7
Abdomen	C2-9-D B-Mode with Advanced SRI gallbladder	MI 1.2   Hs 0.0   C.9   Abd Tetal

Abdomen	C2-9-D B-Mode with Color Flow using Radiant <i>flow</i> Common Bile Duct	OE Healthcare    M1.2   18.1.2   12.2
Abdomen	C1-6-D Color Flow CINE of liver TIPS	10. 00/s Image21 DEMO 15. 10. 15. 15. 15. 15. 15. 15. 15. 15. 15. 15
Abdomen	C1-6-D B-Flow with Advanced SRI CINE of liver TIPS	Image22  DEMO TIPS  FREST SERVINGO BE: Frazo Gaso S-MAS/S St. 200 21 FG zmo DRS7 PRII ACCRICO P
Abdomen	C1-6-D B-Flow with Advanced SRI CINE of liver TIPS	LOGIQ  DEMOTIPS  10.  DEMOTIPS  TO SEE FINA OF THE FINA OF THE SEE AND THE SEE AND ADDRESS OF THE SEE AND THE SEE
Abdomen	C1-6-D B-Flow with Advanced SRI Dual visualization CINE of liver TIPS	Timage24  FR. # 5 = 1460 III Fra4.0 Gn38 014.0 A0%1 M IP 1 784.0 Gn50.0 S+/A3/3 S4-0.0 € IR # IM3 7/O

Abdomen	CT liver image	
Abdomen	CT kidneys image	
Abdomen	CT liver image	
Abdomen	C1-6-D liver lesion with CTO active Volume Navigation fusion with CT image	
Abdomen	L2-9-D liver lesion with CTO active Volume Navigation with Ultrasound image	Ca health care  None

Abdomen	L2-9-D liver lesion measurement with CTO active Volume Navigation with Ultrasound image	None    Second series   Tris
Abdomen	C1-6-D liver lesion with CTO active Volume Navigation fusion with CT image	On health care  Conditions  On the conditions  Name  On the conditions  On the conditions
Abdomen	C2-7-D liver lesion with CTO active Volume Navigation with Ultrasound CINE and 3D GPS with biopsy guide displayed	Image29
Abdomen	C2-7-D B-Mode CINE of liver lesion with CTO active and biopsy guide displayed	MBX2 80"   COSIC
Abdomen	C1-6-D B-Mode liver lesion	Oct health care

Abdomen	C1-6-D liver lesion Volume Navigation fusion with CT image	Photography Vert
Abdomen	C1-6-D B-Mode CINE liver lesion Volume Navigation fusion with CT image	Ot held car sodore tens
Abdomen	C2-9-D B-Flow with Advanced SRI CINE of kidney	Image20
Abdomen	C2-9-D B-Flow with Advanced SRI in Dual visualization of kidney	0000000 (1999)  18 17  18 17  19 17  19 18 18 18 18 18 18 18 18 18 18 18 18 18

EXAM	IMAGE DESCRIPTION	IMAGE
CEUS	Contrast Enhanced Ultrasound (CEUS) arterial phase liver lesion CINE L2-9-D	
CEUS	CEUS late arterial to early portal-venous phase CINE L2-9-D	
CEUS	CEUS late phase liver lesion CINE C1-6-D	LONG
CEUS	C1-6-D B-Mode with Advanced SRI liver lesion with CTO active	TE Ma  F 0 TH 42  - Con 4 50  - Way Did  - Way Did  - O 14 0  - O

CEUS	C1-6-D B-Flow with Advanced SRI Dual visualization liver lesion	DEMO 19
CEUS	CEUS Portal Venous phase liver lesion L2-9-D	LOSIQ C
CEUS	CEUS beginning late phase CINE liver lesion L2-9-D	LODIO P. O
CEUS	CEUS late phase CINE liver lesion C2-9-D	DEMO 18.
CEUS	CEUS late phase CINE liver lesion C2-9-D	DEMO 12

CEUS	L2-9-D Seven minutes post CEUS CINE MVI with Radiant flow of liver lesion	LOGIQ
CEUS	C2-9-D B-Mode CINE liver lesion	LOGIQ
CEUS	CEUS late phase liver lesion CINE C2-9-D	1.2ml
CEUS	C1-6-D B-Mode with Advanced SRI liver lesion with CTO	COSSO  CR. 46  F. 67 (Fig. 4.5) - 68 (-5.6) - 69 (-6.6) - 7.72 - 9 (-6.6) - 9
CEUS	CEUS arterial phase Hybrid Visualization CINE liver lesion C1-6-D	COGIQ F 07

CEUS	CEUS late arterial phase Hybrid Visualization CINE liver lesion C1-6-D	Lodiq
CEUS	CEUS late phase CINE liver lesion L2-9-D	LONG  DEMO

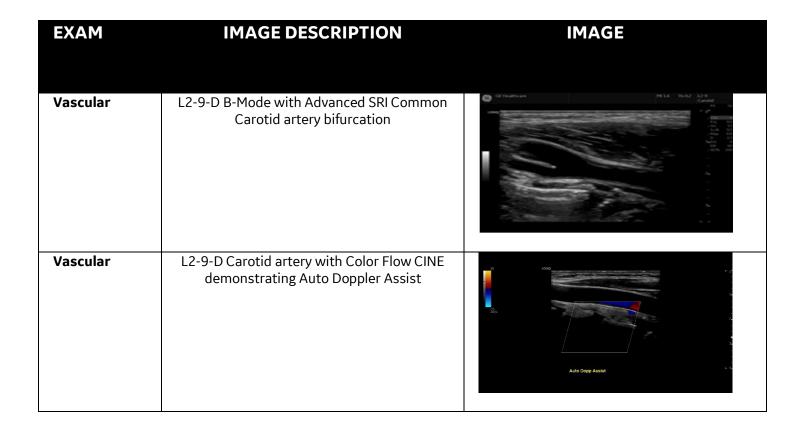

Vascular	L2-9-D Carotid artery with Color Flow CINE	LOGIQ  3.4  3.5  3.5  3.5  3.6  3.6  3.6  3.6  3.6
Vascular	L2-9-D Carotid artery bifurcation with Color Flow Cine	Image154  Image1
Vascular	L2-9-D B-Flow with Advanced SRI Hybrid visualization Carotid artery bifurcation CINE	Image156  S. Image156  S. Image156
Vascular	L2-9-D Internal Carotid artery with Color Flow and PW Doppler	NICT ACC
Vascular	L2-9-D Vertebral artery with Color Flow CINE	LOGIQ  1  29  crits  Image157  VERT  IMAGE OFFICE PROJECT OFFICE

Vascular	L8-18i-D B-Mode with Advanced SRI CINE of Jugular vein	DEMO  THE STATE COMES SHALLES SOLES AND STATE ADMINISTRATION  THE STATE OF THE STATE SOLES AND STATE ADMINISTRATION  THE STATE OF THE STATE OF THE STATE SOLES AND STATE ADMINISTRATION  THE STATE OF THE STATE OF THE STATE SOLES AND STATE ADMINISTRATION  THE STATE OF
Vascular	C1-6-D Iliac artery Color Flow and PW Doppler	GE The difference (PE COR   PE
Vascular	L2-9-D Femoral artery Color Flow with Radiant <i>flow</i> and PW Doppler	## SEA TO
Vascular	L2-9-D Anterior Tibial artery Color Flow with Radiant <i>flow</i> and PW Doppler	OEMO 11s 0A L2 9  FG 14s 4s  FG 15s 6A.1 cm/s  LO 7.7 cm/s  LT ATA MID  DEMO ROYALI AC 60  FG 15s 0A S  FG 15
Vascular	L2-9-D Anterior Tibial artery Color Flow with Radiant <i>flow</i> and PW Doppler	## CE The address   PE CO   PE

Vascular	L3-12-D B-Mode with Advanced SRI in lower extremity venous Dual view	Oct healthcare  IN 12 IN 02 L3 12  IT 12  IT 15  IT
Vascular	L3-12-D B-Mode with Advanced SRI greater saphenous vein	COMO Lett GOV
Vascular	L3-12-D B-Mode with Advanced SRI in Virtual Convex of superficial vein	OF NO MICHAE MID THIGH
Vascular	L3-12-D MVI CINE of superficial vein	Image 165 MEDIAL MID THICH LONG  PLOTE FRUIDO GRED DS.S. ACHISON MOS. Park. (\$220 SIALIS MITO 24 WITS \$13 PLATES)
Vascular	L6-24-D B-Mode CINE of superficial vein lower extremity	Image167

Vascular	L6-24-D B-Mode CINE of superficial vein lower extremity	Image 169  TO STUDY Frazo a Great Status Marrish UPLs ProPlance April 100
Vascular	L6-24-D MVI with Radiant <i>flow</i> CINE of superficial vein lower extremity	Image168  III 9 (Fit Fre24.0 Grida D1.5 Ac/4100 MV/ \$7 0 \$2.0 \$2.20 S/A2/6 PRIFO.16 WF \$7 0 \$4.00

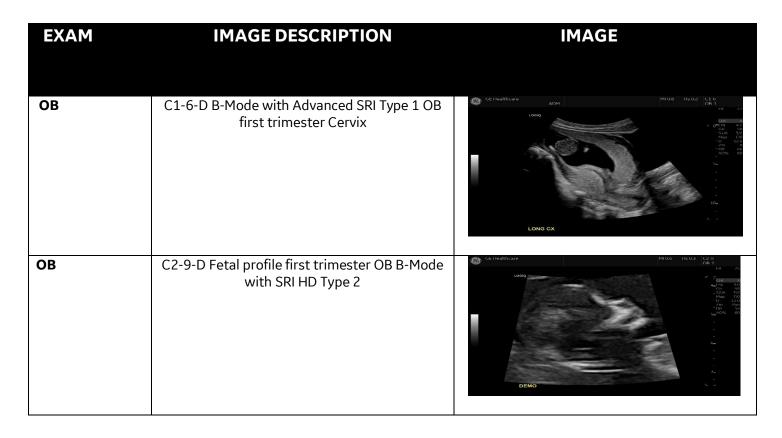

ОВ	C2-9-D Fetal Nuchal translucency first trimester OB B-Mode with SRI HD Type 2	CE Healthcare  O0.000,000  O0.0000  O0.000
ОВ	C2-9-D Fetal Intracranial translucency first trimester OB B-Mode with SRI HD Type 2	ODCO/OD  ODC
ОВ	C2-9-D Fetal profile first trimester OB B-Mode with SRI HD Type 2	Ch   He althouse
ОВ	L2-9-D Fetal abdomen first trimester OB B- Mode with Advanced SRI Type 1	CE Healthcare    Pi 0.0   Th 0.5   L2.9
ОВ	C2-9-D Fetal profile first trimester B-Mode with Advanced SRI Type 2	GE Healthcare  ADM  IDEO  GR 11  FIG. 7  GR 12  GR 12  GR 12  FIG. 10  FIG. 10

ОВ	C2-9-D Fetal femur for measurement B-Mode with Advanced SRI Type 2	CE   Feelthcare   ADM   MI 0.0   II 0.0   C.2.9   CR. 2/5   Feel   CR. 2/5
ОВ	C2-9-D Fetal Echo 3 vessel view B-Mode with Advanced SRI Type 2	Ot Healthcare    MI 0.0   18:0.4   (C.0)   Front Front   R.1.
ОВ	C2-9-D Fetal Echo Right Ventricular Outflow Tract view B-Mode with Advanced SRI Type 2	CE Healthcare    NI IO.2   CC 9   Frial Frido   Frial Frian Frial Frian Frial Frian Fria
ОВ	C1-6-D first trimester OB Tricuspid Valve PW Doppler	### 33.3.50%  ### 33.3.50%  ### 33.3.50%  ### 15.50%
ОВ	C2-9-D Fetal Echo Left Ventricular Outflow Tract view B-Mode with Advanced SRI Type 2	CE Healthcarre    MI 0.5   IIs.02   C.2.9   Farm Fries   R.

ОВ	C2-9-D Fetal Echo B-Mode with Advanced SRI Type 2 CINE through heart to stomach	Logiq
ОВ	L2-9-D first trimester Heart Color Flow with Radiant <i>flow</i>	18
ОВ	C2-9-D Fetal Echo four chamber Heart B- Mode with Advanced SRI Type 2	CE Healthcare  ADM    MIOS   Its 0.2   C.5 9   Final Tokin   H   H
ОВ	C2-9-D B-Mode with Advanced SRI Type 2 Fetal humerus for measurement	CE Healthcare    MILOJ   100 to 3
ОВ	C2-9-D Fetal Echo four chamber Heart B- Mode with Advanced SRI Type 2 CINE	

ОВ	C2-9-D B-Mode with Advanced SRI Type 2 fetal profile for NT measurement	CETHealthcare ADM PILO.0 Th. U.S. CC-29 (AB. 7)  LONG  LONG
ОВ	C2-9-D Fetal Echo Aortic Arch view with Color Flow with Radiant <i>flow</i>	Main
ОВ	C2-9-D B-Mode with Advanced SRI Type 2 first trimester fetal profile CINE	LOGIQ
ОВ	C2-9-D B-Mode with Advanced SRI Type 1 fetal Heart CINE	LOGIQ

EXAM	IMAGE DESCRIPTION	IMAGE
GYN	C1-6-D B-Mode with Advanced SRI Type 2 Uterus and full bladder	Of Houlthware  MS 13 Th 0.4 (C1-6 (Sys) 1000 1000 1000 1000 1000 1000 1000 10
GYN	C1-6-D B-Mode with Advanced SRI Type 2 Uterus and full bladder	06 healthcare  161.3 To 06 C1-6 (Cyr)  160.0 T2 (Cyr)  170.0 T
GYN	RIC5-9-D B-Mode with Advanced SRI Type 2 Uterus Endometrium	DEMO  ENDO LMP-10 DAY
GYN	RIC5-9-D B-Mode with Advanced SRI Type 1 Uterus and Endometrium	Ca HealthCare  MEGA III.G1   Gym.  10002  MEGA III.G2   Gym.  110   Gym.  110   Gym.  111   Gym.  110   Gym.  111   Gym.  111   Gym.  112   Gym.  113   Gym.  114   Gym.  115   Gym.  115

GYN	RIC5-9-D B-Mode with Advanced SRI Type 2 Uterus	DEMO  UTERUS  MI 0.8 11: 0.2 (0.5 9)  (Grant 15: 0.2 (
GYN	RIC5-9-D B-Mode with Advanced SRI Type 1 Uterus	16000 PG   100 Ca   110 Ca   1
GYN	3D VCI Omniview Uterus RIC5-9-D	
GYN	RIC5-9-D B-Mode with Advanced SRI Type 2 Uterus CINE	DE DA HED BECO 9 (pp. 1600)  100000  10000  10000  10000  10000  10000  10000  10000  10000  100000  100000  100000  100000  100000  100000  100000  100000  1000000
GYN	RIC5-9-D B-Mode with Advanced SRI Type 2 left ovary mass	DEMO  LT OVARY  MIQUE TIX 0.2 Green 5

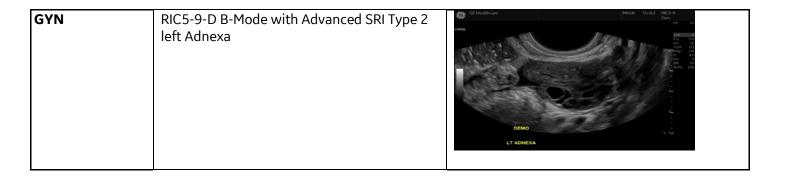

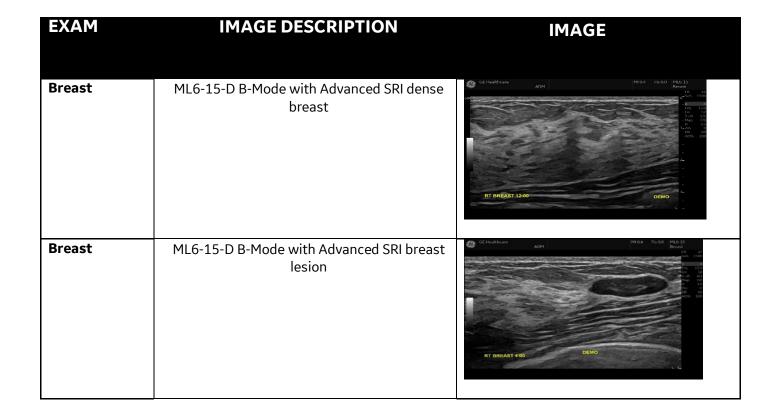

Breast	ML6-15-D B-Mode with Advanced SRI axillary lymph node	COMPANIAN ADDA THOU MIGHT SERVICE STATE OF THE STATE OF T
Breast	ML6-15-D Color Flow with Radiant <i>flow</i> axillary lymph node	Miles   Mile
Breast	ML6-15-D B-Mode with Advanced SRI breast lesion longitudinal view	ADM MG TR.00 MG 15 Bread
Breast	ML6-15-D B-Mode with Advanced SRI breast lesion transverse view	RT BREAST 5:00 SCMN PALPABLE AREA
Breast	ML6-15-D B-Mode with Advanced SRI breast lesion Dual view Radial and Anti-Radial	ADM MED TO NO. 15 Broad No. 15

Breast	L3-12-D B-Mode CINE breast lesion in dense tissue	LOGIQ
Breast	Breast lesion LOGIQView ML6-15-D	SAVE 0000000 19 1000 1
Breast	ML6-15-D B-Mode image breast lesion	SAVE  LI BREAST RETROAREOLAR RADIAL
Breast	ML6-15-D B-Mode with Advanced SRI breast lesion	PROA   The C1   PROA
Breast	ML6-15-D B-Mode with Advanced SRI breast lesion CINE	(650)  MIDA TROLE  FROM

Breast	ML6-15-D B-Mode dense breast tissue	
Breast	ML6-15-D B-Mode with Advanced SRI breast nipple view	GE Healthcare  ADM    HLU   10,00     HLU   20     Recent   20
Breast	ML6-15-D B-Mode breast lymph node view	
Breast	ML6-15-D Color Flow with Radiant <i>flow</i> in breast lesion	Of Each Test 27 Miles
Breast	ML6-15-D MVI with Radiantflow in breast lesion	SAVE LIT BREAST RETROAREGUAR RADIAL

Breast	ML6-15-D B-Mode with Advanced SRI breast lesion	REDREASITIONS  PORM  POR
Breast	ML6-15-D B-Mode with Advanced SRI Dual view of breast lesion in longitudinal and transverse views	ADD STATE OF THE PROOF OF THE P
Breast	ML6-15-D B-Mode with Advanced SRI breast nipple view	CONO BREAST NIPPLE LONG  DEMO  ADM  MI 0.4 16 0.2 PM 0.2 22 PM 0.2
Breast	ML6-15-D PDI in Dual view with Digital mammogram	LT BREAST 1:00 ANTI-RAD

EXAM	IMAGE DESCRIPTION	IMAGE
MSK	L3-12-D B-Mode with Advanced SRI CINE Shoulder abduction	LOGIQ  T 0  1  2  3  Image61  RIGHT SHOULDER - ABDUCTION
MSK	ML6-15-D B-Mode with Advanced SRI Shoulder Biceps tendon	GE Healthcare ADM MILA TR.0.5 Mich Gene PR A7
MSK	L3-12-D B-Mode with Advanced SRI Shoulder Subscapular view	VII.2   18.03   15.05   18.0
MSK	L3-12-D B-Mode with Advanced SRI Shoulder Long Head of Biceps rupture	CE thealthcare ADM   Mi 1.2 Th 0.2   13.2   13.2   13.0   13.2   13.0   13.2   13.0   13.2

MSK	ML6-15-D B-Mode Shoulder Subscapular view	MILA   IISUS   MILA   Stock   MILA
MSK	L3-12-D B-Mode with Advanced SRI Shoulder Supraspinatus view	GE Hediticare ADM   M13.2   In 0.3   G 3.2   Shadder   S
MSK	L3-12-D B-Mode with Advanced SRI shoulder Long Head of the Biceps	LEPT SHOULDER - LHB
MSK	L3-12-D B-Mode with Advanced SRI shoulder Supraspinatus view	CET Teacheur.  ACM  PS 12 - Do D. 18 02 - Section of Se
MSK	L3-12-D B-Mode with Advanced SRI shoulder Supraspinatus view	Of Houldcare  ADM  19.17 (b.0.1 1.5 EV  10.00

MSK	ML6-15-D B-Mode Shoulder Subscapularis view	Of Hostinger ACM 19-13 1
MSK	L3-12-D B-Mode Shoulder Supraspinatus view	M11.4   Its 01   S1.22
MSK	ML6-15-D B-Mode Shoulder Supraspinatus view	MOUNT SHOULDER - SUPRASPRATUS LONG
MSK	ML6-15-D B-Mode Shoulder Supraspinatus view	Of the fibrary April 1914 - 19163 PAGE 1915 Showing to the property of the pro
MSK	ML6-15-D B-Mode Shoulder Bicep view	(I thiuthours April 1914 - 1915 - 196 15 Mode con 1914 - 1915 - 1916 15 Mode con 1914 - 1916 1916 1916 1916 1916 1916 1916 19

MSK	L3-12-D B-Mode Shoulder Bursa	M1.2   18.03   15.32   18.03   15.32   18.03   15.32   18.03   15.32   18.03
MSK	L3-12-D B-Mode Shoulder Supraspinatus	Mile
MSK	ML6-15-D B-Mode Shoulder Subscapularis	MI 1.4   Th.05   MI.5   Sec. 15
MSK	ML6-15-D B-Mode with Advanced SRI CINE Shoulder Supraspinatus view	Image186
MSK	L3-12-D B-Mode CINE Shoulder Abduction	Losiq  2.  3.  Image61  RIGHT SHOULDER - ABDUCTION

MSK	ML6-15-D B-Mode Shoulder Supraspinatus	MS A Th 0.5 McG-15 McG-
MSK	L3-12-D B-Mode Shoulder Supraspinatus Anterior	MIL2   150.1   MARM   MIL2   MISOL
MSK	ML6-15-D B-Mode Shoulder Supraspinatus absent	CE Healthcare  ADM  MD 3.4 11800 Mts. 15 Countier  Fig. 18  Fig. 1
MSK	ML6-15-D B-Mode Shoulder Cuff	March   Marc
MSK	ML6-15-D B-Mode Shoulder Supraspinatus	Of Healthcare ADM No.14 Builds 296.03 [600.05]

MSK	L3-12-D B-Mode Shoulder Anterior Pouch	## 12 Th 02 L3-12    Stockholm   Fill   Stockholm
MSK	ML6-15-D B-Mode Shoulder Bursa	# 19.5 Mod 5
MSK	L6-24-D B-Mode with Virtual Convex Shoulder Supraspinatus	Mil 12   Its 03   10 04
MSK	L3-12-D B-Mode Acromio-Clavicular Joint	M12   ISU2   IS 22   Shoulder   Shoulder
MSK	ML6-15-D B-Mode Shoulder Supraspinatus	GE Healthcare  ADM  NS.1.4. Thirtis 246.03 (ed. common line) and the common line of the c

MSK	L6-24-D B-Mode Acromio-Clavicular Joint	GE Healthcare ADM M1.2 Ib dD 165-24 NRK Grin NRK
MSK	ML6-15-D B-Mode Acromio-Clavicular Joint	ROBHT SHOULDER - ACJ
MSK	ML6-15-D B-Mode Shoulder Biceps	ADM NO. 14. THESE MAGESTS MAGE
MSK	ML6-15-D PDI image Elbow Common Flexor Origin	MI
MSK	ML6-15-D B-Mode with Advanced SRI in Virtual Convex Elbow anterior joint	66 Healthcare  NS 10: The CR   MLG 15, MRC 15,

MSK	L6-24-D B-Mode with Advanced SRI Elbow Common Flexor Origin	OCS Healthcare  MI 1.2 Its 0.1 Lo 27  MSc Grap  1.0 2.0
MSK	ML6-15-D B-Mode Elbow Common Extensor Tendon	GE Healthuart Pri La 18:63 Pri
MSK	ML6-15-D B-Mode with Advanced SRI in Virtual Convex Elbow anterior joint image	PRISE TRICKS 3465 25 Medic Supplement of the Control of the Contro
MSK	ML6-15-D B-Mode Elbow Anterior Biceps	CEPT ELBOW ANT BICEPS  CEMO
MSK	ML6-15-D B-Mode Elbow Anterior Biceps	CEMO  LEFT ELBOW ANT SICEPS

MSK	ML6-15-D B-Mode CINE Elbow Anterior Biceps	LEFT ELBOW, ANT. BICEPS  DEMO  Image198  Fig. 47 (Fig. 2.0 Grid 3 S/A 2/3 Main 650 1/8 3 \$7m/\$Crisco Acrisco
MSK	L6-24-D B-Mode Elbow lateral ligament complex	M11.2   115.00   Mod Sup   17.00   Mod Sup   1
MSK	L6-24-D B-Mode Elbow Triceps insertion	Market   M
MSK	L6-24-D B-Mode Elbow Common Extensor Origin	M12   16 0.1   16 0.4   16 0.7   16 0
MSK	L6-24-D B-Mode Elbow Ulnar nerve	M1.2   In 0.1 (0.24   MSK Sup   MS

MSK	L6-24-D B-Mode Wrist Median nerve	CE Healthcare  Anne  Mil Ld  His Oblight Step  18 77  18 78  18 7
MSK	L6-24-D B-Mode Wrist Compartment 1	## ADM P13.2 18.00 D.6.4 MKK top 27 MKK top 28 MKK top
MSK	L6-24-D B-Mode Wrist Compartment 1	## 18.00 MK cip  ## 27  ## 27  ## 27  ## 27  ## 27  ## 27  ## 28  ## 27  ## 28  ## 27  ## 28
MSK	L6-24-D B-Mode wrist Flexor retinaculum	M112   H500   M55 Gp   H507
MSK	L6-24-D B-Mode wrist Compartment 3	© Eleatibrare ADM M01.2 IIs.00 ID. 46 IS.00 ID. 46 IS.00 ID. 46 IS.00 ID. 47 IS.00 ID. 47 IS.00 ID. 47 IS.00 ID. 47 IS.00 ID. 48 IS.00

MSK	L6-24-D B-Mode Wrist Median nerve	CE Healthcare  A7th    M1.2   10.00   10.00     M2   M3   M3     M3   M4   M3     M4   M3   M3     M5   M4   M3     M5   M5   M3     M6   M6   M3     M6   M6   M6     M7   M6   M6     M8   M8     M8   M8     M8   M8     M8   M8
MSK	L6-24-D B-Mode Wrist Compartment 1	CE Healthcare  APM  MILC 16 00 10-20 Meck Sup 19 79
MSK	L6-24-D B-Mode Wrist Compartment 1	01.2   15:00   10.4   NKK tip   NK
MSK	L6-24-D Color Flow with Radiant <i>flow</i> Wrist Compartment 1	MILZ   IS 0.2   Co.40   MRK (rip   11   13   13   14   14   14   14   14
MSK	L6-24-D B-Mode Wrist Ulnar nerve	Cel traditionre ADM   M12   15 00   10 - 25 (sup.   15

MSK	L6-24-D B-Mode Wrist Flexor Carpi Radialis	Oct healthcare ADM M1.2 11s 0.0 10s 64 Med Crips 11s 7 Med Cri
MSK	L6-24-D B-Mode Wrist Flexor Digitorum superficialis	Cet healthcare ADM MRX rip 7 MRX rip
MSK	L6-24-D B-Mode Wrist Ulnar nerve	CRED SE Healthcare  ADM    MI12   Issue   Log   Cred   Cre
MSK	ML6-15-D B-Mode with Advanced SRI Wrist Volar Flexor Retinaculum	Cot healthcare  Anm    Hi Li   Its 02   Risk Sup     Hi Li     Hi Li   Its 02   Risk Sup     Hi Li   Its 02   Risk S
MSK	L6-24-D B-Mode Wrist Compartment 2	GE fleathcare ADM M1.2 IB 00 10-25 RCK Scip.  CEC.51  CEC.52  CEC.53  CEC.53  CEC.54  CEC.55

MSK	L6-24-D B-Mode Wrist Ulnar-Carpal joint	Ce Freditivarie ADM PI 1.2 II S 00 Us of MOS Grip 10 Us of MOS Gri
MSK	L6-24-D B-Mode Wrist Volar Median nerve	M1.2   16.00   16.24   16.00   16.24   16.00   16.24   16.00   16.24   16.00   16.24   16.00   16.24   16.00   16.24   16.00   16.24   16.00   16.24
MSK	L6-24-D B-Mode Wrist Compartment 4	OR Healthcare
MSK	L6-24-D B-Mode Wrist Volar Median nerve	MI 12
MSK	L6-24-D B-Mode Wrist Compartment 3-4	On the Healthcare  APM   15 UP   15 UP

MSK	L6-24-D B-Mode Wrist Compartment 3-4	MI 1.2   18 000   10 - 45
MSK	L6-24-D B-Mode with Advanced SRI Wrist Compartment 4-5	M122   15:00   10:24   10:00   10:24   10:00   10:24   10:00   10:24   10:00   10:24
MSK	L6-24-D B-Mode Wrist Compartment 2	CE Healthcare  ATM  MRX on  MRX on  MRX on  ATM  MRX on  ATM  ATM  ATM  ATM  ATM  ATM  ATM  AT
MSK	L6-24-D B-Mode Wrist Flexor Carpi Radialis	© Ethellicare  AFM  M1.4 18:00 80 60 pp.  M6.5 Cp.  1.8 75 pp.  1.8 75 pp.  1.9 1.1 pp.  1.0 pp.  1.0 pp.  1.1 pp.  1.1 pp.  1.1 pp.  1.2 pp.  1.3 pp.  1.4 pp.  1.4 pp.  1.5 pp.  1.5 pp.  1.6
MSK	L6-24-D B-Mode CINE Wrist Compartment 1	Door 0.5

MSK	L6-24-D B-Mode with Advanced SRI CINE Wrist MCPJ 3 <sup>rd</sup> Flexor	ILOGIQ  OS  OS  ILOGIQ  MCPJ DYNAMIC DEMO  Image06  LEFT HAND - 3RD FLEXOR  FR. St. CFL XX PYGZA O GMO SIA Z/Z MISE BIO ÚR. S Pm/RURGS ACHS100  ILOGIQ  TO ST.
MSK	ML6-15-D B-Mode Umbilicus Dual view with and without patient strain	TO COMPRISON (MELS) 1835 PASS CONTROL OF THE STRAIN  ROLL UNBILLIOUS LONG
MSK	ML6-15-D B-Mode Umbilicus	OR Healthcare  APM  MILS INSUS MILS S  MICK Con 1  1 1 1 1 1 1 1 1 1 1 1 1 1 1 1 1 1 1
MSK	ML6-15-D B-Mode with Advanced SRI CINE with CTO active Inguinal Canal	Image72  DEMO  A grein ing canal
MSK	ML6-15-D B-Mode Umbilicus Dual view with and without probe compression	PE3 Ty35 MECCON  PE3 Ty35 MECCON  RECOMPRESS  COMPRESS

MSK	ML6-15-D B-Mode with Advanced SRI CINE Inguinal Canal	Logiq
MSK	ML6-15-D B-Mode using Virtual Convex Groin image	GE Househoure  NOS - Book 265-01  HER SEC - SEC
MSK	ML6-15-D B-Mode Groin image	MO 1.8T OROM - TRANS SUP TO NY
MSK	ML6-15-D B-Mode Groin image	MI 14
MSK	ML6-15-D MVI with Radiant <i>flow</i> CINE Groin image	ROI - RT GROIN - TRANS  DEMO Imaging TO IMF  IN The Frois o Greece 0.3.3 Acostoo MVI To PRIVATO SALICE PREDATAWES TO PROSTO

MSK	ML6-15-D MVI with Radiant <i>flow</i> Groin image	ROI-RT GRON-TRANS  DEMO  IMAGES JO INF  IMAGES GROSS DAS ACRESOD MAY 9-00 SCALD SPIRALD PRICATE WITH A 2 MONTHS OF THE PRICA
MSK	ML6-15-D MVI with Radiant flow Groin image	Of Healthcare  MI 12 Th 07 Mile 19  FOX Com  TO THE
MSK	L6-24-D B-Mode with Virtual Convex Groin image	M0 12   Ib 01   10 of McK Gup   10 of McK Gu
MSK	L6-24-D Color Flow with Radiant <i>flow</i> Groin image	CE Healthcare   MI 1.2   IB 0.0   IG 60   IB 0.0   IG 60   IB 0.0   IB 0.0
MSK	L6-24-D MVI with Radiantflow Groin image	LOGIQ  TO.0  O.5  1.5  RT GROIN TRANS

MSK	L3-12-D B-Mode with Advanced SRI in Virtual Convex Hip Gluteus Minimus	OE Houthcare  MI 12 Th.01 L3-12  189  197  197  198  198  198  198  198
MSK	L3-12-D B-Mode with Advanced SRI in Virtual Convex Hip Anterior joint	OEMO    MI 12   Th 02   53 25     MOS Con   MOS Con   MOS Con     MOS Con   MOS
MSK	L3-12-D B-Mode with Advanced SRI in Virtual Convex Hip Gluteus Minimus insert	M 1 2   15 0 3   S 3   E
MSK	L3-12-D B-Mode with Advanced SRI in Virtual Convex Hip Gluteus Medius	OC Houthbarre  MS 12 Th.01 K3 22    MS 12 Th.02 K3 22    MS 12 Th.03 K3
MSK	L3-12-D B-Mode with Advanced SRI in Virtual Convex Hip Trochanter Bursa	OE fleathcare  ADM  1000

MSK	L3-12-D B-Mode with Advanced SRI in Virtual Convex Hip Trochanter Bursa	CE Healthcare  MI 12 IIs 02 L3 12 HB 2 HB
MSK	L3-12-D B-Mode Hip Gluteus Medius insert	# 1000
MSK	ML6-15-D B-Mode with Advanced SRI Hip Gluteus Medius	Ce Healthcare  MI 1.1 IIs 00 MLC 15 MKK for 16 MKK for
MSK	ML6-15-D B-Mode with Advanced SRI Hip Lateral Gluteus Medius	DEMO  LEFT HIP-OLUT MED LAT LAGET TRANS
MSK	L3-12-D B-Mode Hip Gluteus Medius Insert	© Cé Hedifficaire   PI 1.2   115.02   63.32   Med. Cen   14   1000   100   100   1000   100   100   1000   100   100   1000   100   100   1000   100   100   1000   100   100   1000   100

MSK	L3-12-D B-Mode with Advanced SRI in Virtual Convex Hip Gluteus Medius Posterior	OE Heathers  M122 TI 0.1 (3.12  IBIP  1089  FR 1  FR 1
MSK	ML6-15-D B-Mode CINE Shoulder Subdeltoid Bursa	Image136 LEFT SD BURSA
MSK	L3-12-D B-Mode Posterior Labrum	## 04 Healthcare ADM   M1.2   Hs 9.1   4.3 ½   Hs 9.1   H
MSK	L3-12-D B-Mode with Advanced SRI in Virtual Convex Hip Anterior Joint	Of Houthhare  ADM    Hi 1.2   Its 03   Lts 12   Mod Got
MSK	ML6-15-D B-Mode Hip Gluteus Medius Insert	Oct

MSK	L3-12-D B-Mode with Advanced SRI in Virtual Convex Hip Anterior Joint	W   14   15   94   53   24   15   95   15   95   15   95   15   95   15   95   15   95   15   95   15   95   15   95   15   95   9
MSK	L3-12-D B-Mode with CTO in Virtual Convex Hip Anterior Joint	Mi 12   Th 03   3.12   1505
MSK	L3-12-D B-Mode Hip Gluteus Minimus Insert	M Lz   Is 01   S 12
MSK	L3-12-D B-Mode Hip Anterior joint with Advanced SRI in Virtual Convex	Of the attribute    MI 12   Th 03   L1 22   MOX Cent   MOX Cent
MSK	L3-12-D B-Mode Hip Anterior joint with Advanced SRI in Virtual Convex	Ut Health-aire  M1.2 Bit 3 12  M00 Cook  100000  10000  10000  10000  10000  10000  10000  10000  10000  100000  10000  10000  10000  10000  10000  10000  10000  10000  100000  10000  10000  10000  10000  10000  10000  10000  10000  100000  10000  10000  10000  10000  10000  10000  10000  10000  100000  10000  10000  10000  10000  10000  10000  10000  10000  100000  10000  10000  10000  10000  10000  10000  10000  10000  100000  10000  10000  10000  10000  10000  10000  10000  10000  100000  100000  100000  100000  100000  100000  100000  100000  1000000

MSK	L3-12-D B-Mode Hip lateral Gluteus Minimus Insert	M112   Hs 02   MS 32   MS 66
MSK	L3-12-D B-Mode Hip with Advanced SRI lateral Gluteus Medius Insert	GE Healthcare  ADM  M1.2 To.0.3 U.S.12  Fig. 10.4  Fig.
MSK	ML6-15-D B-Mode Hip	MS IA. TREET MAD 15: HEAD OF THE PART AND TH
MSK	ML6-15-D B-Mode Hip Anterior with Advanced SRI	## 15 A 18-07 HM-5-15    MM-5-15 HM-6-15 HM-6-
MSK	ML6-15-D B-Mode Hip	GE Heathware  19 5.4 - This EV Mid-15  1900 This EV

MSK	ML6-15-D B-Mode Hip Gluteus Medius Lateral	OEMO  LET INP. GUT MED LATLACET LONG
MSK	L3-12-D B-Mode in Virtual Convex with Advanced SRI Hip	Contentions    10   12   10   10   10   10   10   10
MSK	ML6-15-D B-Mode in Virtual Convex Hip Anterior Joint	NO 10 THORN ANT JT
MSK	L3-12-D B-Mode in Virtual Convex with CTO Hip Anterior Joint	## 1912 Th 63 14 07 HEX Gas
MSK	ML6-15-D B-Mode with Advanced SRI Knee Quadriceps Tendon	MSTA THIS MAY SEE AND TENDON

MSK	ML6-15-D B-Mode with CTO active Leg Medial Gastrocnemius	CE Healthcare  MI L/I IS US MIO 35  MICROST  OF THE TABLE TO THE TABLE
MSK	ML6-15-D B-Mode LOGIQ View Leg Medial Gastrocnemius	MILE PLAN MODELLE  WITH PLAN MOD
MSK	ML6-15-D B-Mode with CTO active in Virtual Convex Knee Popliteal Fossa	MILD 15-005
MSK	ML6-15-D B-Mode in Virtual Convex with CTO active Leg Medial Gastrocnemius	RIGHT CALF MED GAST  RIGHT CALF MED GAST  RIGHT CALF MED GAST
MSK	ML6-15-D B-Mode with Advanced SRI Achilles insert	LEFT ACRESS NO.

MSK	L6-24-D B-Mode Ankle Calcaneofibular ligament	GC Healthcare  HE 12
MSK	ML6-15-D B-Mode with Advanced SRI Knee MCL	ME TA TRIES MEST OF ME
MSK	L6-24-D B-Mode Ankle Anterior Inferior Tibio-Fibular Ligament	CE Healthcare  Mil 12 Is 02 to 04  Is to 05  I
MSK	L6-24-D B-Mode Ankle Medial Tibial	MI   L   Is 0.1   10 c/c   Next cap   1   10   10   10   10   10   10   10
MSK	L6-24-D B-Mode Ankle Anterior Tibio-Fibular Ligament	MI 1.2 IS 01 10-64 MI 1.5 IS 01 10-64 MI 1.5 IS 01 10-64 MI 1.5 IS 01 IS 01 MI 1.5 IS 01 IS 01 MI 1.5 IS 01 M

MSK	L6-24-D B-Mode in Virtual Convex Ankle Extensor Digitorum Longus	M112   15:00   10:04   15:00   10:04   15:00   10:04   15:00
MSK	L6-24-D B-Mode Ankle Peroneus Brevis Tendon	Mode 12 (No.04 to All Section 12 (No.04 to All
MSK	L6-24-D B-Mode Ankle Anterior Inferior Tibiofibular Ligament	M12   18 01   10 05
MSK	L6-24-D B-Mode Ankle Deltoid Ligament Complex Anterior	CEMO  RIGHT ANKLE - DELTOID LIG COMPLEX  ANT
MSK	L6-24-D B-Mode Ankle Deltoid Ligament Complex Mid	CE Heidhcare  MILZ III 0.2 L0 29  ROCKION  I SHE  SHE  SHE  SHE  SHE  SHE  SHE  SHE

MSK	L6-24-D B-Mode Ankle Calcaneofibular Ligament	## 12 18:00 to 46   Fold of the control of the cont
MSK	ML6-15-D Ankle B-Mode Extensor Digitorum Longus	GEMO  RIGHT ANKLE - ECC.  PR (A TRIGS MAC 15)
MSK	L6-24-D Ankle B-Mode Flexor Hallucis Longus	CE Healthcare ADM 10.00 (0.04 m) 10.
MSK	ML6-15-D Ankle B-Mode Achilles Insertion	MEA IS US MICK SID MI
MSK	ML6-15-D Ankle B-Mode Achilles Insertion Medial	#81.4 Hists PR0.30

MSK	L6-24-D Ankle B-Mode Lateral Peroneal Longus/Peroneal Brevis	RIGHT ANKLE LAT PLIPB  PIL 2 IIs 00 ID. 64 INCC Grip  TO III  RIGHT ANKLE LAT PLIPB  DEMO
MSK	ML6-15-D Ankle B-Mode Achilles Insertion	LEFT ACRILLES NO.
MSK	L6-24-D Ankle B-Mode Lateral Peroneal Longus/Peroneal Brevis	© 18:00 to 24    Mile   18:00 to 24   Mile   18:00
MSK	L3-12-D Ankle B-Mode Achilles Longitudinal	## 15 C 15 Ud L5 12  WE TO 15 Ud
MSK	L3-12-D Ankle B-Mode Achilles Longitudinal	#5.12 10.01 11.07 PEX.COM #5.12 10.01 PE

MSK	L6-24-D Ankle B-Mode Posterior Tibial Nerve	M12.2 16.03 10.49  M12.2 16.03 1
MSK	ML6-15-D Foot B-Mode Metatarsal Phalangeal Joint	MI 1/2
MSK	ML6-15-D Foot B-Mode Metatarsal Phalangeal Joint	MO THE THE PARTY AND THE PARTY
MSK	ML6-15-D Foot B-Mode Metatarsal Phalangeal Joint	SET FOOT - MERU SKID PP
MSK	ML6-15-D Dorsal Foot with Color Doppler	PELI DAM HELD POLY IN THE PERIOD OF THE PERI

MSK	ML6-15-D Dorsal Foot lesion with MVI	MEAN TO ASSAULT ON TO LONG DEMO
MSK	ML6-15-D Dorsal Foot lesion B-Mode	#5.14 - 15 0.5 P4.0-15 P40.15
MSK	Photo Assistant heel	
MSK	ML6-15-D Dorsal Foot B-Mode	#1 A TID IS NOT IN THE STATE OF
MSK	ML6-15-D Dorsal Foot B-Mode	Of Fredholds  PERA TRUST MAD TO  PERA TRUST MAD TRUST MAD TRUST MAD TO  PERA TRUST MAD TRUST

MSK	L3-12-D Foot B-Mode Plantar Fascia	GK Headhouse  MS 1.2 Th 62.7 IS 52.7 I
MSK	ML6-15-D Foot B-Mode Metatarsal Phalangeal Joint	SET FOOT-MIRJ 1  DEMO  CONSAUL  MES ST  MES ST
MSK	ML6-15-D Foot B-Mode Metatarsal Phalangeal Joint	GET FOOT - MTPJ 1ST COMO
MSK	L6-24-D Ankle B-Mode Brevis Tendon	Pel 1.2   His 01   Mo. 64
MSK	L6-24-D Elbow Lateral Common Extensor Origin	LEFT ELBOW LAT CEO

MSK	ML6-15-D Dorsal Foot B-Mode	Of Feathers  19 1A 10:03 Mod 19  19 10  19 1
MSK	L6-24-D Cheek B-Mode cine Lateral to lip	LOGIQ  0.5  10.  Image78  RT CHEEK/ LAT TO LIP TS S-I
MSK	L6-24-D Cheek with MVI right and left comparison	CE Pediture  NIL 1892 SQR Gg  SQR Gg  1000  1000  1000  FOR COMPARE  LT CHEEN LAT TO LIP  NIL 1892 SQR Gg  1000  1
MSK	L6-24-D Cheek B-Mode Lateral to lip	OE healthcare M11.2 18:00 10:05  1000  100

EXAM	IMAGE DESCRIPTION	IMAGE
Small Parts	Neck B-Mode with Advanced SRI Anterior Triangle ML6-15-D	MED 118 (100 MED 15 Thyrrid   100 MED 15 Thyrrid
Small Parts	Neck Color Flow with Radiant <i>flow</i> Anterior Triangle ML6-15-D	CE Healthcare ADM MILES TINDO
Small Parts	Neck Color Flow cine with Radiant <i>flow</i> in Lymph node L2-9-D	Image09 DEMO NECK
Small Parts	Neck MVI cine capture with Radiant <i>flow</i> in Lymph node L8-18i-D	Image10 DEMO

Small Parts	Neck MVI cine with Radiant <i>flow</i> in Lymph node L8-18i-D	Image10 DEMO
Small Parts	Thyroid B-Mode in Virtual Convex using Advanced SRI L3-12-D	OE Healthcare  ADM    M1.1.2   His 9.2   M.3.2   Hyperid   Figure   Figure
Small Parts	Thyroid B-Mode in Virtual Convex using Advanced SRI ML6-15-D	MILL   Th 03   MILL   Th 03   MILL   Th 03   MILL   Th 03   MILL   Th 04   T
Small Parts	Thyroid B-Mode using Advanced SRI L3-12-D	GE Healthcure  ADM    MEL2 Th 0.2 15 k2 Th years   15 th y
Small Parts	Thyroid B-Mode using Advanced SRI ML6-15-D	CC Healthcure  MEA Th.00 PLG-15 [Thyood In a second of the

Small Parts	Thyroid Isthmus B-Mode using Advanced SRI ML6-15-D	MILA  11k00   MID 15
Small Parts	L6-24-D Thyroid B-Mode in Virtual Convex using Advanced SRI	M1.2   Hs.0.5   Lo.24   Topped   Topp
Small Parts	Thyroid B-Mode using Advanced SRI L3-12-D	MI 1.2 To 0.1 13.32   The proof   The pr
Small Parts	Thyroid B-Mode using Advanced SRI L3-12-D	M12   18.02   LS 32   Typeld
Small Parts	Thyroid B-Mode using Advanced SRI L3-12-D	65 Northware  M1.2 Th.0.1 (3.32   Hypox)  1 Fig. 1.6  1 Fig. 1.6

Small Parts	Thyroid B-Mode in Virtual Convex using Advanced SRI L3-12-D	GC Healthcare  M12 Th.01 L332 [Typed] 11 10 10 10 10 10 10 10 10 10 10 10 10 1
Small Parts	Thyroid nodule Color Flow with Radiant <i>flow</i> CINE ML6-15-D	Image24
Small Parts	Thyroid nodule MVI with Radiant <i>flow</i> ML6-15-D	GR Healthrare  PS 3.4 Is 0.6 Met-15 Thyrid  IR 41  Fig. 13-57  Fig
Small Parts	Thyroid nodule MVI with Radiant <i>flow</i> CINE ML6-15-D	Image23
Small Parts	Thyroid nodule MVI with Radiant <i>flow</i> ML6-15-D	GC Healthcare  ME A Th-0.0 MLG-15 Ryend  Fig. 41  Fig. 41  Fig. 50  Fig. 50

Small Parts	Thyroid nodule MVI with Radiant <i>flow</i> CINE ML6-15-D	MILA Th.06 MG-15 Tilyanid  ### 41  ###
Small Parts	Thyroid nodule B-Flow with Advanced SRI CINE ML6-15-D	LOGIQ 07
Small Parts	Thyroid nodule 2-D Shear Wave dual view with Quality Indicator ML6-15-D	RIGHT TRAIS THYROD
Small Parts	Thyroid nodule 2-D Shear Wave dual view with Quality Indicator ML6-15-D	AM N14 The M15
Small Parts	Scrotal B-Mode ML6-15-D	RIGHT TESTIS TRANS SUP TO INF

Small Parts	Scrotal B-Mode CINE L3-12-D	LOGIQ F 0
Small Parts	Scrotal B-Mode using Advanced SRI L3-12-D	OC Presidence  ADM  1012 Tis O2 (15.32)  Fill 1.5 (2.5)  Fill
Small Parts	Scrotal B-Mode ML6-15-D	CC Peckhows  ACM  M8 1.4 Th 05 Ptc.15  School 20  Fig. 144  Fig. 144  Fig. 145  Fig. 1
Small Parts	CINE image Scrotal with MVI and Radiantflow L3-12-D	Logiq
Small Parts	CINE image Scrotal with MVI and Radiant <i>flow</i> L3-12-D	LOGIQ 1-1-1-1-1-1-1-1-1-1-1-1-1-1-1-1-1-1-1-

Small Parts	Scrotal B-Mode CINE using Advanced SRI L3-12-D	LOGIQ  T 07  1-  2  2  2  3  Image06
Small Parts	Scrotal MVI CINE using Radiant <i>flow</i> L3-12-D	LOGIQ
Small Parts	Scrotal B-Mode ML6-15-D	## ACM   MI LA Th. 0.5   MILES   Sendal   Formation
Small Parts	Scrotal B-Mode using Advanced SRI ML6-15-D	MS1.4 Th.05 PRIS-18 SOCIAL TO LATERAL  MS1.4 Th.05 PRIS-18 SOCIAL TO LATERAL  MS1.4 Th.05 PRIS-18 SOCIAL TO LATERAL
Small Parts	Scrotal B-Mode using Advanced SRI ML6-15-D	OC Horibrare  MILA Th.OA PEG-15 Sendul  Sendul  Th.OA PEG-15 Sendul  Th.

EXAM	IMAGE DESCRIPTION	IMAGE
Pediatric	Neonatal Brain B-Mode using CTO and Advanced SRI C3-10-D	GE Healthcure  ADM   ME 1.1 Th 0.7 CS 10   Root local   Fig. 2   Root local   Fig. 3   Root local   Fig. 4   R
Pediatric	Neonatal Brain B-Mode using Advanced SRI C3-10-D	M1.2   Is 07 (c.s. 1)   Household
Pediatric	Neonatal Brain B-Mode using CTO and Advanced SRI C3-10-D	
Pediatric	Neonatal Brain using Advanced SRI C3-10-D	Segittal Right  Segittal Right  Losso  PH 12 Ib 67 C 31 Ib No. Gallard  His Art  Figure 4  Con 45  Con

Pediatric	Neonatal Brain B-Mode using CTO and Advanced SRI C3-10-D	M3.1   15.07   C3.10   Non-stead   Non-s
Pediatric	Neonatal Brain B-Mode using CTO and Advanced SRI C3-10-D	SAGITAL RIGHT  SAGITA
Pediatric	Neonatal Brain B-Flow using Advanced SRI CINE C2-9-D	t Lodiq 0 0 0 0 0 0 0 0 0 0 0 0 0 0 0 0 0 0 0
Pediatric	Pediatric appendix B-Mode using Advanced SRI and Virtual Convex L2-9-D	Of Heathcare   M1.4 Th. 0.3 12-2 Product   Fill   Section   Fill   Section
Pediatric	Pediatric appendix B-Mode using Advanced SRI and Virtual Convex L2-9-D	16   14   Th 0.3   220   Red And   16   14   Th 0.3   220   Red And   16   16   16   16   16   16   16   1

Pediatric	Pediatric appendix B-Mode using Advanced SRI and Virtual Convex L2-9-D	Ob. Healthcare
Pediatric	Pediatric appendix with Color Flow and Virtual Convex L2-9-D	APP  APP  APP  APP  APP  APP  APP  APP
Pediatric	Pediatric Kidney B-Mode using CTO and Advanced SRI C2-9-D	No. 10   15   15   15   15   15   15   15
Pediatric	Pediatric Kidney B-Mode with Advanced SRI C2-9-D	65 Noahhore ADM M10 Th 07 C2-9 Fold Th 15 Th 17 C2-9 Fold Th 15 Fo
Pediatric	Pediatric Kidney Dual view B-Mode and PDI with Radiant <i>flow</i> CINE C2-9-D	Image 35

Pediatric	Neonatal Kidney B-Mode with Advanced SRI C3-10-D	CE Healthcare  Rt Kidney Long (Isso)  CE Tealthcare  Rt Kidney Long (Isso)  DEMO
Pediatric	Neonatal Kidney B-Mode with Advanced SRI C3-10-D	Price   Pric
Pediatric	Pediatric B-Mode Liver-Kidney interface using Advanced SRI C2-9-D	MOSE   The LOCAL
Pediatric	Pediatric B-Mode Liver and IVC using Advanced SRI C2-9-D	OE Healthcare  MI1.0 IB.1.2 C.2.2 Abdrance  11 An  10009  NC  10009  NC  DEMO
Pediatric	Pediatric B-Mode Aorta using CTO and Advanced SRI C2-9-D	CE Healthcare  M1.2 Ibs 07 C2.9  Pad abd  Hil

Pediatric	Pediatric Kidney with PDI in Renal vein and artery C2-9-D	TRANS RT KIONEY  TRANS
Pediatric	Pediatric Kidney with Advanced SRI C2-9-D	M120   16.06   C.25   Abdritatal
Pediatric	Pediatric Kidney Color Flow with Radiant <i>flow</i> C2-9-D	Collections    Mile   Is Sub   Collection
Pediatric	Pediatric Kidney B-Mode with Advanced SRI CINE C2-9-D	Image 39
Pediatric	Pediatric Kidney Color Flow with Radiant <i>flow</i> CINE C2-9-D	100 Cm   100

Pediatric	Pediatric Bladder in side by side view with CTO and Advanced SRI C2-9-D	Graduati State Color
Pediatric	Pediatric liver B-Mode with Advanced SRI C2-9-D	Obt healthcare
Pediatric	Pediatric liver B-Mode with Advanced SRI CINE C2-9-D	LOGIQ
Pediatric	Pediatric liver B-Mode with Advanced SRI CINE C2-9-D	Image49  Ima
Pediatric	Pediatric liver B-Mode with Advanced SRI C2-9-D	If the treatment of the

Pediatric	Pediatric liver Color Flow with Radiant <i>flow</i> and Doppler of Portal Vein C2-9-D	OSC Healthcare  MIGO 18 GD C2 9  Abdomes  Aldomes  Aldome
Pediatric	Pediatric liver Color Flow with Radiant <i>flow</i> and Doppler of Hepatic Artery C2-9-D	## CA ** Third ** Thi
Pediatric	Pediatric liver Color Flow with Radiantflow in Hepatic Artery C2-9-D	## 12
Pediatric	Pediatric liver B-Flow with Advanced SRI CINE C2-9-D	LOGIQ  OT  A  Image 38
Pediatric	Pediatric Spleen B-Mode with Advanced SRI C1-6-D	Of treathcome  SEED TO GE CLED PORT AND CLED CLED

Pediatric	Left flank B-Mode CINE with Advanced SRI C1-6-D	LOGIQ  Control of the state of
Pediatric	Bowel B-Mode CINE L2-9-D	Image60
Pediatric	Pediatric Hip B-Mode CINE with Advanced SRI L3-12-D	1 OT 2 2 2 2 3 3 4 4 4 4 4 4 4 4 4 4 4 4 4 4
Pediatric	Pediatric Hip B-Mode CINE with Advanced SRI L3-12-D	Logio
Pediatric	Pediatric Testicle B-Mode with Virtual Convex using Advanced SRI L6-24-D	M1.2 1h 0.1 (Lo 24)    Correct   H

Pediatric	Pediatric Testicle B-Mode with Virtual Convex using Advanced SRI L6-24-D	Ce Healthcarle Anni M1.2 Is 0.1 to 0. Commit
Pediatric	Pediatric Penis B-Mode with Virtual Convex using Advanced SRI L6-24-D	CET   In OLZ   Unit 27   In OL
Pediatric	Pediatric Testicle B-Mode L3-12-D	GC Healthcare  ACM  10009
Pediatric	Pediatric Testicle B-Mode with Advanced SRI L3-12-D	CC Healthcart  A004  1000  100

EXAM	IMAGE DESCRIPTION	IMAGE
Cardiac	Sub-costal 4 Chamber view B-Mode with CTO and Advanced SRI CINE using ECG and Respirometer M5Sc-D	Image83  Image84  Ima
Cardiac	Parasternal Long Axis B-Mode with Advanced SRI CINE M5Sc-D	Image84  IFIG Fresh3 Gn64 \$1-/A-3/2 Mees//3 013% JRo (\$653 A096100)
Cardiac	Parasternal Long Axis B-Mode with Advanced SRI Zoom CINE M5Sc-D	10. 10. 10. 10. 10. 10. 10. 10. 10. 10.
Cardiac	Parasternal Long Axis Color Flow CINE M5Sc-D	Image86

Cardiac	Parasternal Long Axis Color Flow in Mitral Valve CINE M5Sc-D	Image86  Image86  Image86  Image86
Cardiac	Parasternal Long Axis Color Flow in Mitral Valve Zoom CINE M5Sc-D	Image87  Image87  Image87
Cardiac	Parasternal Long Axis B-Mode with Advanced SRI CINE M5Sc-D	Lodio
Cardiac	Parasternal Long Axis B-Mode with Advanced SRI and CTO CINE M5Sc-D	Image37  Find! of the Front is Gross 5-1/Ac3/2 Mage//3 D130 J.Rio (Rios Activatio)
Cardiac	Parasternal Long Axis with Advanced SRI M- Mode of Mitral Valve M5Sc-D	## 10 Th 0.2 Miles   M

Cardiac	Short Axis view of Aortic Valve B-Mode with Advanced SRI CINE M5Sc-D	10.  10.  11.  11.  11.  11.  11.  11.
Cardiac	Apical 4 Chamber view with Color Flow CINE of Mitral Valve M5Sc-D	Image 92
Cardiac	Parasternal Color Flow in Mitral Valve CINE M5Sc-D	10. 15. 15. 15. 15. 15. 15. 15. 15. 15. 15
Cardiac	Parasternal Color Flow and CW Doppler in Mitral Valve M5Sc-D	Military The 1.1 Military Add to the control of the
Cardiac	Apical 4 Chamber view B-Mode with Advanced SRI and CTO CINE M5Sc-D	Image 93  IF RM 1 Fig. 1.3 Gr.56 S. IA-3/2 Map J/3 D.1 79 ZPO (\$16.3 ACM-100)

Cardiac	Parasternal Long Axis M-Mode of Aortic Valve M5Sc-D	CE Healthrane  ME10 Th 02 Mole Adult 1  2000  10 10 10 10 10 10 10 10 10 10 10 10 10 1
Cardiac	Apical 4 Chamber view TVI and TVD of Mitral Valve M5Sc-D	CE Providence (1997)  (1997)
Cardiac	Apical 4 Chamber view B-Mode with Advanced SRI and CTO CINE M5Sc-D	Image96  Line Control of the State Massirs on State (State Control of the State Control of th
Cardiac	Apical 4 Chamber view TVI CINE M5Sc-D	17 17 18 18 18 18 18 18 18 18 18 18 18 18 18
Cardiac	Apical 4 Chamber view TVI and TVD of Mitral Valve M5Sc-D	Del 10 - To 14 - Model 1 - V

Cardiac	Apical 4 Chamber with Color Flow in Mitral Valve displaying ECG and Respirometer CINE M5Sc-D	64  64  10  10  11  11  11  11  11  11  11  1
Cardiac	Parasternal Short Axis view B-Mode with Advanced SRI CINE M5Sc-D	Image 103
Cardiac	Apical 4 Chamber Color Flow in Mitral Valve CINE view M5Sc-D	Image 100
Cardiac	Apical 4 Chamber view TVI and TVD of Mitral Valve M5Sc-D	## 15   Market   Mark
Cardiac	Parasternal Long Axis view M-Mode of Aortic Valve with CTO M5Sc-D	60 Healthcare  M1.5 1b 0.4 Mess. Adult 1  F 97 H 7  CH 6 C 7  CH 6 C 7  CH 7

Cardiac	Apical 4 Chamber view TVI CINE M5Sc-D	Image 99  Image
Cardiac	Parasternal Long Axis view with Advanced SRI and CTO CINE M5Sc-D	Image98  Image98  Image98  If the Front's Govern Science Scien
Cardiac	Apical 4 Chamber TVI and TVD of Mitral Valve M5Sc-D	## 1.0 To 1.8 And 5
Cardiac	Parasternal Short Axis view B-Mode with Advanced SRI and CTO CINE M5Sc-D	Image105  Image1
Cardiac	Apical 4 Chamber view TVI and TVD of Mitral Valve M5Sc-D	## 10 Th 18 Miles  Addr. 1:  ## 10 Th 18 Mile

Cardiac	Apical 4 Chamber B-Mode with Advanced SRI and CTO CINE M5Sc-D	10- 10- 10- 10- 10- 10- 10- 10- 10- 10-
Cardiac	Apical 4 Chamber view TVI and TVD Tricuspid Valve M5Sc-D	17 Add 1 - Add
Cardiac	Apical 4 Chamber view TVI CINE M5Sc-D	Image41  Lister of the Free AS GRSS DISO AOMIOD TVI. Place of the Lister
Cardiac	Apical view M-Mode Right Ventricle M5Sc-D	ME13. No.23. More Adults of the control of the cont
Cardiac	Parasternal Long Axis view Color Flow in Mitral and Aortic valves M5Sc-D	Image86  Ima

Cardiac	Apical 4 Chamber view TVI and TVD Mitral Valve M5Sc-D	Main
Cardiac	Apical 4 Chamber Color Flow CINE of Tricuspid Valve M5Sc-D	Image 113
Cardiac	Parasternal Color Doppler Tricuspid Valve M5Sc-D	Image109 Ima
Cardiac	Apical 4 Chamber view Color Flow and CW Doppler in Mitral Valve M5Sc-D	## 15.2 Th 0.3 Mide:  ### 15.2 Th 0.3 Mide:
Cardiac	Apical 4 Chamber view Color Flow and Pulsed Wave Doppler in Mitral Valve M5Sc-D	MENN TO US More Add 1 1 1 1 1 1 1 1 1 1 1 1 1 1 1 1 1 1

Cardiac	Sub-costal view IVC B-Mode with Advanced SRI and CTO CINE M5Sc-D	Image 108
Cardiac	Apical 4 Chamber view B-Mode with Advanced SRI and CTO CINE M5Sc-D	Image119  L13-  Image119  L13-
Cardiac	Sub-costal 4 Chamber view B-Mode with Advanced SRI and CTO CINE M5Sc-D	10
Cardiac	Apical 2 Chamber view B-Mode with Advanced SRI and CTO CINE M5Sc-D	Image128  10. M offic read 3 Goods 5: 0332 Massers 01: \$2 28 0 (Rus score) 00
Cardiac	Apical 3 Chamber view B-Mode with Advanced SRI and CTO CINE M5Sc-D	Image115  Image115  In Plant To Front 3 Greek Sci (A.3/2 Manu/3 D.1.79 z/ko (Stess Activis))

Cardiac	Apical 3 Chamber view Color Flow CINE M5Sc-D	Image 121
Cardiac	Sub-costal 4 Chamber view Color Flow and CW Doppler in Tricuspid Valve M5Sc-D	## 100 To 13 Property of the second s
Cardiac	Apical 4 Chamber view Color Flow CINE in Mitral Valve M5Sc-D	Image 123  Image 123  OR ST OFFI From 3 Green Date of Accessing of the ST ST MARKET PRESS TOWNS SHEET ST WE SHEET
Cardiac	Sub-costal 4 Chamber view with Color Flow CINE in Tricuspid Valve M5Sc-D	Image 125  Image 125  In M. C. Finata Grist Disco Armston on Plant of Regulations are not were the Mark of Pro-
Cardiac	Parasternal Long Axis view Color Flow CINE M5Sc-D	FIG. Fra.S.3 Gr/S3 D16Q AO%100 CF ( Paz 2 G/R Q0 L/Az/3 PRF3.7 WF6SB #n #12-fo Time

Cardiac	Right Ventricular Inflow View B-Mode with Advanced SRI and CTO CINE M5Sc-D	Image 33  Image 33  Image 33  Image 33  Image 34  Image 34  Image 35  Image 35  Image 36  Image 36  Image 36  Image 37  Image
Cardiac	Parasternal Long simultaneous Dual B- Mode and Color Flow CINE M5Sc-D	Image129 HISTO COLOR TO A CONTROL OF THE WAY A FIRST A LINE OF THE WAY A SERVED A CONTROL OF THE
Cardiac	Parasternal Long Axis B-Mode with Advanced SRI and CTO displaying ECG and Respirometer M5Sc-D	Image131  Image131  Image131  Image131
Cardiac	Parasternal Short Axis simultaneous Dual B- Mode and Color Flow CINE M5Sc-D	Image 130  Set 1 of the last final to a street on the final to fine final to final to the last of the
Cardiac	Parasternal Long Axis B-Mode with Advanced SRI and CTO displaying ECG and Respirometer M5Sc-D	Image131  100  100  100  100  100  100  100

Cardiac	Apical 5 Chamber view Color Flow in Aortic Valve CINE M5Sc-D	10- 10- 10- 10- 10- 10- 10- 10- 10- 10-
Cardiac	Apical 5 Chamber view Color Flow in Aortic Valve CINE M5Sc-D	Image 132  Image 132  Image 132